



โรงพยาบาลสุราษฎร์ธานี

168 ม.3 ต.ด่านซ้าย อ.ด่านซ้าย จ.เลย  
42120

HN : 00100159

Name : นางมานิตย์ บุญธรรม  
Age : 01-01-1971 ( 54 ปี )  
Operation Date : 13-01-2568  
Treatment Coverage :

AN :

Gender: Female  
Location :

โครงการคัดกรองมะเร็งลำไส้  
(Colonoscopy Screening)

Screening Report (Colonoscopy)

## ENDOSCOPIST

พญ.ภาณิญา เพิ่มพิพัฒน์

## ASSISTANTS

N/A

## ATTENDENT

PATIENT IN: -

OPERATION TIME : -

WITHDRAWAL TIME : -

INSERTION TIME : -

PLACE :

ENDOSCOPE USED : GIF-1100-OR01 SN 2201520  
[GIF-1100]

BRIEF HISTORY : FIT +ve 2568

INDICATION : Fit Positive

ANESTHESIA : IV sedation

MEDICATION : Fentanyl  
Propofol

PRE-DIAGNOSTIC :

BOWEL PREPARATION : Excellent

TECHNIQUE : Water Infusion

FINDINGS:

Anal canal:

Normal

Rectum:

Normal

Sigmoid Colon:

Normal

Descending Colon:

Normal

Splenic flexure:

Normal

Transverse Colon:

Normal

Hepatic flexure:

Normal

Ascending Colon:

Normal

Appendiceal Orifice:

Normal

Cecum:

Normal

Terminal ileum:

N/A

POST-DIAGNOSTIC

Normal Colonoscopy

PROCEDURE

4523 Colonoscopy

COMPLICATION : No Immediate Complication

ESTIMATED BLOOD LOSS : 0.2 ml.

BLOOD TRANSFUSION : 0 ml.

PLAN : N/A



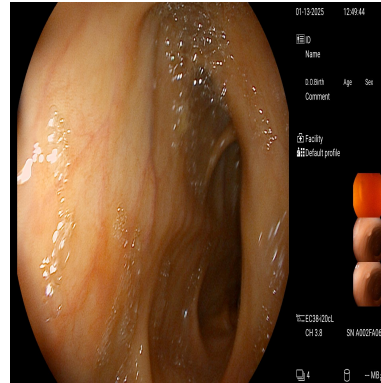

[1]



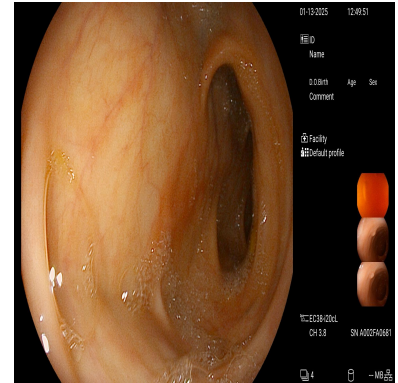

[2]



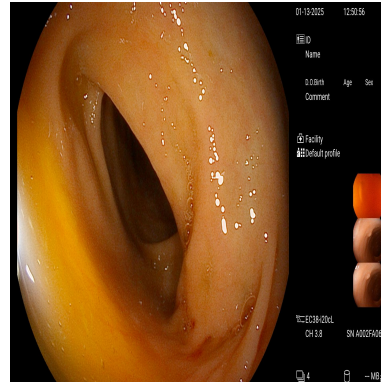

[3]



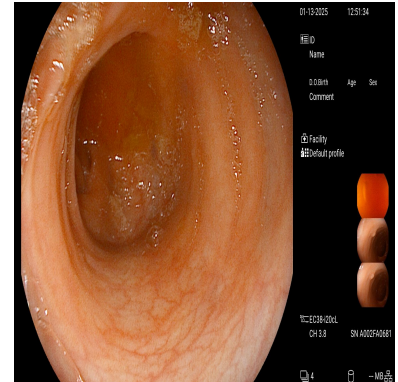

[4]



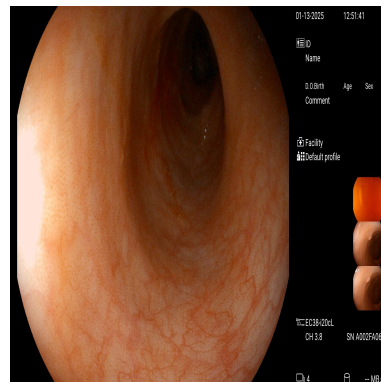

[5]



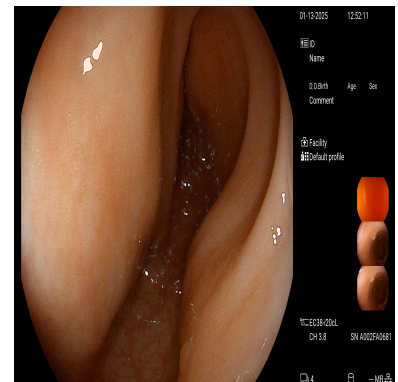

[6]



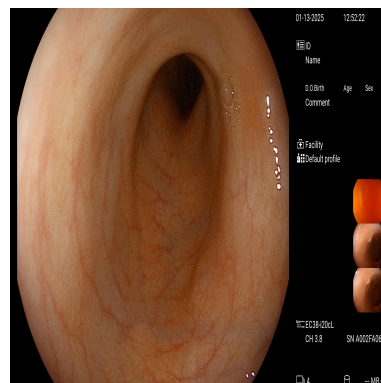

[7]



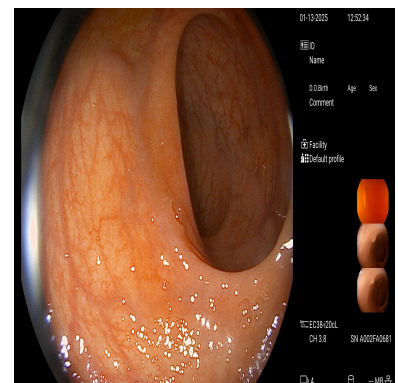

[8]

Signature \_\_\_\_\_ พญ.ภาณิญา เพิ่มพิพัฒน์

Reported by EndoINDEX