



โรงพยาบาลสุราษฎร์ธานี

168 ม.3 ต.ด่านซ้าย อ.ด่านซ้าย จ.เลย  
42120

โครงการคัดกรองมะเร็งลำไส้  
(Colonoscopy Screening)

Screening Report (Colonoscopy)

HN : 00101635

Name : นายจตุพงษ์ พรหมมาวัน  
Age : 01-01-1973 ( 52 ปี )

Operation Date : 13-01-2568

Treatment Coverage :

AN :

Gender: Male  
Location :

#### ENDOSCOPIST

แพทย์นัดหมาย -

#### ASSISTANTS

N/A

#### ATTENDENT

PATIENT IN: -

OPERATION TIME : -

WITHDRAWAL TIME : -

INSERTION TIME : -

PLACE :

ENDOSCOPE USED : GIF-1100-OR01 SN 2201520  
[GIF-1100]

BRIEF HISTORY : Screening colonoscopy

INDICATION : Fit Positive

ANESTHESIA : IV sedation

MEDICATION : N/A

PRE-DIAGNOSTIC : Occult GI hemorrhage

BOWEL PREPARATION : Excellent

TECHNIQUE : None

#### FINDINGS:

Anal canal:

Normal

Rectum:

Normal

Sigmoid Colon:

Normal

Descending Colon:

Normal

Splenic flexure:

Normal

Transverse Colon:

Sessile polyp

Hepatic flexure:

Normal

Ascending Colon:

Sessile polyp

Appendiceal Orifice:

Normal

Cecum:

Normal

Terminal ileum:

Normal

#### POST-DIAGNOSTIC

Colonic polyps

#### PROCEDURE

4542 Polypectomy

COMPLICATION : No Immediate Complication

ESTIMATED BLOOD LOSS : N/A

BLOOD TRANSFUSION : N/A

PLAN : N/A



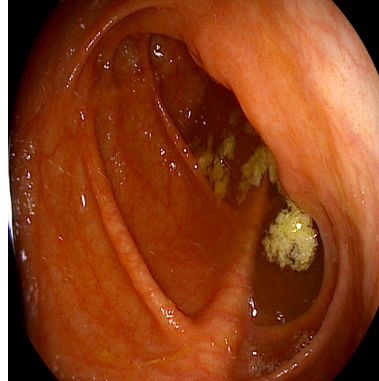

[1]



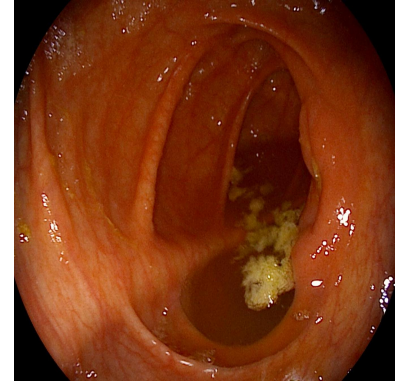

[2]



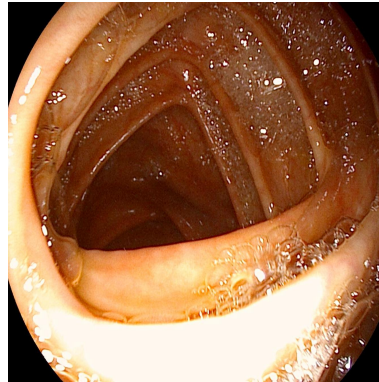

[3]



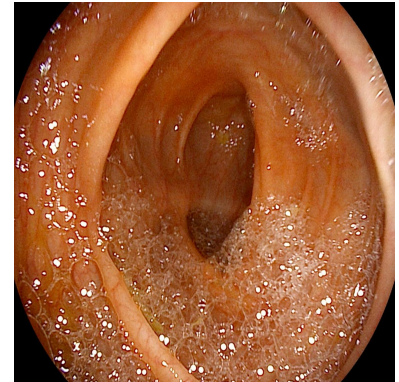

[4]



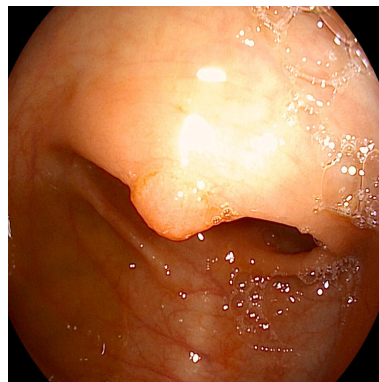

[5]



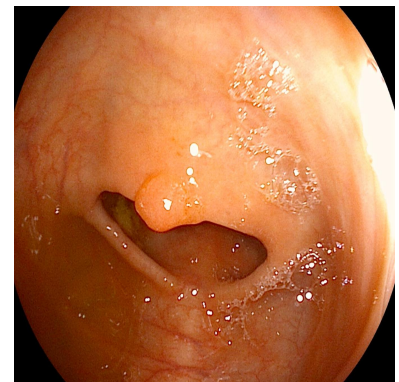

[6]



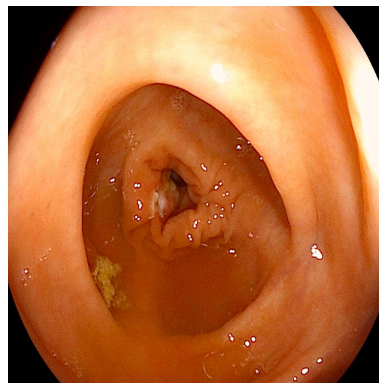

[7]



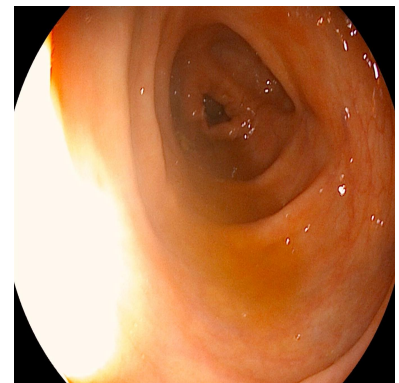

[8]

Signature \_\_\_\_\_ แพทย์นัดหมาย -

Reported by EndoINDEX