



โรงพยาบาลสุราษฎร์ธานี

168 ม.3 ต.ด่านซ้าย อ.ด่านซ้าย จ.เลย
42120

HN : 001127725

Name : นางเสงี่ยม จันทะศร
Age : 01-01-1955 (70 ปี)

AN :

Gender: Female
Location :

โครงการคัดกรองมะเร็งลำไส้

(Colonoscopy Screening)

Operation Date : 14-01-2568 09:56:54

Treatment Coverage :

Screening Report (Colonoscopy)

ENDOSCOPIST

นพ.วรสรรณชัย รอดชมภู

ASSISTANTS

N/A

ATTENDENT

PATIENT IN: 09:56:54

OPERATION TIME : 09:56:54 - 10:07:14 (10 Minutes)

WITHDRAWAL TIME : - 10:07:14 (607 Minutes)

INSERTION TIME : 09:56:54 - 00000000 (596 Minutes)

PLACE :

ENDOSCOPE USED : GIF-1100-OR01 SN 2201520 [GIF-1100]

BRIEF HISTORY : Fit test positive

INDICATION : CRC screening
Fit Positive

ANESTHESIA : IV sedation

MEDICATION : N/A

PRE-DIAGNOSTIC : LGIH

BOWEL PREPARATION : Good

TECHNIQUE : None

FINDINGS:

Anal canal:	Internal hemorrhoid gr 1
Rectum:	Normal
Sigmoid Colon:	Diverticulum
Descending Colon:	Diverticulum
Splenic flexure:	Diverticulum
Transverse Colon:	Normal
Hepatic flexure:	Normal
Ascending Colon:	Normal
Appendiceal Orifice:	Normal
Cecum:	Normal
Terminal ileum:	Normal

POST-DIAGNOSTIC PROCEDURE

4523 Colonoscopy

COMPLICATION : No Immediate Complication

ESTIMATED BLOOD LOSS : N/A

BLOOD TRANSFUSION : N/A

PLAN : N/A



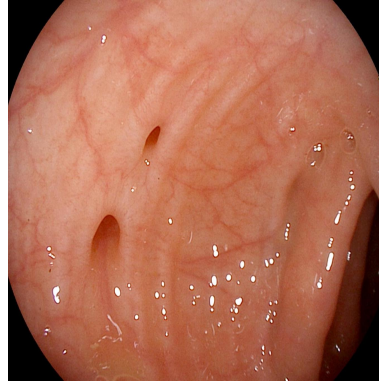

[1]



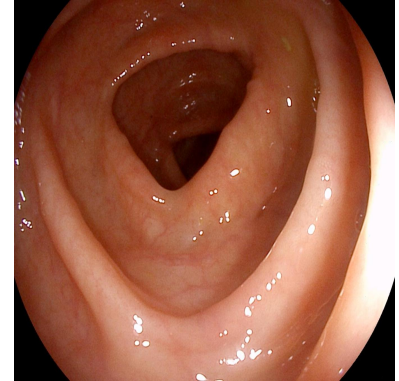

[2]



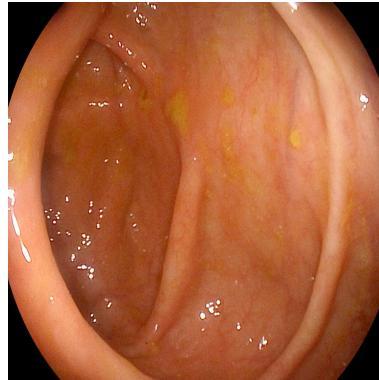

[3]



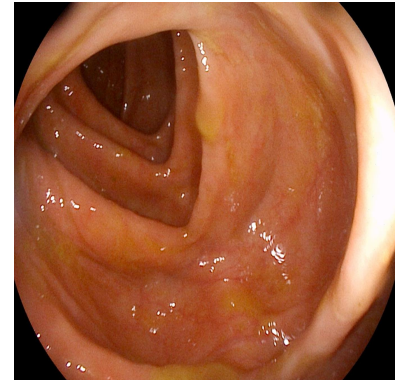

[4]



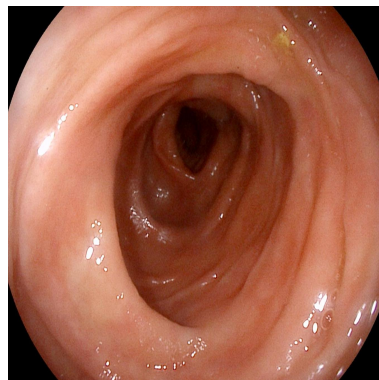

[5]



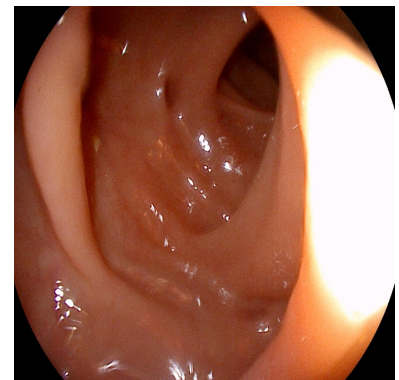

[6]



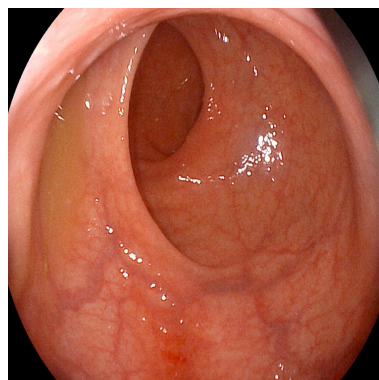

[7]



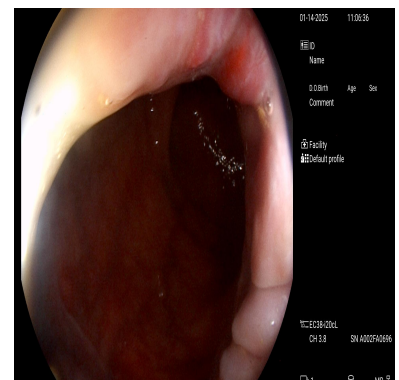

[8]

Signature _____ นพ.วรสรรณชัย รอดชมภู

Reported by EndoINDEX