



โรงพยาบาลด่านซ้าย

HN : 00131240

AN :

989/17 ถนนนวลจันทร์ แขวงนวลจันทร์
เขตบึงกุ่ม กทม. 10230

Name : นายสุเมธ เนตรแสงศรี
Age : 01-01-2025 (0 ปี)

Gender: Male

Location :

โครงการคัดกรองมะเร็งลำไส้
(Colonoscopy Screening)

Operation Date : 13-01-2568
Treatment Coverage :

Equipment : GIF-1100 GIF-XP180

Screening Report (Colonoscopy)

ENDOSCOPIST

พญ.กมลวรรณ เล็กสวัสดิ์

ASSISTANTS

N/A

ATTENDENT

PATIENT IN: -

OPERATION TIME : -

WITHDRAWAL TIME : -

INSERTION TIME : -

Boston Bowel Prep Score : -

PLACE :

ENDOSCOPE USED : GIF-1100-OR01 SN 2201520
[GIF-1100]

BRIEF HISTORY :

INDICATION : CRC screening

ANESTHESIA : IV sedation

MEDICATION : N/A

PRE-DIAGNOSTIC : positive stool FIT

BOWEL PREPARATION : Excellent

TECHNIQUE : None

FINDINGS:

Anal canal:

Normal

Rectum:

Normal

Sigmoid Colon:

Normal

Descending Colon:

Normal

Splenic flexure:

Normal

Transverse Colon:

Normal

Hepatic flexure:

Normal

Ascending Colon:

Few diverticula

Appendiceal Orifice:

Normal

Cecum:

A 7-mm SSL lesion

Terminal ileum:

Normal

POST-DIAGNOSTIC

K635 Colonic polyp

K573 Diverticulitis/Diverticulosis/Diverticulum

PROCEDURE

4542 Polypectomy

4523 Colonoscopy

COMPLICATION : None Complication

ESTIMATED BLOOD LOSS : N/A

BLOOD TRANSFUSION : N/A

PLAN : N/A



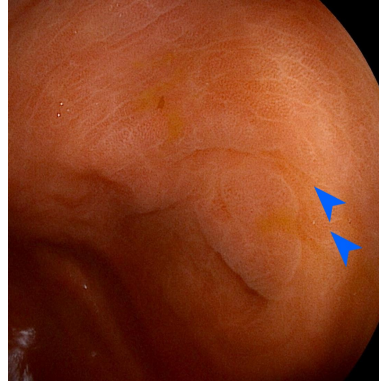

[1]Cecum polyp



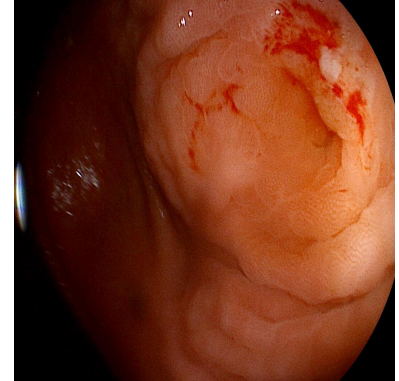

[2]Cecum post cold snare



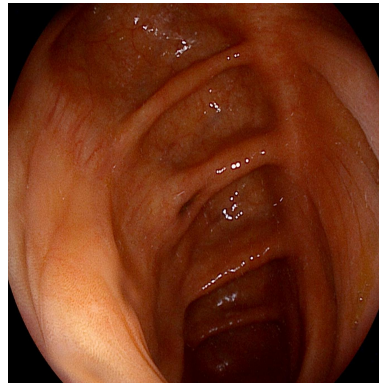

[3]Ascending Colon



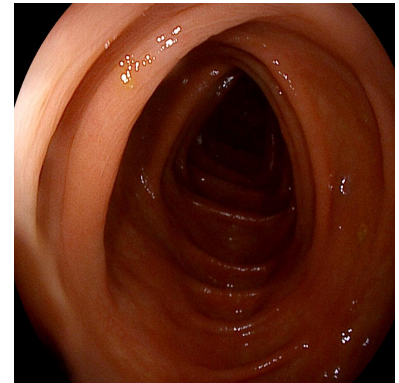

[4]Transverse Colon



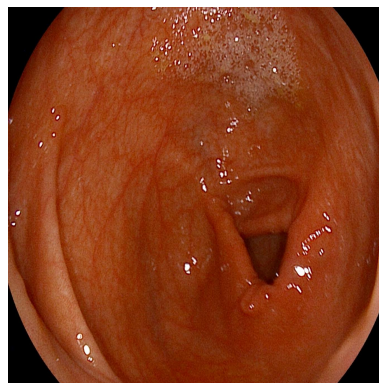

[5]Descending Colon



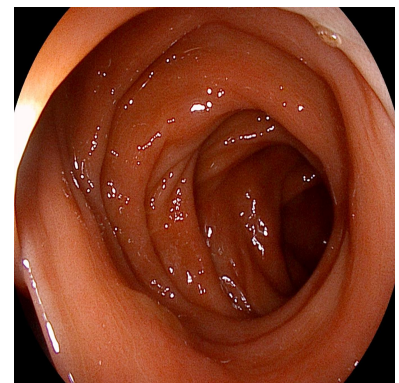

[6]Sigmoid Colon



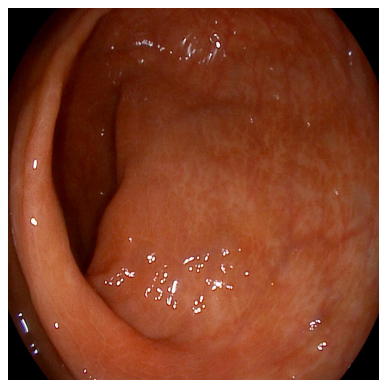

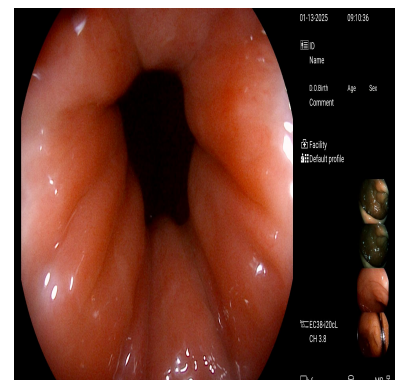

Signature _____ พญ.กมลวรรณ เล็กสวัสดิ์

I canal
Reported by EndoINDEX