



โรงพยาบาลสุราษฎร์ธานี

168 ม.3 ต.ด่านซ้าย อ.ด่านซ้าย จ.เลย
42120

HN : 0015323

Name : น.ส.สินีนาก เตชะสุริโย
Age : 01-01-1959 (66 ปี)

AN :

Gender: Female
Location :

โครงการคัดกรองมะเร็งลำไส้
(Colonoscopy Screening)

Operation Date : 14-01-2568 12:20:27
Treatment Coverage : ผู้ป่วยทั่วไป

Screening Report (Colonoscopy)

ENDOSCOPIST

นพ.อภัยนุช นันทา

ASSISTANTS

N/A

ATTENDENT

นพ.อภัยนุช นันทา

PATIENT IN: 12:20:27

OPERATION TIME : 12:20:27 - 12:34:01 (13
Minutes)

WITHDRAWAL TIME : - 12:34:01 (754 Minutes)

INSERTION TIME : 12:20:27 - 00000000 (740
Minutes)

PLACE : Scope 1

ENDOSCOPE USED : GIF-1100-OR01 SN 2201520
[GIF-1100]

BRIEF HISTORY :

INDICATION : CRC screening
Fit Positive

ANESTHESIA : N/A

MEDICATION : N/A

BOWEL PREPARATION : None

TECHNIQUE : None

FINDINGS:

Anal canal:

Normal

Rectum:

Normal sessile polyp 2 mm

Sigmoid Colon:

Normal

Descending Colon:

Normal

Splenic flexure:

Normal

Transverse Colon:

Normal

Hepatic flexure:

Normal

Ascending Colon:

Normal

Appendiceal Orifice:

Normal

Cecum:

Normal

Terminal ileum:

Normal

POST-DIAGNOSTIC

K621 Rectal polyp

PROCEDURE

4523 Colonoscopy

4542 Polypectomy

COMPLICATION : None Complication

ESTIMATED BLOOD LOSS : N/A

BLOOD TRANSFUSION : N/A

PLAN : N/A



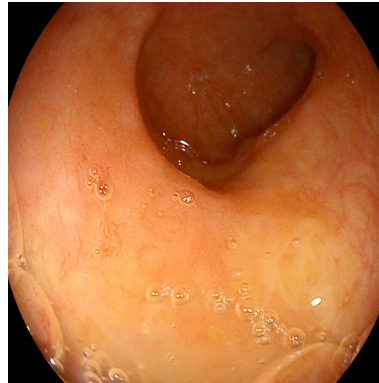

[1]



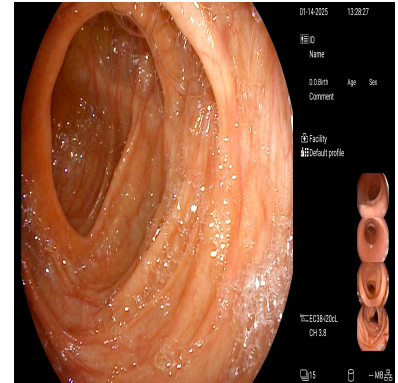

[2]



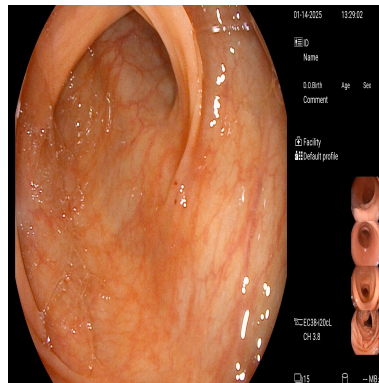

[3]



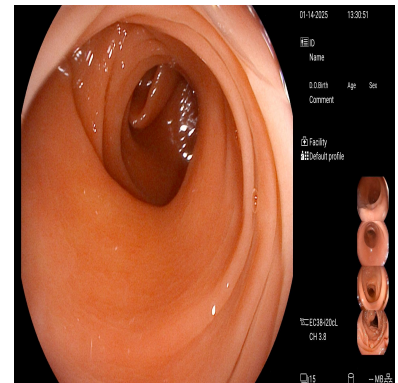

[4]



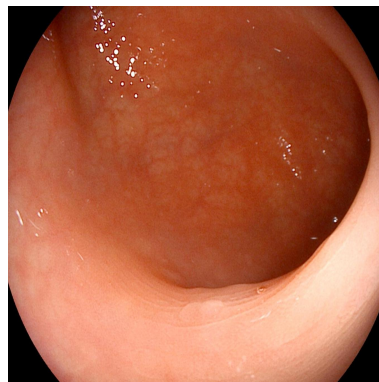

[5]



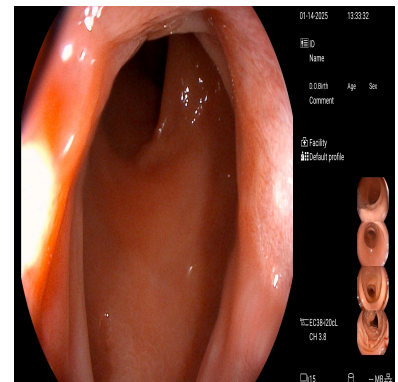

[6]

Signature _____ นพ.อภัยนุช นันทา

Reported by EndoINDEX