



โรงพยาบาลสุราษฎร์ธานี

168 ม.3 ต.ด่านซ้าย อ.ด่านซ้าย จ.เลย
42120

HN : 00153943

Name : นางเรไร วิจิตรปัญญา
Age : 01-01-1975 (50 ปี)

AN :

Gender: Female
Location :

โครงการคัดกรองมะเร็งลำไส้
(Colonoscopy Screening)

Operation Date : 14-01-2568 09:43:08
Treatment Coverage :

Screening Report (Colonoscopy)

ENDOSCOPIST

นพ.วรสรรณชัย รอดชมภู

ASSISTANTS

N/A

ATTENDENT

PATIENT IN: 09:43:08

OPERATION TIME : 09:43:08 - 09:53:02 (9 Minutes)

WITHDRAWAL TIME : - 09:53:02 (593 Minutes)

INSERTION TIME : 09:43:08 - 00000000 (583 Minutes)

PLACE : Scope 1

ENDOSCOPE USED : GIF-1100-OR01 SN 2201520
[GIF-1100]

BRIEF HISTORY : Fit test positive

INDICATION : CRC screening
Fit Positive

ANESTHESIA : IV sedation

MEDICATION : N/A

PRE-DIAGNOSTIC : LGIH

BOWEL PREPARATION : None

TECHNIQUE : None

FINDINGS:

Anal canal:	Normal
Rectum:	Normal
Sigmoid Colon:	Normal
Descending Colon:	Normal
Splenic flexure:	Normal
Transverse Colon:	Normal
Hepatic flexure:	Normal
Ascending Colon:	Normal
Appendiceal Orifice:	Normal
Cecum:	Normal
Terminal ileum:	Normal

POST-DIAGNOSTIC PROCEDURE

4523 Colonoscopy

COMPLICATION : No Immediate Complication

ESTIMATED BLOOD LOSS : N/A

BLOOD TRANSFUSION : N/A

PLAN : N/A



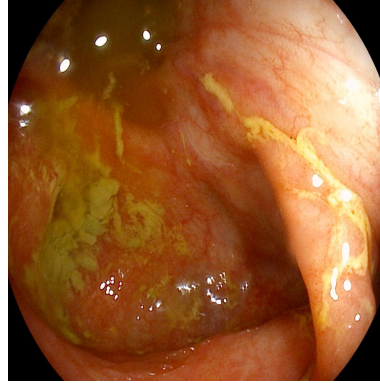

[1]



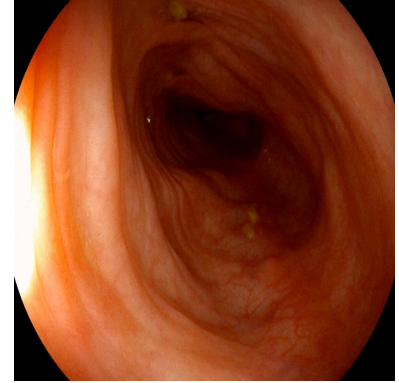

[2]



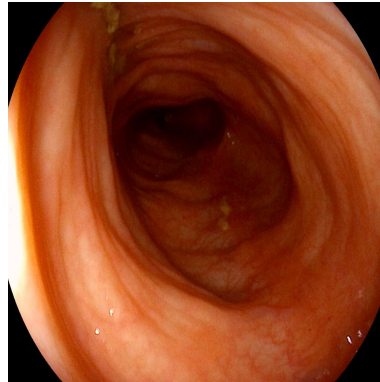

[3]



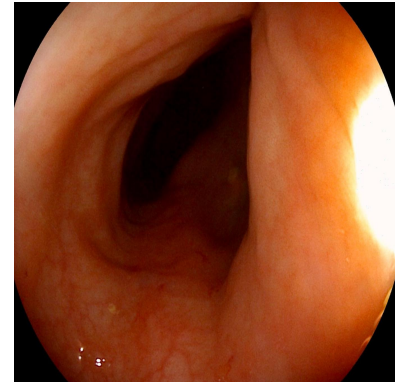

[4]



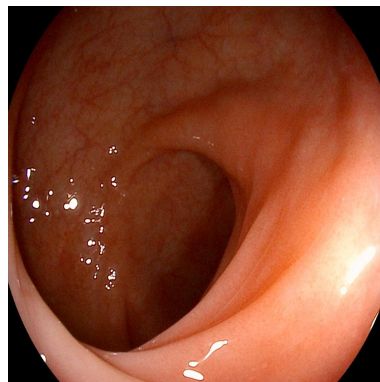

[5]

Signature _____ นพ.วรสรรณชัย รอดชมภู

Reported by EndoINDEX