



โรงพยาบาลด่านซ้าย

168 155 ตำบล ด่านซ้าย Dan Sai, Dan Sai District, Loei 42120

HN : 00153944

Name : นายศรัณย์ นาราศรี

Gender : ชาย

Age : 51 ปี

Operation Date : 14-01-2568 (11:51:40)

โครงการคัดกรองมะเร็งลำไส้ (Colonoscopy Screening)

Screening Report (Colonoscopy)

ENDOSCOPIST

ASSISTANTS

ATTENDENT

นพ.ประวิทย์ พัฒนสุกาญจน์กุล N/A

PATIENT IN: 11:51:40

OPERATION TIME : 11:51:40 - 11:56:32 (4 Minutes)

WITHDRAWAL TIME :

INSERTION TIME :

PLACE : Scope 1

ENDOSCOPE USED : medica SN 00000 [medica]

BRIEF HISTORY : Screening colonoscopy

INDICATION : Fit Positive

ANESTHESIA : IV sedation

MEDICATION : N/A

PRE-DIAGNOSTIC : Occult GI hemorrhage

BOWEL PREPARATION : Good

TECHNIQUE : None

FINDINGS:

Anal canal:	Normal
Rectum:	Normal
Sigmoid Colon:	Normal
Descending Colon:	Normal
Splenic flexure:	Normal
Transverse Colon:	Normal
Hepatic flexure:	Normal
Ascending Colon:	Normal
Appendiceal Orifice:	Normal
Cecum:	Normal
Terminal ileum:	N/A

POST-DIAGNOSTIC

Normal Colonoscopy

PROCEDURE

None Other Procedure

COMPLICATION : No Immediate Complication

ESTIMATED BLOOD LOSS : N/A

BLOOD TRANSFUSION : N/A

PLAN : N/A



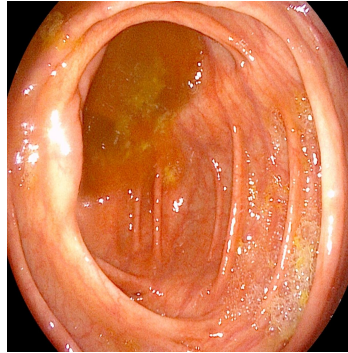

[1]Cecum



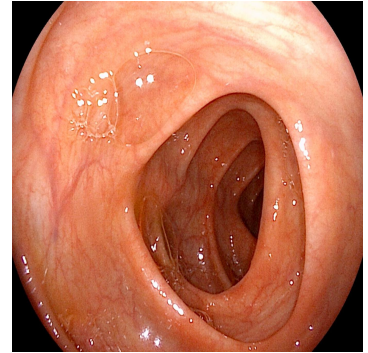

[2]Ascending Colon



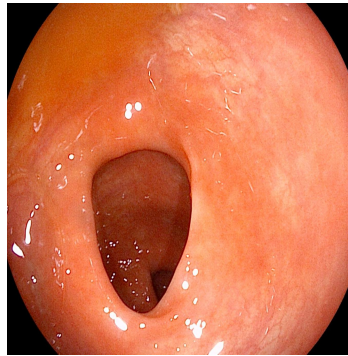

[3]Transverse Colon



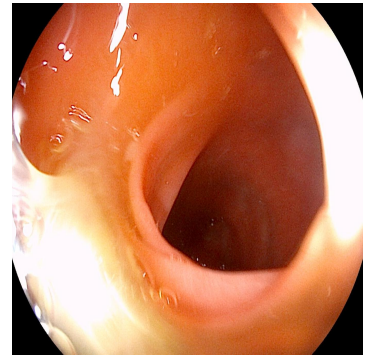

[4]Descending Colon



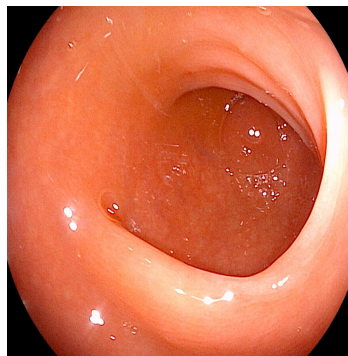

[5]Descending Colon



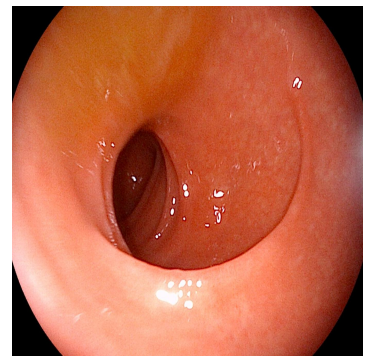

[6]Sigmoid Colon



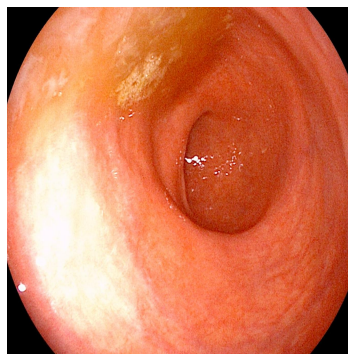

[7]Rectum



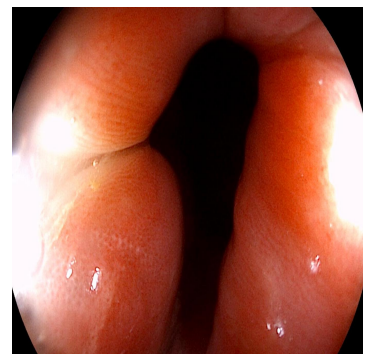

[8]Anal canal

Signature _____ นพ.ประวิทย์ พัฒนสุกาญจน์กุล

Reported by EndoCAPTURE