



โรงพยาบาลสุราษฎร์ธานี

168 ม.3 ต.ด่านซ้าย อ.ด่านซ้าย จ.เลย
42120

HN : 00153948

Name : นายสังเวียน สุรชษา
Age : 01-01-1961 (64 ปี)

AN :

Gender: Male
Location :

โครงการคัดกรองมะเร็งลำไส้

(Colonoscopy Screening)

Operation Date : 13-01-2568 11:37:18

Treatment Coverage :

Screening Report (Colonoscopy)

ENDOSCOPIST

นพ.สามารถ ภูพรศิริศา

ASSISTANTS

N/A

ATTENDENT

PATIENT IN: 11:37:18

OPERATION TIME : 11:37:18 - 12:06:55 (29 Minutes)

WITHDRAWAL TIME : - 12:06:55 (726 Minutes)

INSERTION TIME : 11:37:18 - 00000000 (697 Minutes)

PLACE : Station02

ENDOSCOPE USED : GIF-1100-OR01 SN 2201520 [GIF-1100]

BRIEF HISTORY : CRC screening FPBT +

INDICATION : CRC screening
Fit Positive

ANESTHESIA : IV sedation

MEDICATION : Fentanyl
Propofol

PRE-DIAGNOSTIC : CRC screening FPBT +

BOWEL PREPARATION : Excellent

TECHNIQUE : None

FINDINGS:

Anal canal: Normal

Rectum: Normal

Sigmoid Colon: Sessile polyp NICE II 0.5
am at 40 cm from AV -->
CSP with clip x2

Descending Colon: Sessile polyp NICE II 0.5
am at 50 cm from AV -->
CSP with clip x1

Splenic flexure: Normal

Transverse Colon: Sessile polyp NICE II 0.5
am at 60 cm from AV -->
HSP with clip x1, few
diverticula

Hepatic flexure: Normal

Ascending Colon: Sessile polyp NICE II 0.3
am at 70 cm from AV -->
CSP, few diverticula

Appendiceal Orifice: Normal

Cecum: Normal

Terminal ileum: Normal

POST-DIAGNOSTIC

K635 Colonic polyp

K573 Diverticulitis/Diverticulosis/Diverticulum
PROCEDURE

4542 Polypectomy

SPECIMEN : polyp at 40, 50, 60, 70cm 4 Bottle

COMPLICATION : None Complication

ESTIMATED BLOOD LOSS : N/A

BLOOD TRANSFUSION : N/A

PLAN : N/A



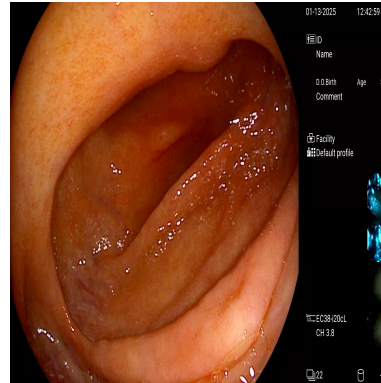

[1]



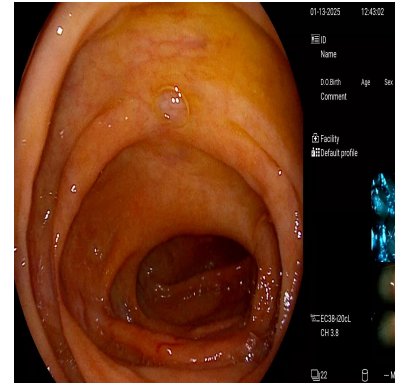

[2]



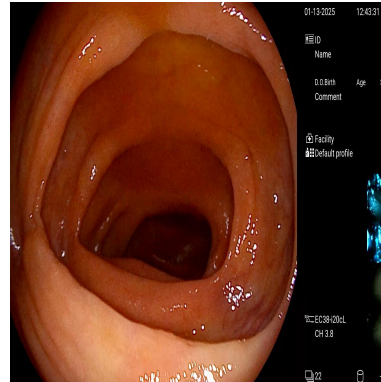

[3]



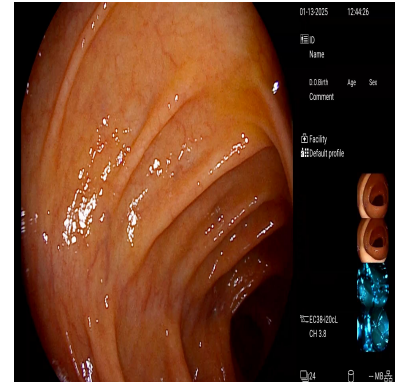

[4]



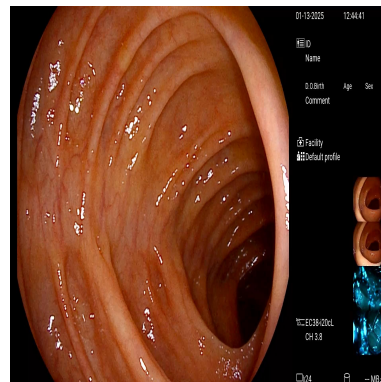

[5]



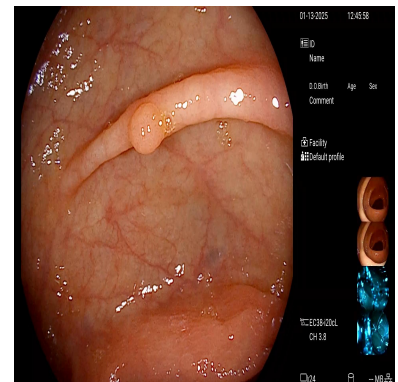

[6]



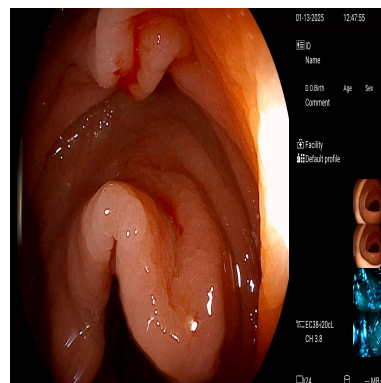

[7]



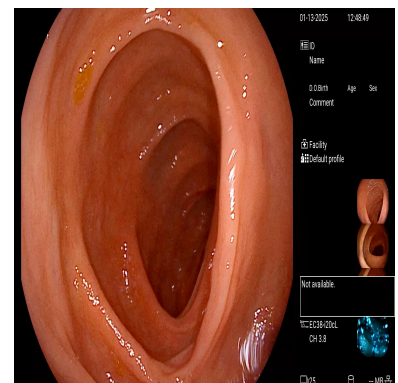

[8]

Signature _____ นพ.สามารถ ภูพรศิริศา

Reported by EndoINDEX



โรงพยาบาลสุราษฎร์ธานี

168 ม.3 ต.ด่านซ้าย อ.ด่านซ้าย จ.เลย
42120

HN : 00153948

Name : นายสังเวียน สุรชษา
Age : 01-01-1961 (64 ปี)

Operation Date : 13-01-2568 11:37:18

Treatment Coverage :

AN :

Gender: Male
Location :

โครงการคัดกรองมะเร็งลำไส้

(Colonoscopy Screening)

Screening Report (Colonoscopy)



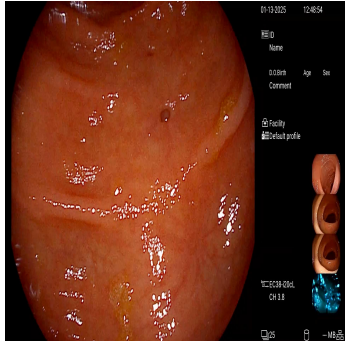

[9]



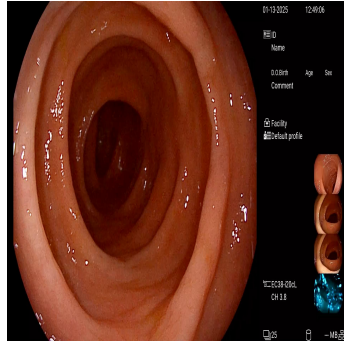

[10]



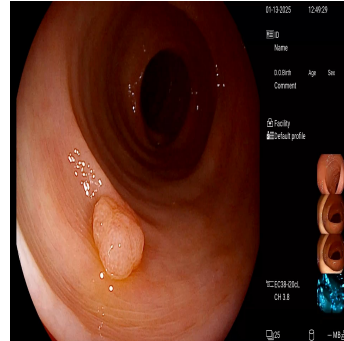

[11]



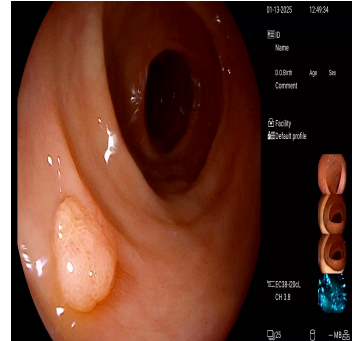

[12]



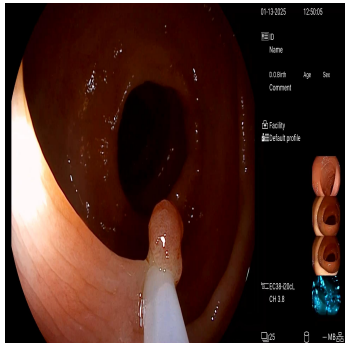

[13]



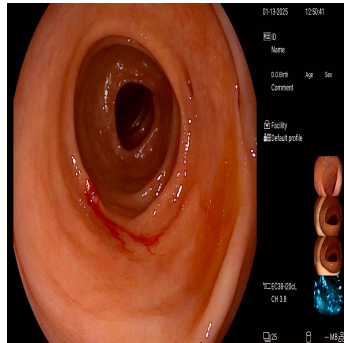

[14]



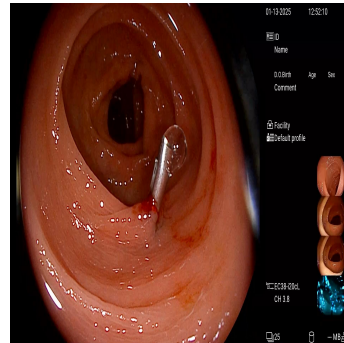

[15]



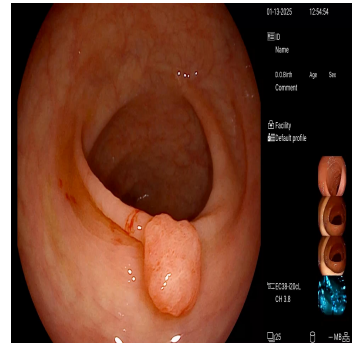

[16]



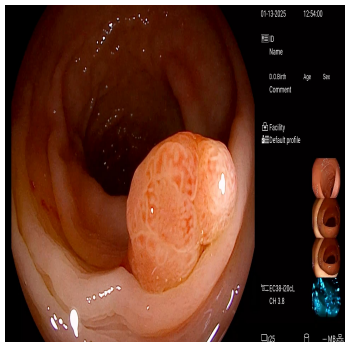

[17]



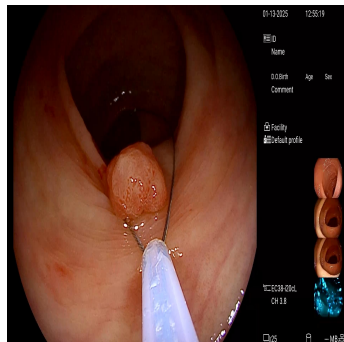

[18]



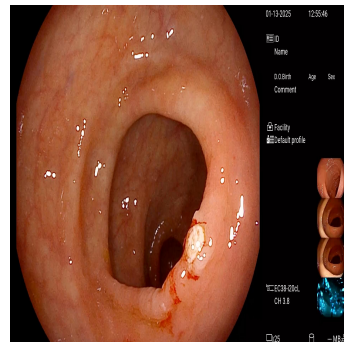

[19]



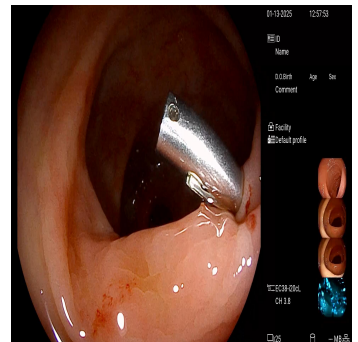

[20]



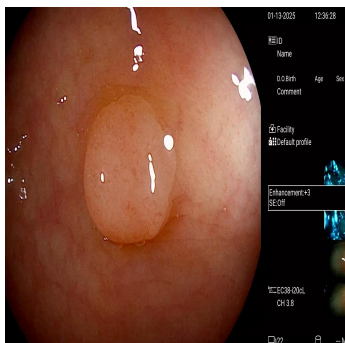

[21]



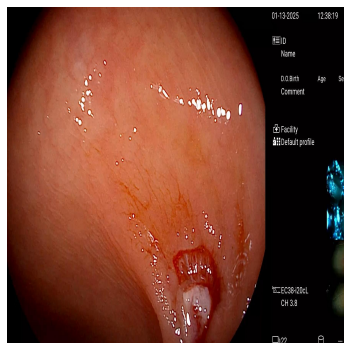

[22]



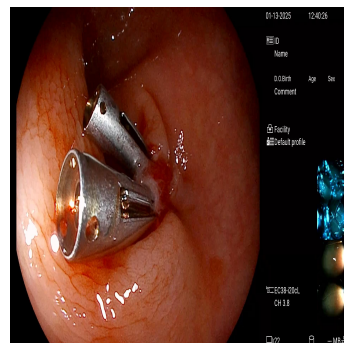

[23]



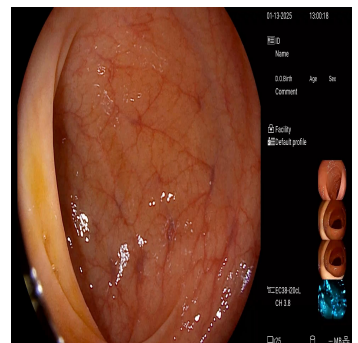

[24]

Signature _____ นว.สามารถ ภูวไพริศรา

Reported by EndoINDEX



โรงพยาบาลอุบลราชธานี

168 ม.3 ต.ด่านซ้าย อ.ด่านซ้าย จ.เลย
42120

HN : 00153948

Name : นายสังเวียน สุรงษา

Age : 01-01-1961 (64 ปี)

Operation Date : 13-01-2568 11:37:18

Treatment Coverage :

AN :

Gender: Male

Location :

โครงการคัดกรองมะเร็งลำไส้

(Colonoscopy Screening)

Screening Report (Colonoscopy)



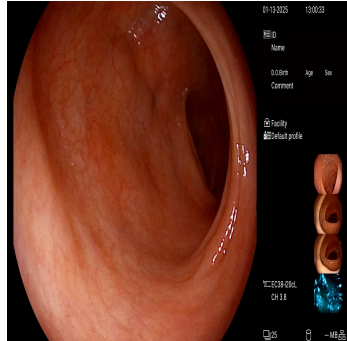

[25]



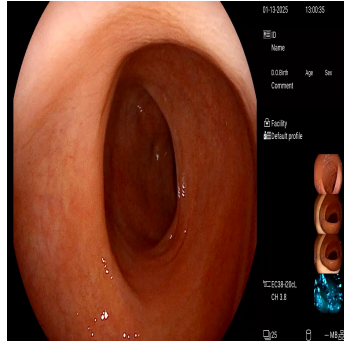

[26]

Signature _____ นว.สามารถ ภูวไพริศา

Reported by EndoINDEX