



โรงพยาบาลสุพรรณจักษ์

168 ม.3 ต.ด่านซ้าย อ.ด่านซ้าย จ.เลย
42120

โครงการคัดกรองมะเร็งลำไส้
(Colonoscopy Screening)

Screening Report (Colonoscopy)

HN : 00153955

Name : นายเสมีน วงศ์ศิริ
Age : 01-01-1967 (58 ปี)

Operation Date : 13-01-2568

Treatment Coverage :

AN :

Gender: Male

Location :

ENDOSCOPIST

พญ.ภาณิญา เพิ่มพิพัฒน์

ASSISTANTS

N/A

ATTENDENT

พญ.ภาณิญา เพิ่มพิพัฒน์

PATIENT IN: -

OPERATION TIME : -

WITHDRAWAL TIME : -

INSERTION TIME : -

PLACE :

ENDOSCOPE USED : GIF-1100-OR01 SN 2201520
[GIF-1100]

BRIEF HISTORY : FIT+ve 2568

INDICATION : Fit Positive

ANESTHESIA : IV sedation

MEDICATION : Fentanyl 50 mcg.

PRE-DIAGNOSTIC : FIT+ve 2568

BOWEL PREPARATION : None

TECHNIQUE : Water Infusion

FINDINGS:

Anal canal:

Normal

Rectum:

one sessile polyp size 5
mm , NICE 2 S/P HSP

Sigmoid Colon:

Normal

Descending Colon:

Normal

Splenic flexure:

Normal

Transverse Colon:

Normal

Hepatic flexure:

Normal

Ascending Colon:

Normal

Appendiceal Orifice:

Normal

Cecum:

Normal

Terminal ileum:

N/A

POST-DIAGNOSTIC

K621 Rectal polyp

PROCEDURE

4542 Polypectomy

SPECIMEN : rectum polyp 1 Bottle

COMPLICATION : No Immediate Complication

ESTIMATED BLOOD LOSS : 0.1 ml.

BLOOD TRANSFUSION : 0 ml.

PLAN : N/A



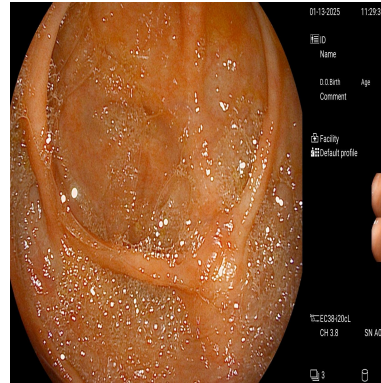

[1]



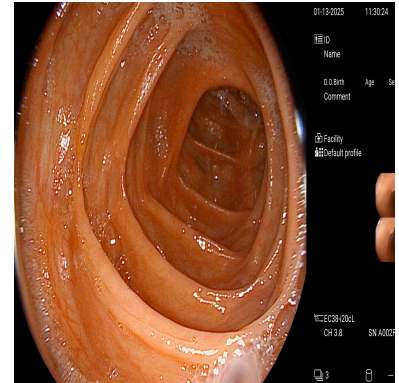

[2]



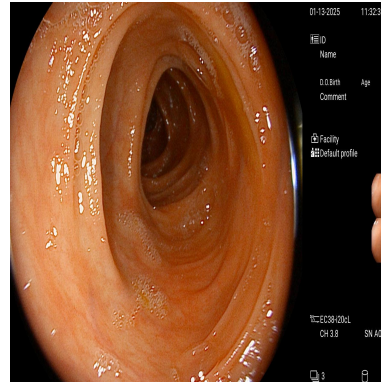

[3]



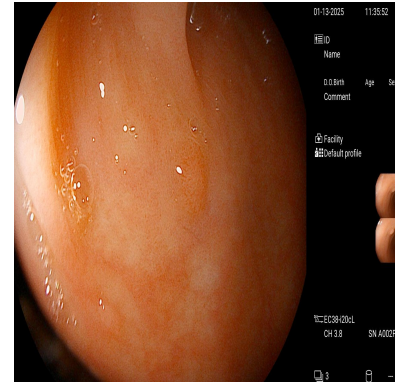

[4]Rectum



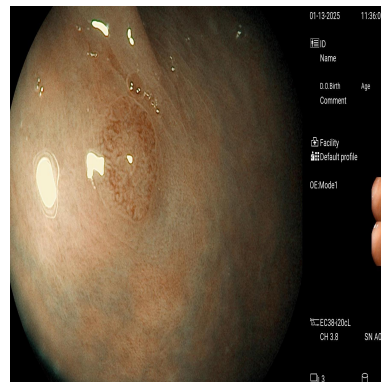

[5]Sigmoid Colon



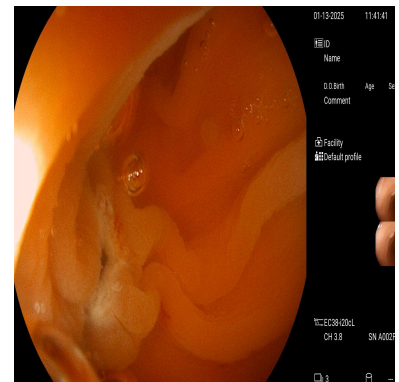

[6]Rectum



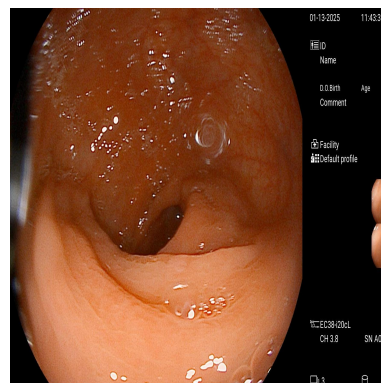

[7]



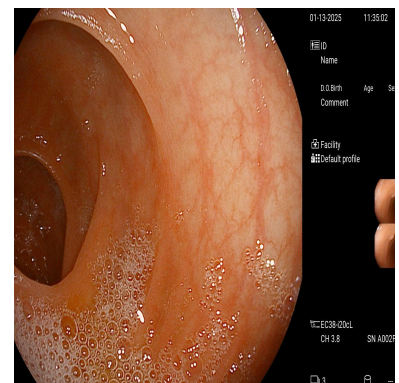

[8]

Signature _____ พญ.ภาณิญา เพิ่มพิพัฒน์

Reported by EndoINDEX