



โรงพยาบาลสุราษฎร์ธานี

168 ม.3 ต.ด่านซ้าย อ.ด่านซ้าย จ.เลย
42120

HN : 00153964

Name : นางคำน้อย ศรีบุรินทร์
Age : 01-01-1965 (60 ปี)

AN :

Gender: Female
Location :

โครงการคัดกรองมะเร็งลำไส้

(Colonoscopy Screening)

Operation Date : 13-01-2568 09:56:37

Treatment Coverage :

Screening Report (Colonoscopy)

ENDOSCOPIST

นพ.สามารถ ภูวไพริศรา

ASSISTANTS

N/A

ATTENDENT

PATIENT IN: 09:56:37

OPERATION TIME : 09:56:37 - 10:13:32 (16 Minutes)

WITHDRAWAL TIME : - 10:13:32 (613 Minutes)

INSERTION TIME : 09:56:37 - 00000000 (596 Minutes)

PLACE : Station02

ENDOSCOPE USED : GIF-1100-OR01 SN 2201520 [GIF-1100]

BRIEF HISTORY : CRC screening FOBT +

INDICATION : CRC screening
Fit Positive

ANESTHESIA : IV sedation

MEDICATION : Fentanyl
Propofol

PRE-DIAGNOSTIC : CRC screening FOBT +

BOWEL PREPARATION : Good

TECHNIQUE : None

FINDINGS:

Anal canal: Normal

Rectum: Normal

Sigmoid Colon: sessile polyp 0.3 cm NICE II at 40 cm from AV--> CSP with clip x1

Descending Colon: Normal

Splenic flexure: Normal

Transverse Colon: chronic small ulcer 0.5 cm (not Bx) at 60 cm from AV, sessile polyp 0.3 cm --> CSP

Hepatic flexure: Normal

Ascending Colon: Normal

Appendiceal Orifice: Normal

Cecum: Normal

Terminal ileum: Normal

POST-DIAGNOSTIC

K635 Colonic polyp

PROCEDURE

4542 Polypectomy

45432 Hemoclip

SPECIMEN : polyp at 60 cm, polyp at 40 cm 2 Bottle

COMPLICATION : No Immediate Complication

ESTIMATED BLOOD LOSS : N/A

BLOOD TRANSFUSION : N/A

PLAN : N/A



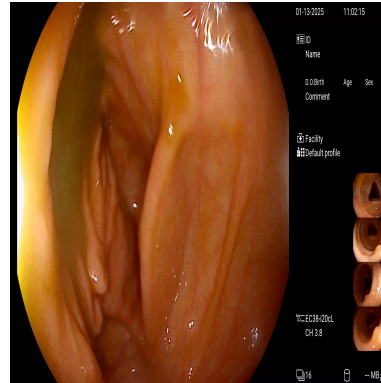

[1]



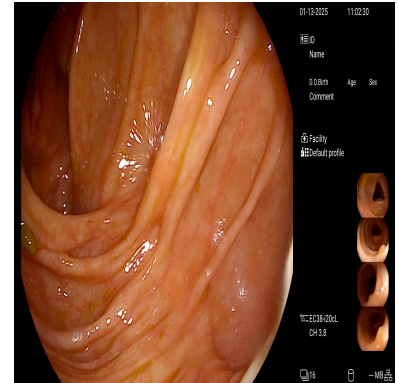

[2]



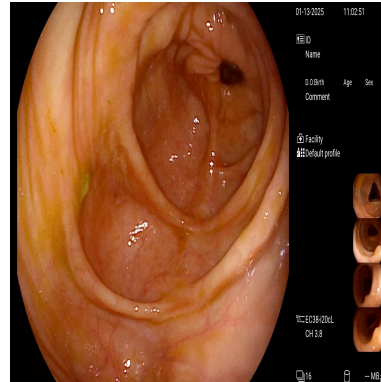

[3]



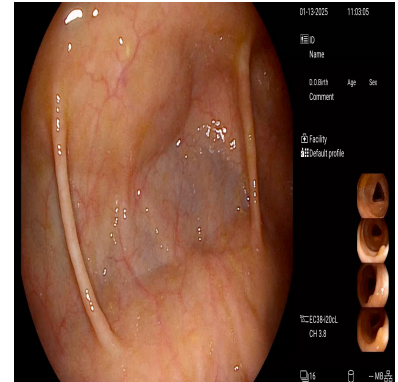

[4]



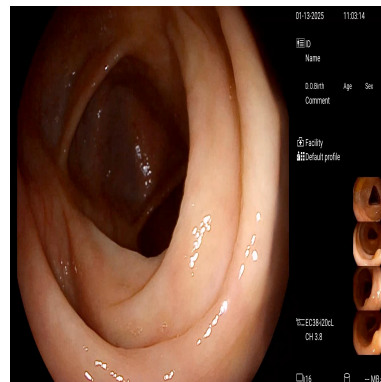

[5]



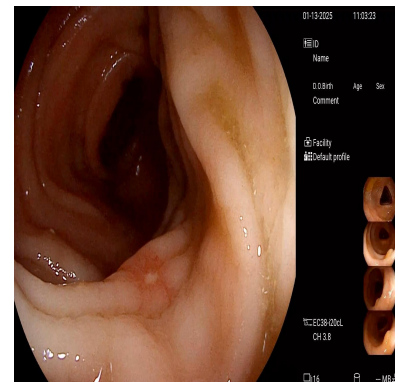

[6]



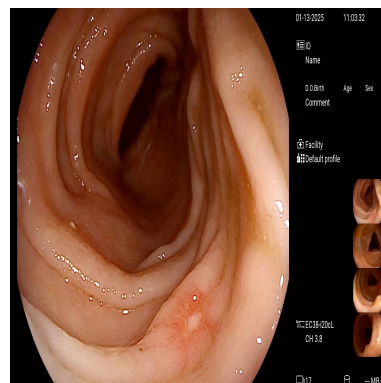

[7]



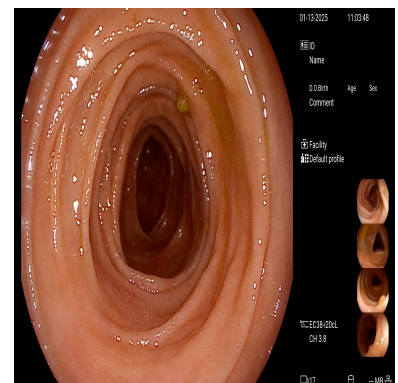

[8]

Signature _____ นพ.สามารถ ภูวไพริศรา

Reported by EndoINDEX



โรงพยาบาลสุราษฎร์ธานี

168 ม.3 ต.ด่านซ้าย อ.ด่านซ้าย จ.เลย
42120

HN : 00153964

Name : นางคำน้อย ศรีบุรินทร์
Age : 01-01-1965 (60 ปี)

Operation Date : 13-01-2568 09:56:37

Treatment Coverage :

AN :

Gender: Female
Location :

โครงการคัดกรองมะเร็งลำไส้

(Colonoscopy Screening)

Screening Report (Colonoscopy)



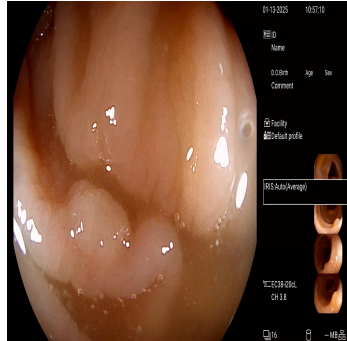

[9]



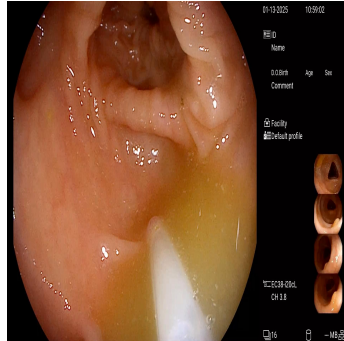

[10]



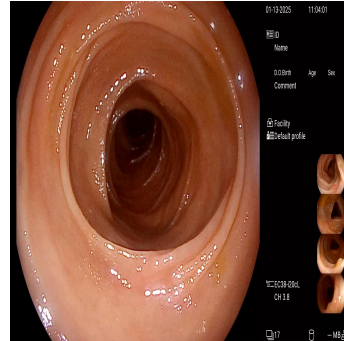

[11]



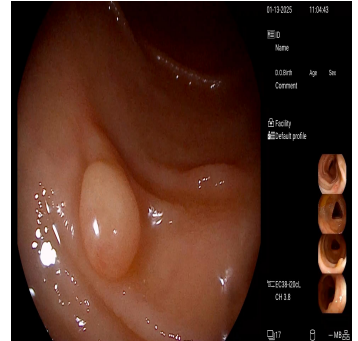

[12]



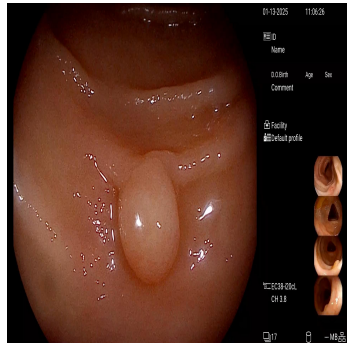

[13]



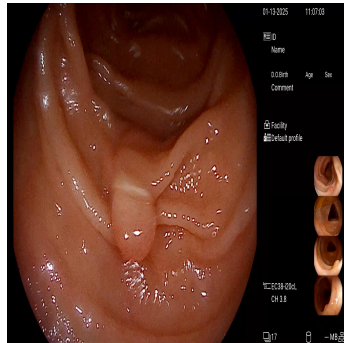

[14]



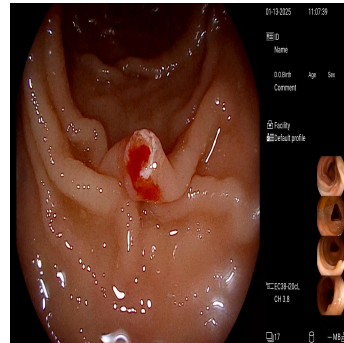

[15]



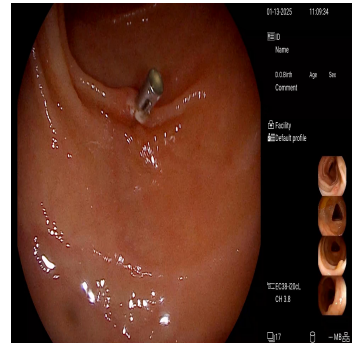

[16]



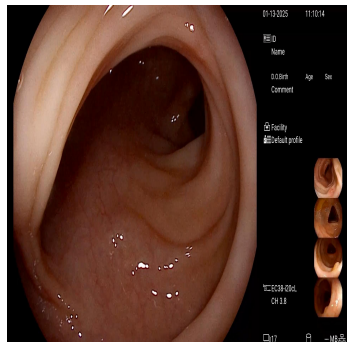

[17]



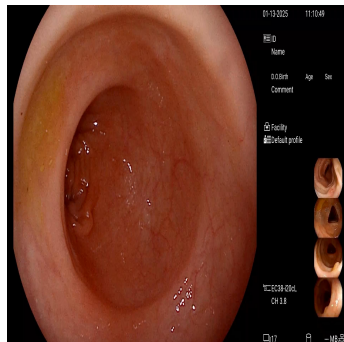

[18]



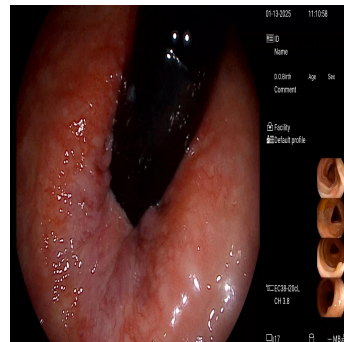

[19]



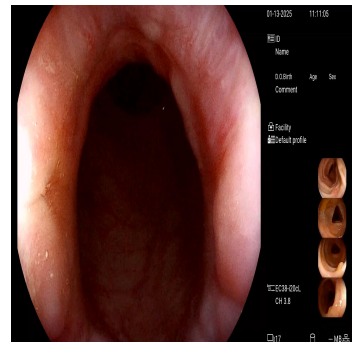

[20]

Signature _____ นว.สามารถ ภูวไพริศิตา

Reported by EndoINDEX