



โรงพยาบาลสุราษฎร์ธานี

168 ม.3 ต.ด่านซ้าย อ.ด่านซ้าย จ.เลย
42120

HN : 00153966

Name : นางหนูเล็ก ทิพย์รักษ์
Age : 01-01-1959 (66 ปี)
Operation Date : 13-01-2568
Treatment Coverage :

AN :

Gender: Female
Location :

โครงการคัดกรองมะเร็งลำไส้
(Colonoscopy Screening)

Screening Report (Colonoscopy)

ENDOSCOPIST
department gi

ASSISTANTS
N/A

ATTENDENT

PATIENT IN: -
OPERATION TIME: -
WITHDRAWAL TIME: -
INSERTION TIME: -
PLACE :
ENDOSCOPE USED : GIF-1100-OR01 SN 2201520
[GIF-1100]
BRIEF HISTORY :
INDICATION : CRC screening
ANESTHESIA : IV sedation
MEDICATION : N/A
BOWEL PREPARATION : Excellent
TECHNIQUE : None
FINDINGS:

Anal canal:	Normal
Rectum:	Normal
Sigmoid Colon:	Normal
Descending Colon:	Normal
Splenic flexure:	Normal
Transverse Colon:	Normal
Hepatic flexure:	Normal
Ascending Colon:	Normal
Appendiceal Orifice:	Normal
Cecum:	Normal
Terminal ileum:	N/A

POST-DIAGNOSTIC
Normal Colonoscopy
PROCEDURE
4523 Colonoscopy

COMPLICATION : No Immediate Complication
ESTIMATED BLOOD LOSS : N/A
BLOOD TRANSFUSION : N/A
PLAN : N/A



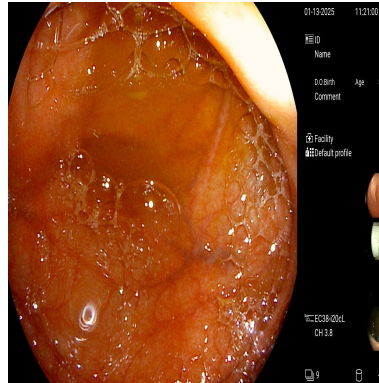

[1]Cecum



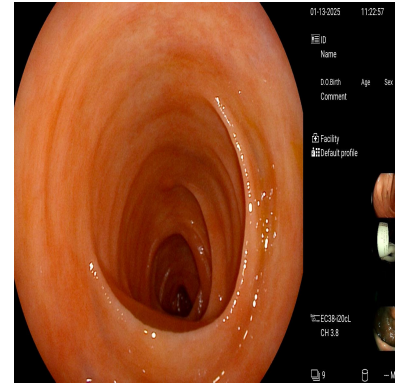

[2]Transverse Colon



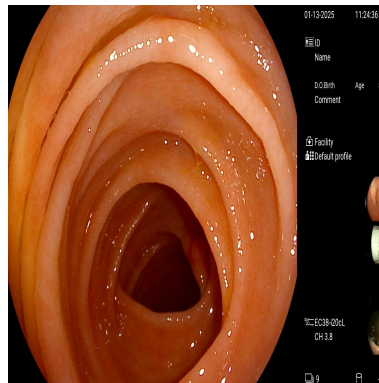

[3]Transverse Colon



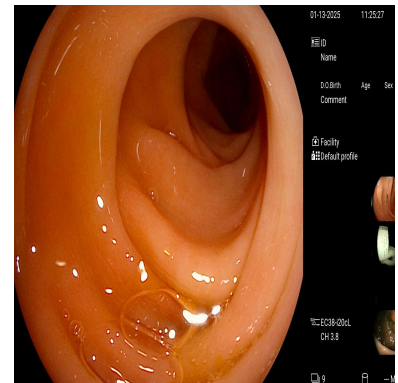

[4]Descending Colon



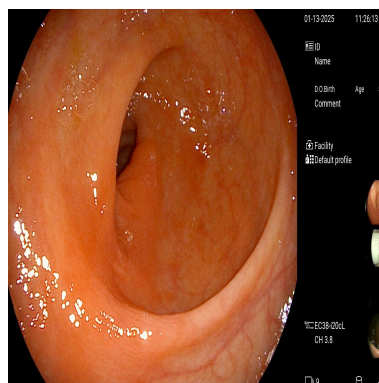

[5]Rectum

Signature _____ department gi

Reported by EndoINDEX