



โรงพยาบาลสุพรรณจันทน์

168 ม.3 ต.ด่านซ้าย อ.ด่านซ้าย จ.เลย
42120

HN : 00153968

Name : นายทวี ฅวงค์
Age : 01-01-1959 (66 ปี)

Operation Date : 13-01-2568 11:11:25

Treatment Coverage :

AN :

Gender: Male
Location :

โครงการคัดกรองมะเร็งลำไส้
(Colonoscopy Screening)

Screening Report (Colonoscopy)

ENDOSCOPIST

นพ.สามารถ ภูวไพริศร

ASSISTANTS

N/A

ATTENDENT

PATIENT IN: 11:11:25

OPERATION TIME : 11:11:25 - 11:30:54 (19
Minutes)

WITHDRAWAL TIME : - 11:30:54 (690 Minutes)

INSERTION TIME : 11:11:25 - 00000000 (671
Minutes)

PLACE : Station02

ENDOSCOPE USED : GIF-1100-OR01 SN 2201520
[GIF-1100]

BRIEF HISTORY :

INDICATION :

ANESTHESIA : N/A

MEDICATION : N/A

BOWEL PREPARATION : None

TECHNIQUE : None

FINDINGS:

Anal canal:

Normal

Rectum:

Normal

Sigmoid Colon:

Normal

Descending Colon:

Normal

Splenic flexure:

Normal

Transverse Colon:

Normal

Hepatic flexure:

Normal

Ascending Colon:

Normal

Appendiceal Orifice:

Normal

Cecum:

Normal

Terminal ileum:

N/A

POST-DIAGNOSTIC

Normal Colonoscopy

PROCEDURE

4523 Colonoscopy

COMPLICATION : None Complication

ESTIMATED BLOOD LOSS : N/A

BLOOD TRANSFUSION : N/A

PLAN : N/A



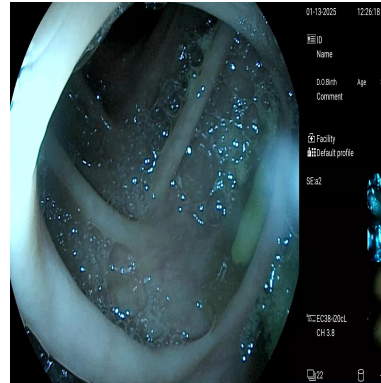

[1]



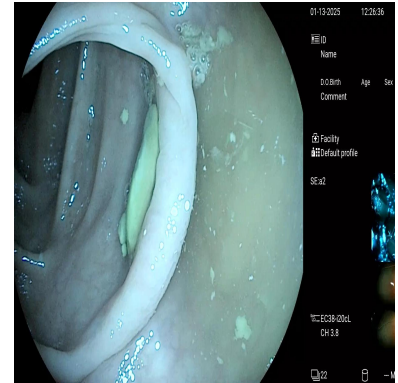

[2]



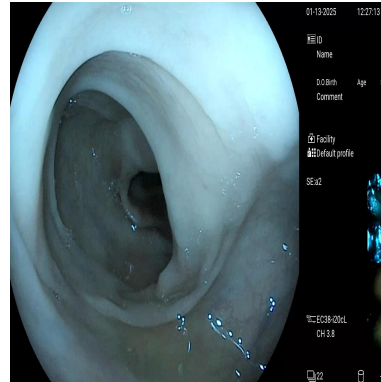

[3]



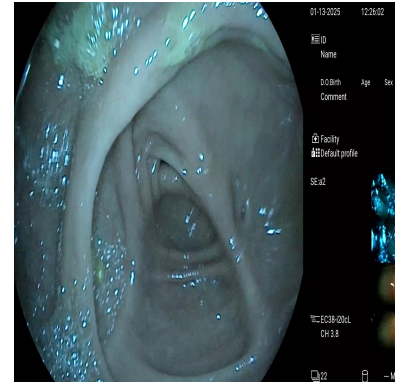

[4]



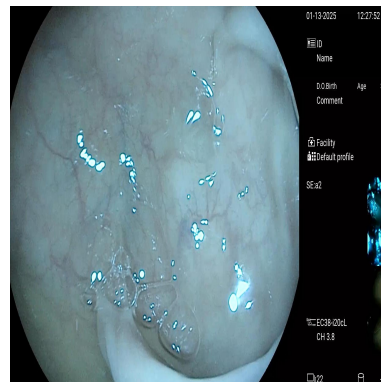

[5]



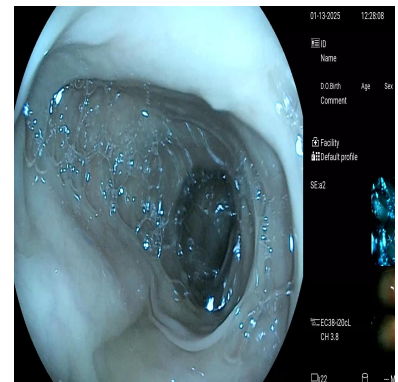

[6]



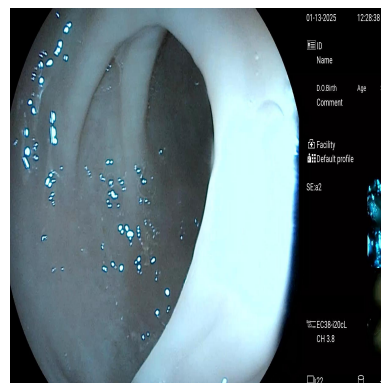

[7]

Signature _____ นพ.สามารถ ภูวไพริศร

Reported by EndoINDEX