



โรงพยาบาลด่านซ้าย

989/17 ถนนวอลจันทร์ แขวงวอลจันทร์
เขตบึงกุ่ม กทม. 10230

HN :00001_20222

Name : นายtest test

Age : 01-01-2015 (10 ปี)

Operation Date : 10-01-2568

Treatment Coverage :

AN :

Gender: Male

Location :

Equipment : GIF-1100 GIF-XP180

หน่วยส่องกล้องทางเดินอาหาร

(Digestive Endoscopy Department)

Digestive Endoscopy Report (Colonoscopy)

ENDOSCOPIST

แพทย์นัดหมาย -

ASSISTANTS

555555555

ATTENDENT

PATIENT IN: -

OPERATION TIME : -

WITHDRAWAL TIME : -

INSERTION TIME : -

Boston Bowel Prep Score : -

PLACE : Scope 1

ENDOSCOPE USED : GIF-1100-OR01 SN 2201520
[GIF-1100]

BRIEF HISTORY :

INDICATION :

ANESTHESIA : N/A

MEDICATION : N/A

BOWEL PREPARATION : Excellent

TECHNIQUE : CO2 Sufflation
2nd forward view right sided colon

FINDINGS:

Anal canal: Normal

Rectum: Normal

Sigmoid Colon: Normal

Descending Colon: Normal

Splenic flexure: Normal

Transverse Colon: Normal

Hepatic flexure: Normal

Ascending Colon: Normal

Appendiceal Orifice: Normal

Cecum: Normal

Terminal ileum: Normal

POST-DIAGNOSTIC

K635 Colonic polyp

C180 CA Cecum

C20 CA Rectum

PROCEDURE

4523 Colonoscopy

COMPLICATION : Perforation

No Immediate Complication

ESTIMATED BLOOD LOSS : N/A

BLOOD TRANSFUSION : N/A

PLAN : N/A



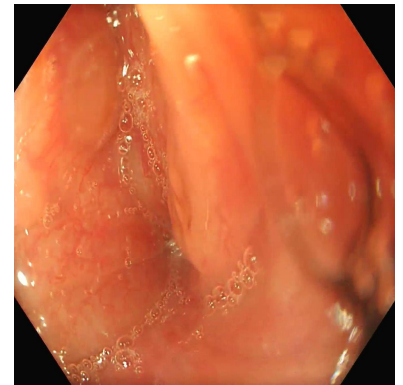

[1]



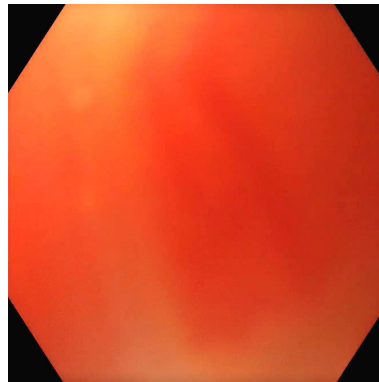

[2]



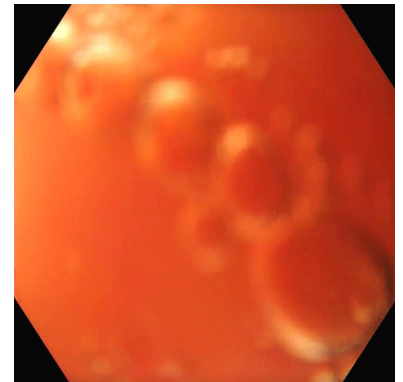

[3]



[4]



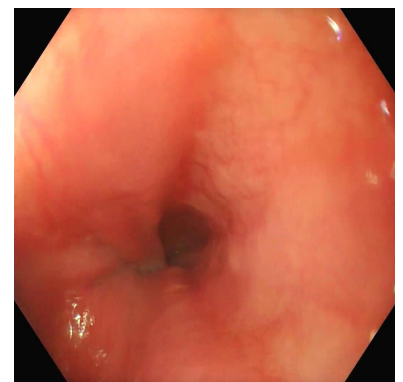

[5]



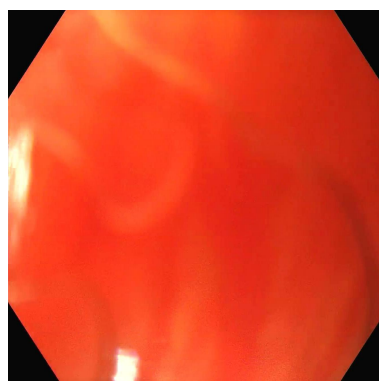

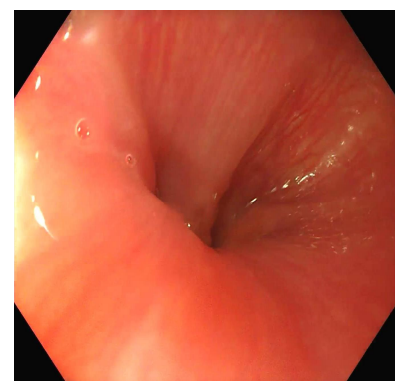

Signature _____ แพทย์นัดหมาย -

Reported by EndoINDEX



โรงพยาบาลด่านซ้าย

989/17 ถนนวอลจันทร์ แขวงวอลจันทร์
เขตบึงกุ่ม กทม. 10230

หน่วยส่องกล้องทางเดินอาหาร

(Digestive Endoscopy Department)

Digestive Endoscopy Report (Colonoscopy)

HN :00001_20222

Name : นายtest test

Age : 01-01-2015 (10 ปี)

Operation Date : 10-01-2568

Treatment Coverage :

AN :

Gender: Male

Location :

Equipment : GIF-1100 GIF-XP180



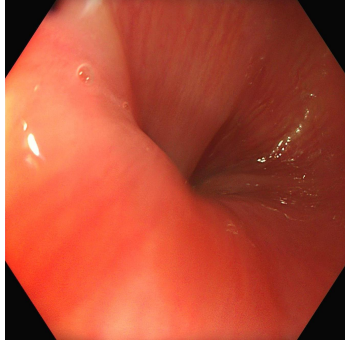

[8]



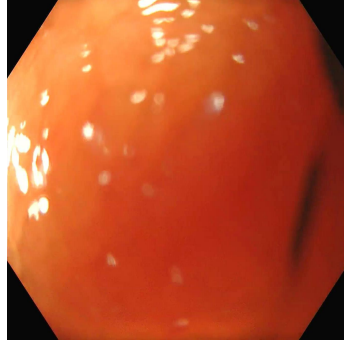

[9]



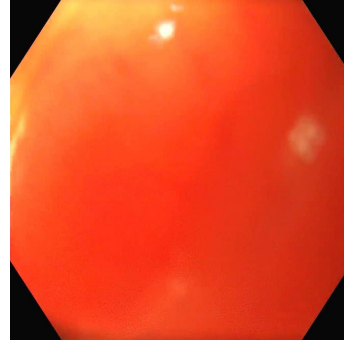

[10]



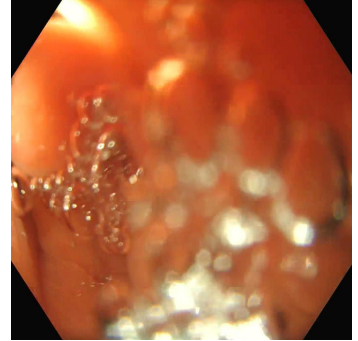

[11]



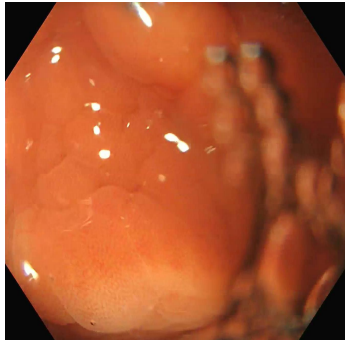

[12]

Signature_____แพทย์นัดหมาย -

Reported by EndoINDEX