



โรงพยาบาลศิริราช

42 ตำบล ระแงง อำเภอ ศีขรภูมิ สุรินทร์
32110 044 561 341

HN :00001_82789

Name : พระอำพร ทองนุด

Age : 01-01-1972 (53 ปี)

Operation Date : 13-01-2568 08:45:20

Treatment Coverage :

AN :

Gender: Male

Location :

Equipment : medica

หน่วยส่องกล้องทางเดินอาหาร

(Digestive Endoscopy Department)

Digestive Endoscopy Report (Colonoscopy)

ENDOSCOPIST

พญ.จิรวัตร เจียมเจริญ

ASSISTANTS

N/A

ATTENDENT

PATIENT IN: 08:45:20

OPERATION TIME : 08:45:20 - 09:31:37 (46 Minutes)

WITHDRAWAL TIME : - 09:31:37 (571 Minutes)

INSERTION TIME : 08:45:20 - 00000000 (525 Minutes)

PLACE : Station01

ENDOSCOPE USED : medica SN 00000 [medica]

BRIEF HISTORY : Screening colonoscopy

INDICATION : CRC screening

ANESTHESIA : N/A

MEDICATION : N/A

PRE-DIAGNOSTIC : Screening colonoscopy

BOWEL PREPARATION : Good

TECHNIQUE : None

FINDINGS:

Anal canal: internal hemorrhoid with out bleeding

Sigmoid Colon: A sessile polyp 3 mm at 25 cm from AV >>> bx, A sessile polyp 3 mm at 15 cm from AV >>> bx, A sessile polyp 10 mm NICE 2 at 15 cm from AV >>> hot snare with polypectomy with clip was done, Multiple diverticulosis

Transverse Colon: Multiple diverticulosis

Ascending Colon: Multiple diverticulosis

POST-DIAGNOSTIC

K635 Colonic polyp

K573 Diverticulitis/Diverticulosis/Diverticulum

I842 Internal hemorrhoids without complication

I845 External hemorrhoids with complications

PROCEDURE

4523 Colonoscopy

Hemoclip 1 pcs. 4542 Polypectomy

COMPLICATION : No Immediate Complication

ESTIMATED BLOOD LOSS : N/A

BLOOD TRANSFUSION : N/A

PLAN : N/A



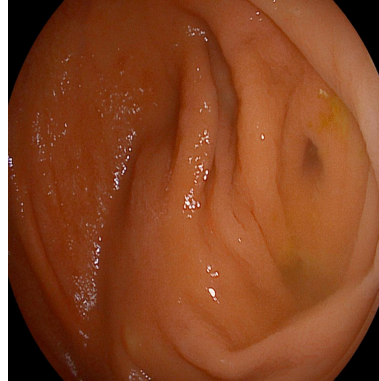

[1]Cecum



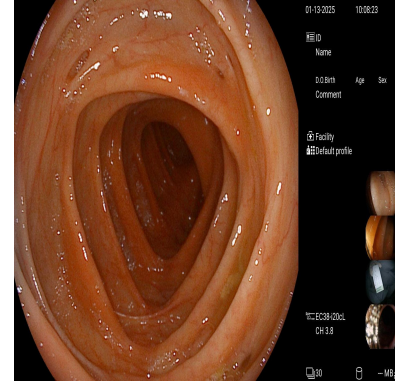

[2]Ascending Colon



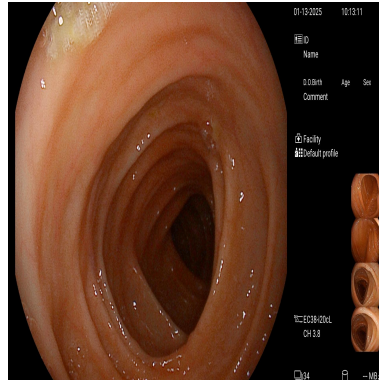

[3]Transverse Colon



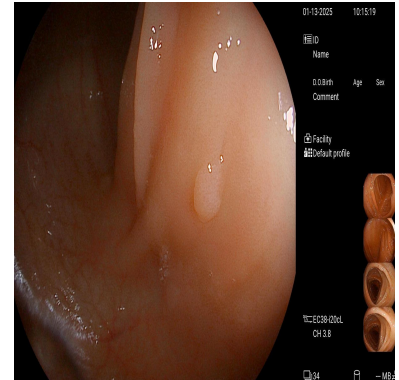

[4]Sigmoid Colon



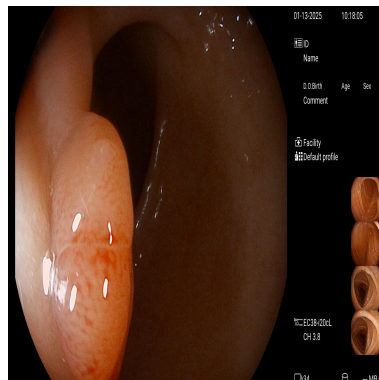

[5]Sigmoid Colon



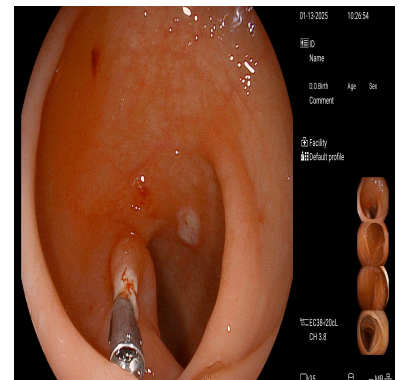

[6]Sigmoid Colon



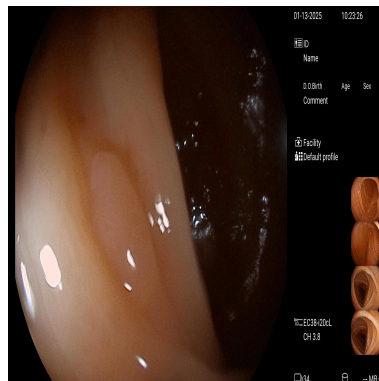

[7]Sigmoid Colon



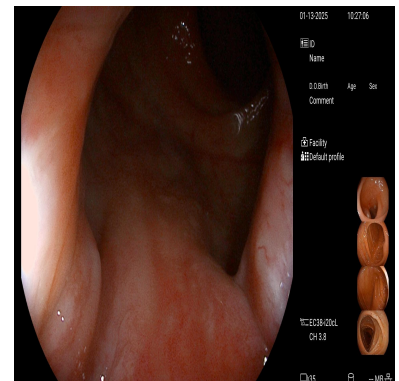

[8]Rectum

Signature _____ พญ.จิรวัตร เจียมเจริญ

Reported by EndoINDEX



โรงพยาบาลศิครัมภ์

42 ตำบล ระแงง อำเภอ ศิครัมภ์ สุรินทร์
32110 044 561 341

หน่วยส่องกล้องทางเดินอาหาร
(Digestive Endoscopy Department)

Digestive Endoscopy Report (Colonoscopy)

HN :00001_82789

Name : พระอำพร ทองบุตร

Age : 01-01-1972 (53 ปี)

Operation Date : 13-01-2568 08:45:20

Treatment Coverage :

AN :

Gender: Male

Location :

Equipment : medica



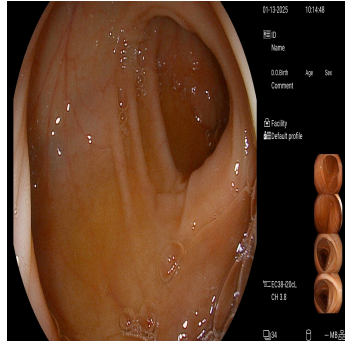

[9] Descending Colon

Signature_____ พญ.จิรวัด เจียมเจริญ

Reported by EndoINDEX