



โรงพยาบาลสุราษฎร์ธานี

168 ม.3 ต.ด่านซ้าย อ.ด่านซ้าย จ.เลย
42120

HN : **Screening-021**

Name : นางชุม หิรัญโท
Age : 01-01-1965 (60 ปี)

Operation Date : 14-01-2568 11:05:32

Treatment Coverage :

AN :

Gender: Female
Location :

โครงการคัดกรองมะเร็งลำไส้
(Colonoscopy Screening)

Screening Report (**Colonoscopy**)

ENDOSCOPIST

พญ.วันยศิริ สุวรรณพันธ์

ASSISTANTS

N/A

ATTENDENT

PATIENT IN: 11:05:32

OPERATION TIME : 11:05:32 - 11:19:56 (14 Minutes)

WITHDRAWAL TIME : - 11:19:56 (679 Minutes)

INSERTION TIME : 11:05:32 - 00000000 (665 Minutes)

PLACE : Scope 1

ENDOSCOPE USED : GIF-1100-OR01 SN 2201520 [GIF-1100]

BRIEF HISTORY :

INDICATION : CRC screening

ANESTHESIA : IV sedation

MEDICATION : N/A

BOWEL PREPARATION : Excellent

TECHNIQUE : None

FINDINGS:

Anal canal:	Normal
Rectum:	Normal
Sigmoid Colon:	Normal
Descending Colon:	Normal
Splenic flexure:	Normal
Transverse Colon:	Normal
Hepatic flexure:	Normal
Ascending Colon:	Normal
Appendiceal Orifice:	Normal
Cecum:	Normal
Terminal ileum:	Normal

POST-DIAGNOSTIC

Normal Colonoscopy

PROCEDURE

4523 Colonoscopy

COMPLICATION : No Immediate Complication

ESTIMATED BLOOD LOSS : N/A

BLOOD TRANSFUSION : N/A

PLAN : N/A



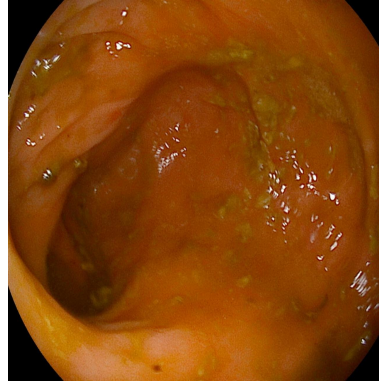

[1]Cecum



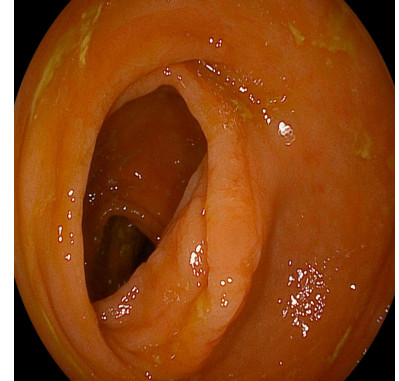

[2]Ascending Colon



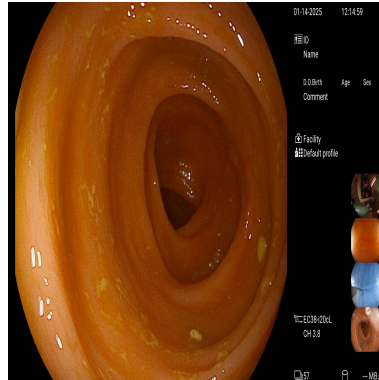

[3]Transverse Colon



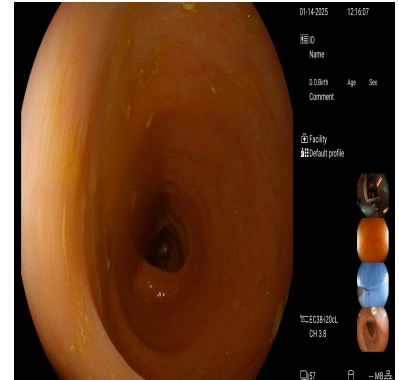

[4]Descending Colon



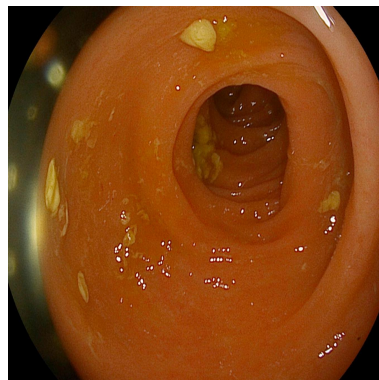

[5]Sigmoid Colon



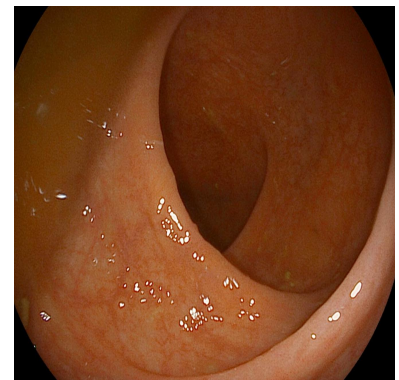

[6]Rectum

Signature _____ พญ.วันยศิริ สุวรรณพันธ์

Reported by EndoINDEX