



โรงพยาบาลสุราษฎร์ธานี

168 ม.3 ต.ด่านซ้าย อ.ด่านซ้าย จ.เลย
42120

HN : Screening-026

Name : นางกนกม ศรีบุญรินทร์
Age : 01-01-1971 (54 ปี)

AN :

Gender: Female
Location :

โครงการคัดกรองมะเร็งลำไส้
(Colonoscopy Screening)

Operation Date : 14-01-2568 09:41:01
Treatment Coverage :

Screening Report (Colonoscopy)

ENDOSCOPIST

นพ.ทวี รัตนชูก

ASSISTANTS

N/A

ATTENDENT

PATIENT IN: 09:41:01

OPERATION TIME : 09:41:01 - 09:51:05 (10 Minutes)

WITHDRAWAL TIME : - 09:51:05 (591 Minutes)

INSERTION TIME : 09:41:01 - 00000000 (581 Minutes)

PLACE : Scope 1

ENDOSCOPE USED : GIF-1100-OR01 SN 2201520 [GIF-1100]

BRIEF HISTORY :

INDICATION : CRC screening

ANESTHESIA : IV sedation

MEDICATION : N/A

BOWEL PREPARATION : Excellent

TECHNIQUE : None

FINDINGS:

Anal canal:	Normal
Rectum:	Normal
Sigmoid Colon:	Normal
Descending Colon:	Normal
Splenic flexure:	Normal
Transverse Colon:	Normal
Hepatic flexure:	Normal
Ascending Colon:	Normal
Appendiceal Orifice:	Normal
Cecum:	Normal
Terminal ileum:	Normal

POST-DIAGNOSTIC

Normal Colonoscopy

PROCEDURE

4523 Colonoscopy

COMPLICATION : No Immediate Complication

ESTIMATED BLOOD LOSS : N/A

BLOOD TRANSFUSION : N/A

PLAN : N/A



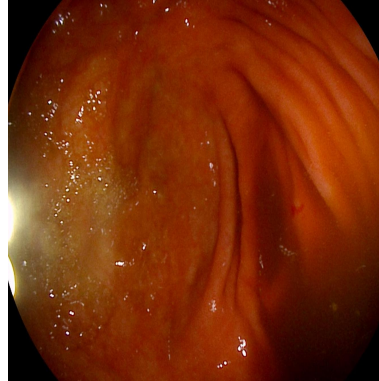

[1]Appendiceal Orifice



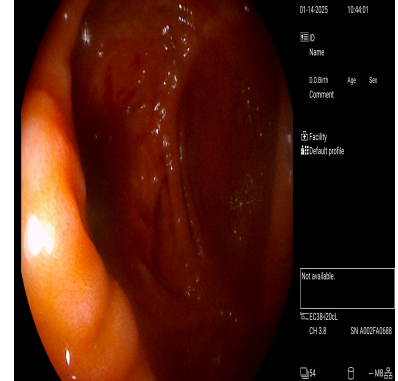

[2]



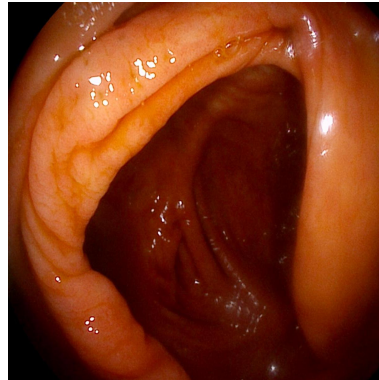

[3]Cecum



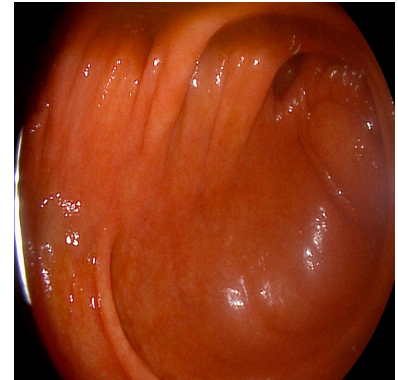

[4]Ascending Colon



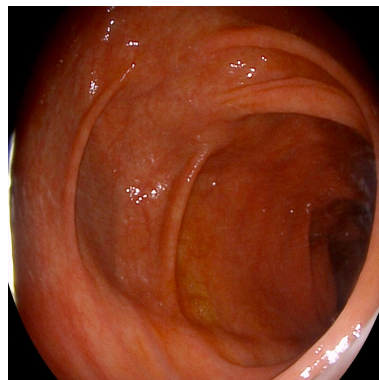

[5]Hepatic flexure



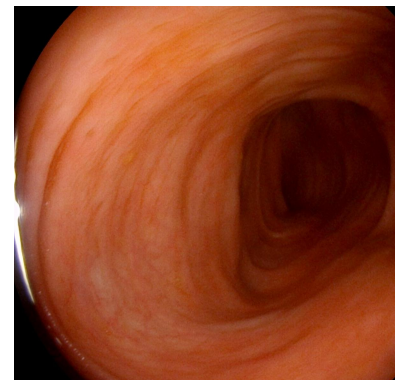

[6]



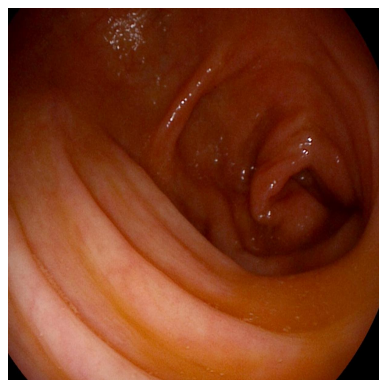

[7]Transverse Colon



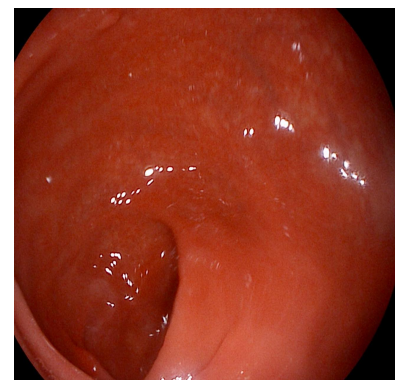

[8]Sigmoid Colon

Signature _____ นพ.ทวี รัตนชูก

Reported by EndoINDEX



โรงพยาบาลสุพรรณจันทร์

168 ม.3 ต.ด่านซ้าย อ.ด่านซ้าย จ.เลย
42120

HN : **Screening-026**

Name : นางณอม ศรีบุรินทร์
Age : 01-01-1971 (54 ปี)

AN :

Gender: Female
Location :

โครงการคัดกรองมะเร็งลำไส้

(Colonoscopy Screening)

Operation Date : 14-01-2568 09:41:01

Treatment Coverage :

Screening Report (**Colonoscopy**)



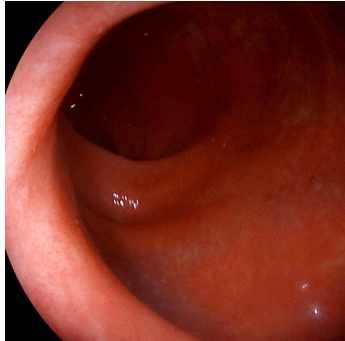

[9] Anal canal



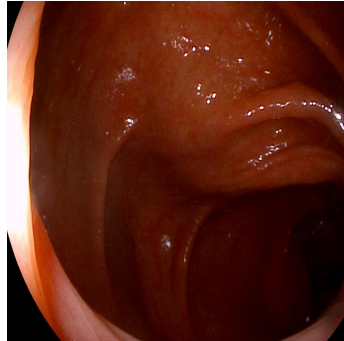

[10]

Signature _____ นพ.ทวี รัตนสุขเอก

Reported by EndoINDEX