



โรงพยาบาลด่านซ้าย

HN :00001_TEST20250110

AN :

989/17 ถนนวอลจันทร์ แขวงวอลจันทร์
เขตเมืองชุม กทม. 10230

Name : นายtest test
Age : 01-01-1994 (31 ปี)

Gender: Male

Location :

โครงการคัดกรองมะเร็งลำไส้
(Colonoscopy Screening)

Operation Date : 10-01-2568
Treatment Coverage :

Equipment : GIF-1100 GIF-XP180

Screening Report (Colonoscopy)

ENDOSCOPIST

ASSISTANTS

ATTENDENT

แพทย์นัดหมาย -

N/A

PATIENT IN: -

OPERATION TIME : -

WITHDRAWAL TIME : -

INSERTION TIME : -

Boston Bowel Prep Score : -

PLACE : Scope 1

ENDOSCOPE USED : GIF-1100-OR01 SN 2201520
[GIF-1100]

BRIEF HISTORY :

INDICATION :

ANESTHESIA : N/A

MEDICATION : N/A

BOWEL PREPARATION : None

TECHNIQUE : None

FINDINGS:

Anal canal:

Normal

Rectum:

Normal

Sigmoid Colon:

Normal

Descending Colon:

Normal

Splenic flexure:

Normal

Transverse Colon:

Normal

Hepatic flexure:

Normal

Ascending Colon:

Normal

Appendiceal Orifice:

Normal

Cecum:

Normal

Terminal ileum:

Normal

POST-DIAGNOSTIC
PROCEDURE

4523 Colonoscopy

COMPLICATION : None Complication

ESTIMATED BLOOD LOSS : N/A

BLOOD TRANSFUSION : N/A

PLAN : N/A



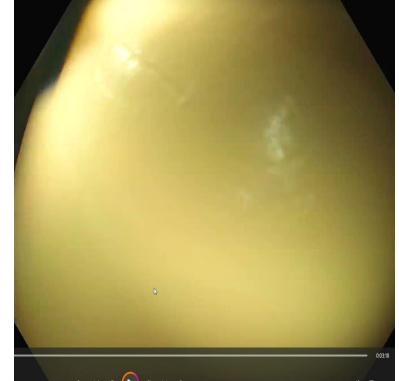

[1]



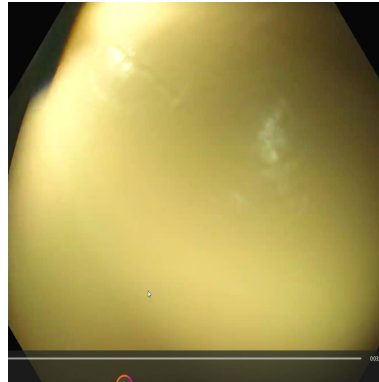

[2]



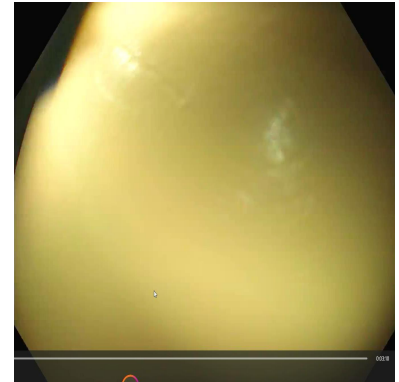

[3]



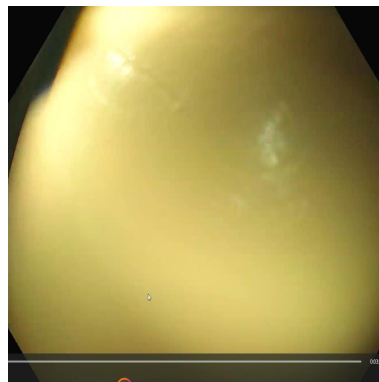

[4]



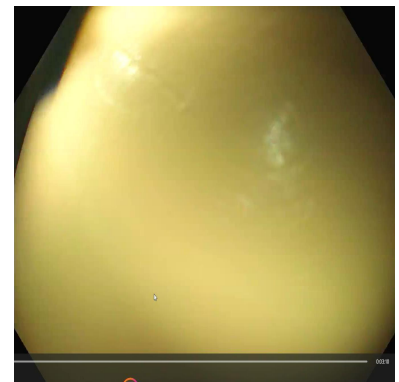

[5]

Signature _____ แพทย์นัดหมาย -

Reported by EndoINDEX