



โรงพยาบาลศิครินทร์

42 ตำบล ระแงง อำเภอ ศิครินทร์ สุรินทร์
32110 044 561 341

หน่วยส่องกล้องทางเดินอาหาร

(Digestive Endoscopy Department)

Digestive Endoscopy Report (Colonoscopy)

HN :00001_TEST20250129

Name : นายtest test

Age : 01-01-2015 (10 ปี)

Operation Date : 29-01-2568

Treatment Coverage :

AN :

Gender: Male

Location :

Equipment :

ENDOSCOPIST

พญ. SUR(GEN) ENT01

ASSISTANTS

N/A

ATTENDENT

PATIENT IN: -

OPERATION TIME : -

WITHDRAWAL TIME : -

INSERTION TIME : -

PLACE :

ENDOSCOPE USED :

BRIEF HISTORY :

INDICATION :

ANESTHESIA : N/A

MEDICATION : N/A

BOWEL PREPARATION : None

TECHNIQUE : None

FINDINGS:

Anal canal:

Normal

Rectum:

Normal

Sigmoid Colon:

Normal

Descending Colon:

Normal

Splenic flexure:

Normal

Transverse Colon:

Normal

Hepatic flexure:

Normal

Ascending Colon:

Normal

Appendiceal Orifice:

Normal

Cecum:

Normal

Terminal ileum:

Normal

POST-DIAGNOSTIC

Normal Colonoscopy

PROCEDURE

None Other Procedure

COMPLICATION : No Immediate Complication

ESTIMATED BLOOD LOSS : N/A

BLOOD TRANSFUSION : N/A

PLAN : N/A



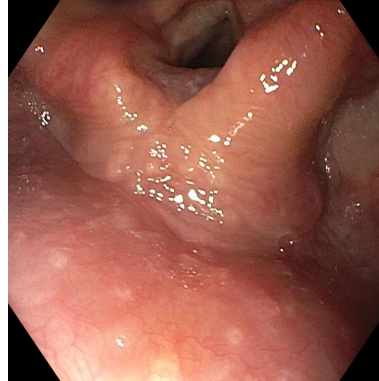

[1]



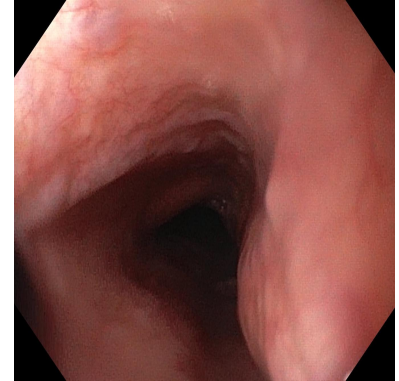

[2]



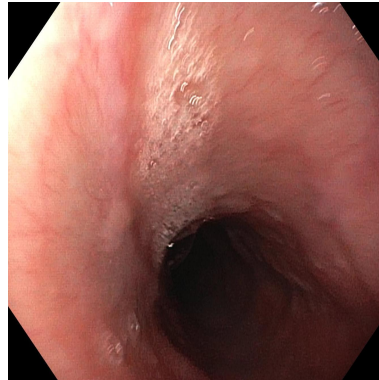

[3]



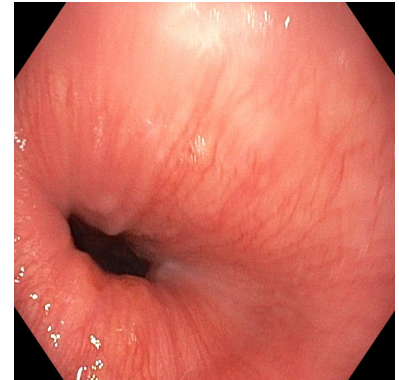

[4]



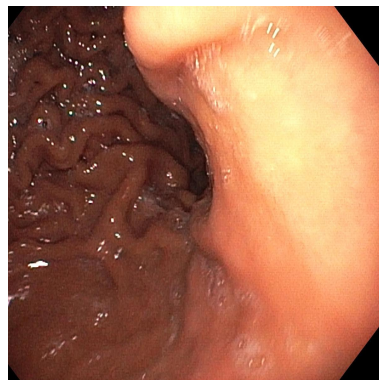

[5]



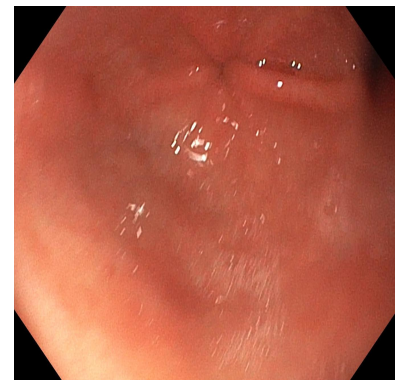

[6]



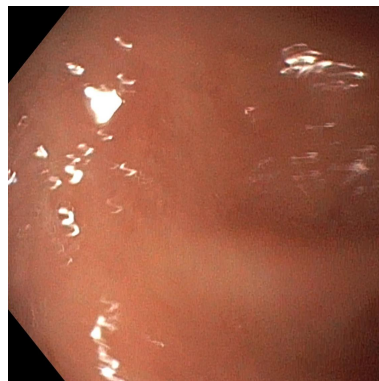

[7]



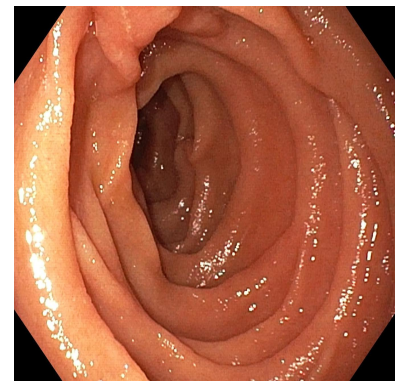

[8]

Signature

พญ. SUR(GEN) ENT01

Reported by EndoINDEX



โรงพยาบาลศิริราช

42 ตำบล ระแงง อำเภอ ศิริราช สุรินทร์
32110 044 561 341

หน่วยส่องกล้องทางเดินอาหาร
(Digestive Endoscopy Department)

Digestive Endoscopy Report (Colonoscopy)

HN :00001_TEST20250129

Name : นายtest test

Age : 01-01-2015 (10 ปี)

Operation Date : 29-01-2568

Treatment Coverage :

AN :

Gender: Male

Location :

Equipment :



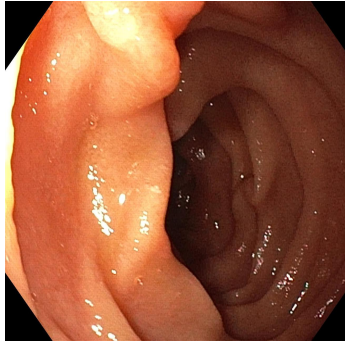

[9]



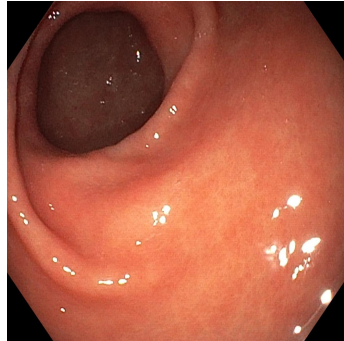

[10]



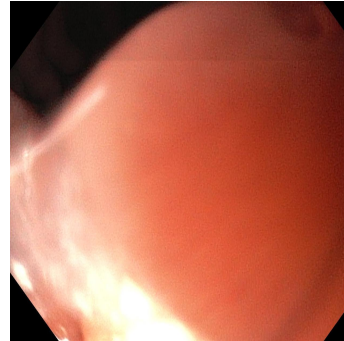

[11]



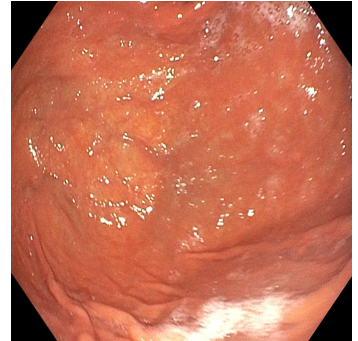

[12]



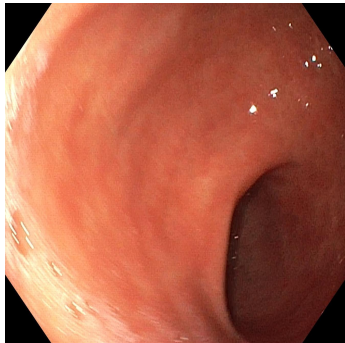

[13]

Signature

พญ. SUR(GEN) ENT01

Reported by EndoINDEX