โรงพยาบาลด่านซ้าย
989/17 ถนนนวลจันทร์ แขวงนวลจันทร์ เขตบึงกุ่ม กทม. 10230

HN : testscreening
Name : นายtest test
Age : 01-01-2015 (10 ปี)
Operation Date : 12-01-2568
Treatment Coverage :

AN :
Gender: Male
Location :
Equipment : GIF-1100 GIF-XP180

โครงการคัดกรองมะเร็งลำไส้
(Colonoscopy Screening)
Screening Report (Colonoscopy)

ENDOSCOPIST **ASSISTANTS** **ATTENDENT**

Prof.Christopher Thomson N/A

PATIENT IN: -
OPERATION TIME : -
WITHDRAWAL TIME : -
INSERTION TIME : -
Boston Bowel Prep Score : -
PLACE : Scope 1
ENDOSCOPE USED : GIF-1100-OR01 SN 2201520 [GIF-1100]
BRIEF HISTORY :
INDICATION :
ANESTHESIA : N/A
MEDICATION : N/A
BOWEL PREPARATION : None
TECHNIQUE : None
FINDINGS:

Anal canal:	Normal
Rectum:	Normal
Sigmoid Colon:	Normal
Descending Colon:	Normal
Splenic flexure:	Normal
Transverse Colon:	Normal
Hepatic flexure:	Normal
Ascending Colon:	Normal
Appendiceal Orifice:	Normal
Cecum:	Normal
Terminal ileum:	Normal

POST-DIAGNOSTIC
Normal Colonoscopy
PROCEDURE
None Other Procedure

COMPLICATION : None Complication
ESTIMATED BLOOD LOSS : N/A
BLOOD TRANSFUSION : N/A
PLAN : N/A

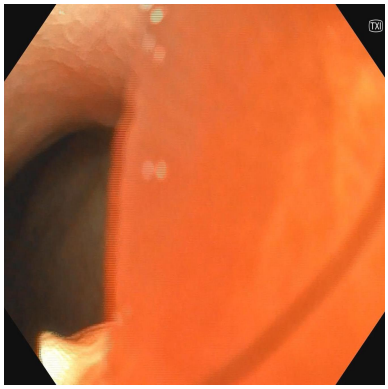
[1]

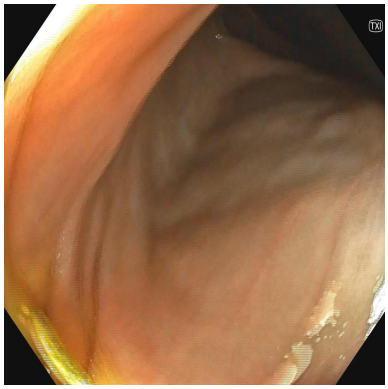
[2]

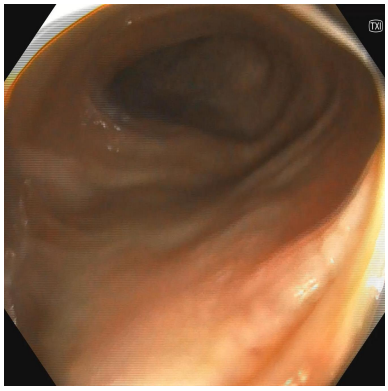
[3]

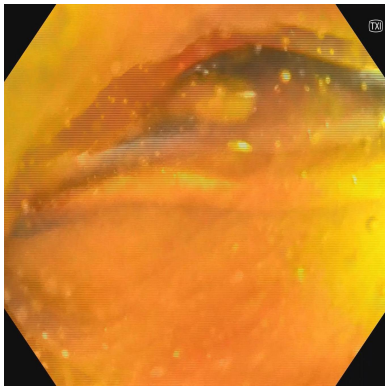
[4]

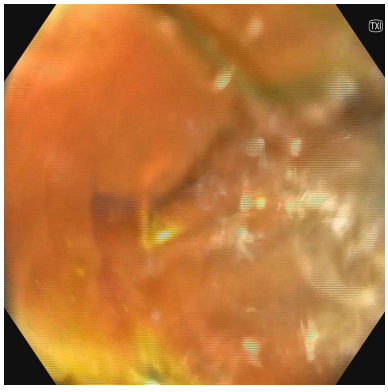
[5]

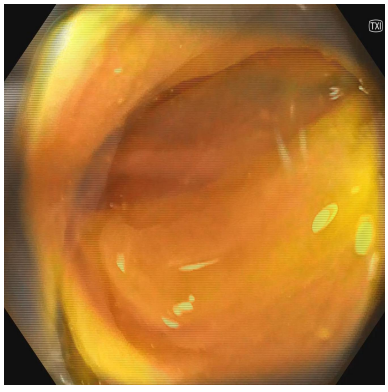
[6]

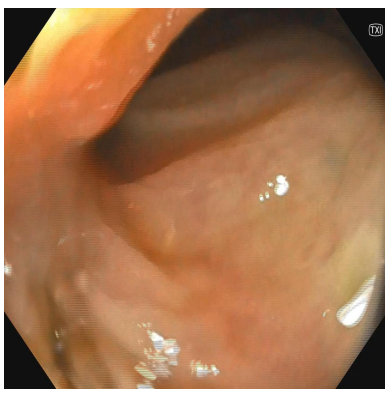
[7]

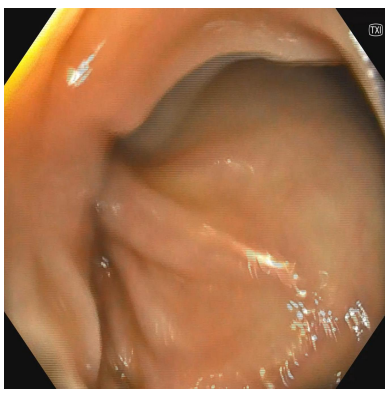
[8]

Signature_____ **Prof.Christopher Thomson** **Reported by EndoINDEX**

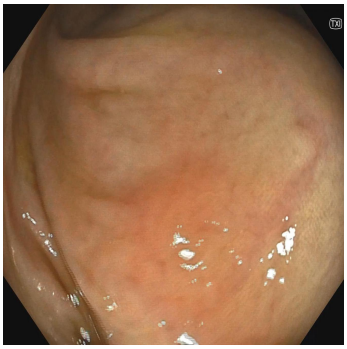
[9]

[10]

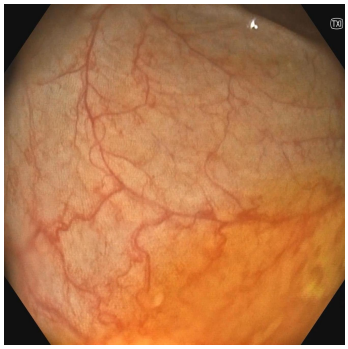
[11]

[12]

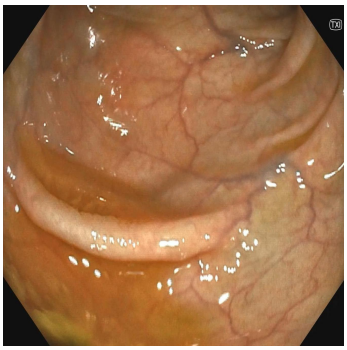
[13]

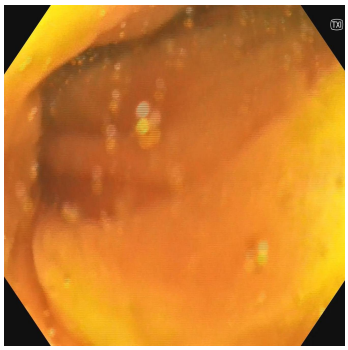
[14]

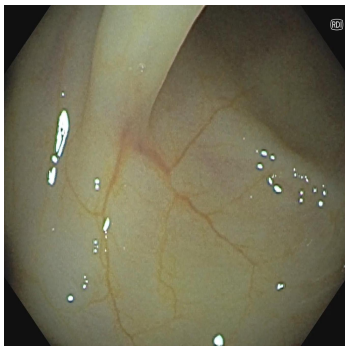
[15]

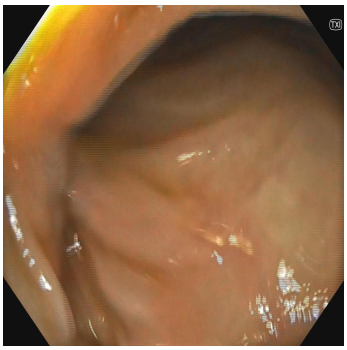
[16]

Signature_____ Prof.Christopher Thomson

Reported by EndoINDEX