



โรงพยาบาลด่านซ้าย

989/17 ถนนพลจันทร์ แขวงพลจันทร์
เขตเมืองชุม ทท. 10230

HN : **testscreening**

Name : นายtest test
Age : 01-01-2015 (10 ปี)

Operation Date : 12-01-2568

Treatment Coverage :

AN :

Gender: Male

Location :

Equipment : GIF-1100 GIF-XP180

โครงการคัดกรองมะเร็งลำไส้
(Colonoscopy Screening)

Screening Report (**Colonoscopy**)

ENDOSCOPIST

ASSISTANTS

ATTENDENT

Prof.Christopher Thomson N/A

PATIENT IN: -

OPERATION TIME : -

WITHDRAWAL TIME : -

INSERTION TIME : -

Boston Bowel Prep Score : -

PLACE : Scope 1

ENDOSCOPE USED : GIF-1100-OR01 SN 2201520
[GIF-1100]

BRIEF HISTORY :

INDICATION :

ANESTHESIA : N/A

MEDICATION : N/A

BOWEL PREPARATION : None

TECHNIQUE : None

FINDINGS:

Anal canal:

Normal

Rectum:

Normal

Sigmoid Colon:

Normal

Descending Colon:

Normal

Splenic flexure:

Normal

Transverse Colon:

Normal

Hepatic flexure:

Normal

Ascending Colon:

Normal

Appendiceal Orifice:

Normal

Cecum:

Normal

Terminal ileum:

Normal

POST-DIAGNOSTIC

Normal Colonoscopy

PROCEDURE

None Other Procedure

COMPLICATION : None Complication

ESTIMATED BLOOD LOSS : N/A

BLOOD TRANSFUSION : N/A

PLAN : N/A



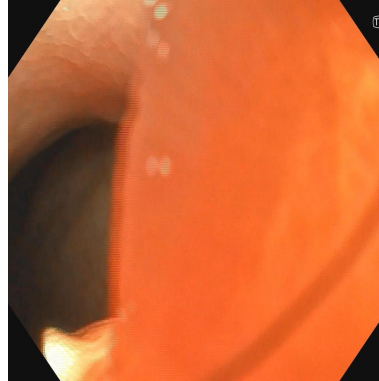

[1]



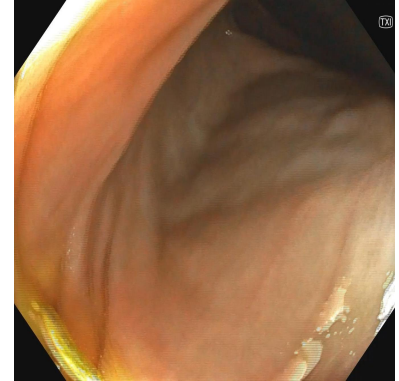

[2]



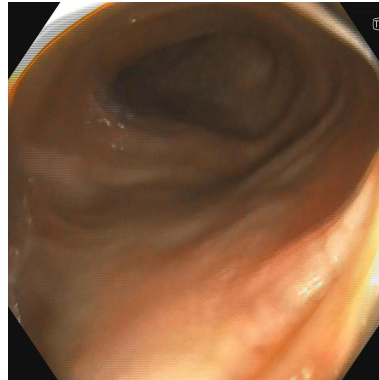

[3]



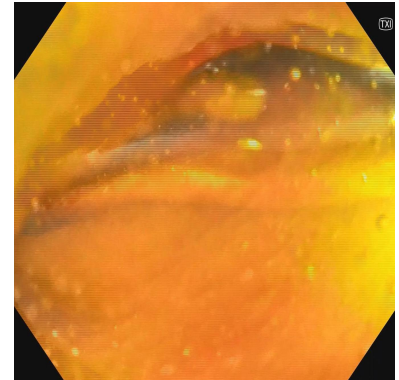

[4]



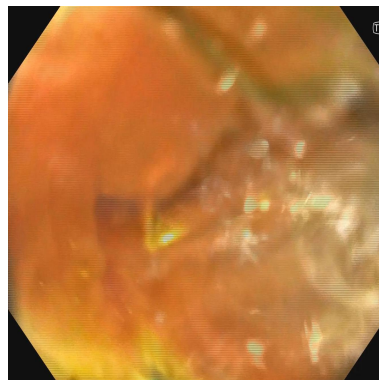

[5]



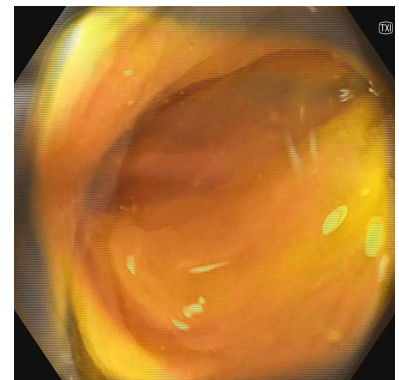

[6]



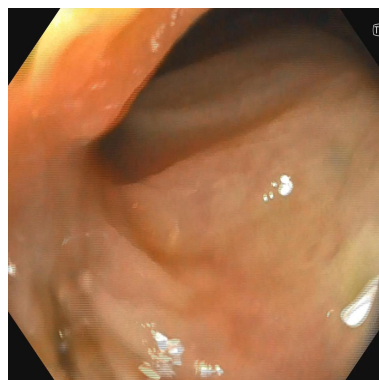

[7]



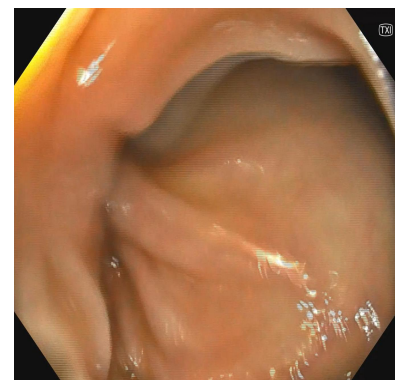

[8]

Signature _____ Prof.Christopher Thomson

Reported by EndoINDEX



โรงพยาบาลด่านซ้าย

989/17 ถนนวลจันทร์ แขวงวลจันทร์
เขตเมืองชุม กทม. 10230

HN : **testscreening**

Name : นายtest test

Age : 01-01-2015 (10 ปี)

Operation Date : 12-01-2568

Treatment Coverage :

AN :

Gender: Male

Location :

Equipment : GIF-1100 GIF-XP180

โครงการคัดกรองมะเร็งลำไส้

(Colonoscopy Screening)

Screening Report (**Colonoscopy**)



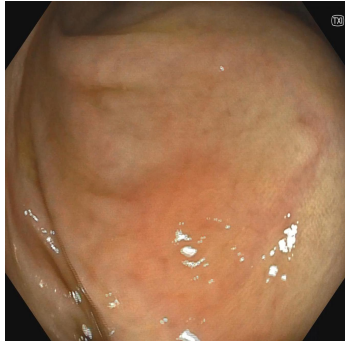

[9]



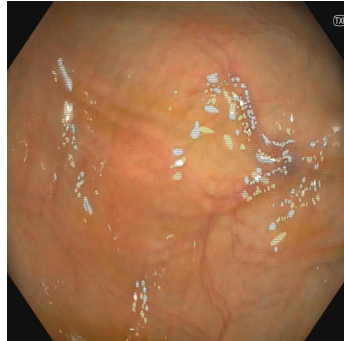

[10]



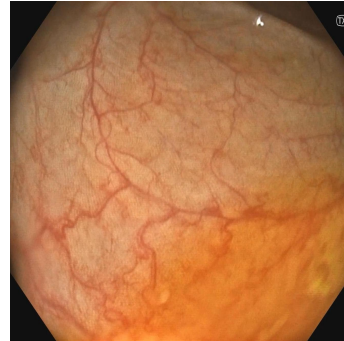

[11]



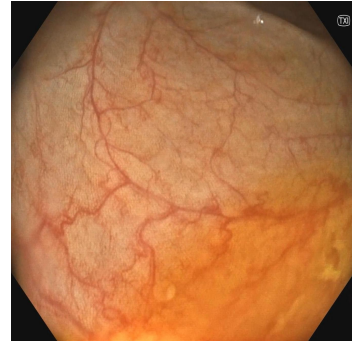

[12]



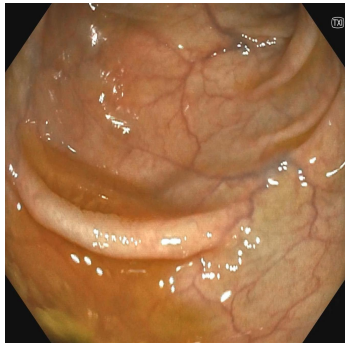

[13]



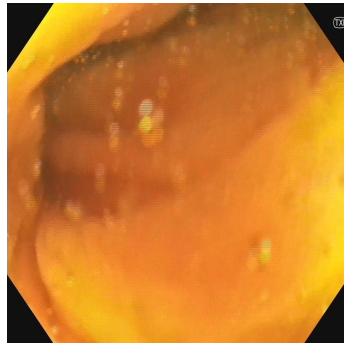

[14]



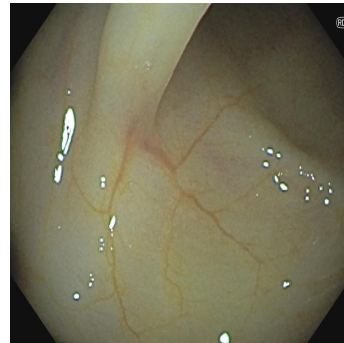

[15]



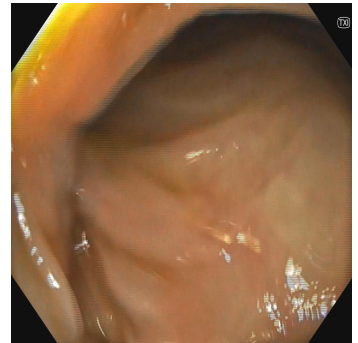

[16]

Signature_____ Prof.Christopher Thomson

Reported by EndoINDEX