



โรงพยาบาลด่านซ้าย

989/17 ถนนพลจันทร์ แขวงพลจันทร์
เขตเมืองชุม กทม. 10230

HN : **testscreening**

Name : นายtest test
Age : 01-01-2015 (10 ปี)

AN :

Gender: Male

Location :

Operation Date : 12-01-2568 01:02:03

Equipment : GIF-1100 GIF-XP180

โครงการคัดกรองมะเร็งลำไส้
(Colonoscopy Screening)

Treatment Coverage :

Screening Report **(Colonoscopy)**

ENDOSCOPIST

ASSISTANTS

ATTENDENT

Prof.Christopher Thomson N/A

PATIENT IN: 01:02:03

OPERATION TIME : 01:02:03 - 01:02:07 (0 Minutes)

WITHDRAWAL TIME : -

INSERTION TIME : -

Boston Bowel Prep Score : -

PLACE : Scope 1

ENDOSCOPE USED : GIF-1100-OR01 SN 2201520
[GIF-1100]

BRIEF HISTORY :

INDICATION :

ANESTHESIA : N/A

MEDICATION : N/A

BOWEL PREPARATION : None

TECHNIQUE : None

FINDINGS:

Anal canal:	Normal
Rectum:	Normal
Sigmoid Colon:	Normal
Descending Colon:	Normal
Splenic flexure:	Normal
Transverse Colon:	Normal
Hepatic flexure:	Normal
Ascending Colon:	Normal
Appendiceal Orifice:	Normal
Cecum:	Normal
Terminal ileum:	Normal

POST-DIAGNOSTIC

Normal Colonoscopy

PROCEDURE

None Other Procedure

COMPLICATION : None Complication

ESTIMATED BLOOD LOSS : N/A

BLOOD TRANSFUSION : N/A

PLAN : N/A



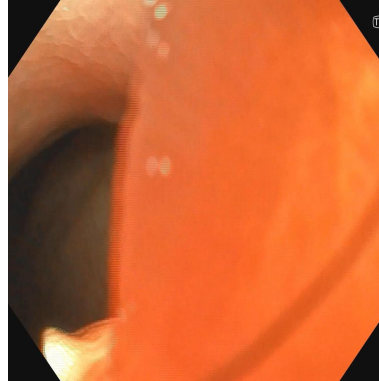

[1]



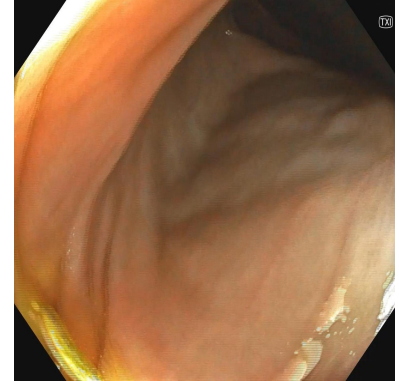

[2]



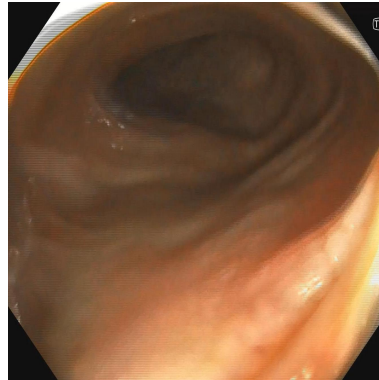

[3]



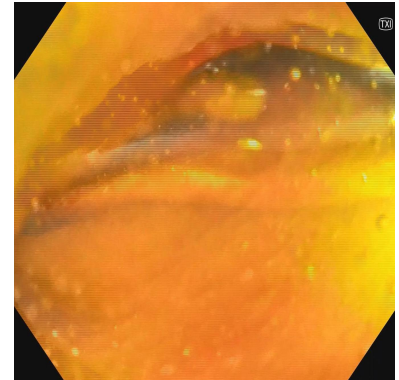

[4]



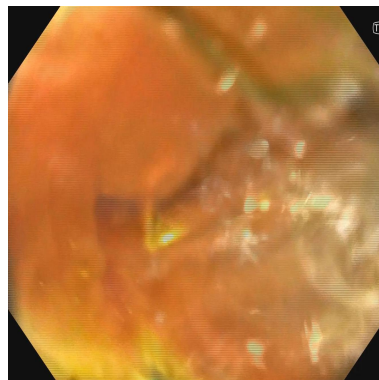

[5]



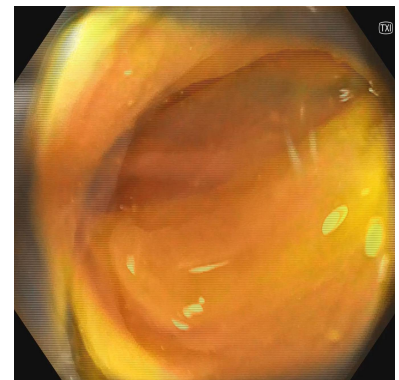

[6]



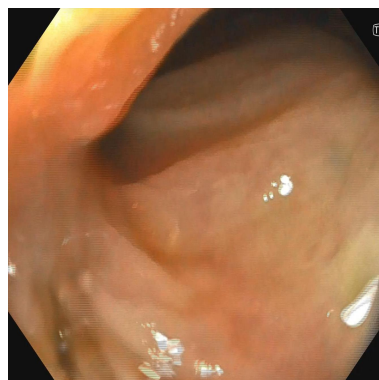

[7]



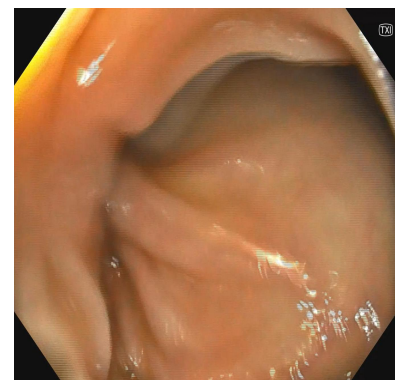

[8]

Signature _____ Prof.Christopher Thomson

Reported by EndoINDEX



โรงพยาบาลด่านซ้าย

989/17 ถนนวอลจันทร์ แขวงวอลจันทร์
เขตบึงกุ่ม กทม. 10230

HN : **testscreening**

Name : นายtest test
Age : 01-01-2015 (10 ปี)

AN :

Gender: Male

Location :

Operation Date : 12-01-2568 01:02:03

Equipment : GIF-1100 GIF-XP180

Treatment Coverage :

โครงการคัดกรองมะเร็งลำไส้

(Colonoscopy Screening)

Screening Report (**Colonoscopy**)



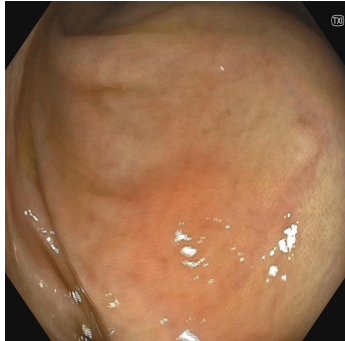

[9]



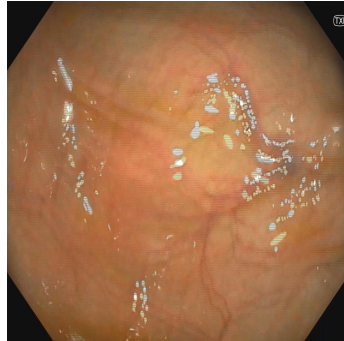

[10]



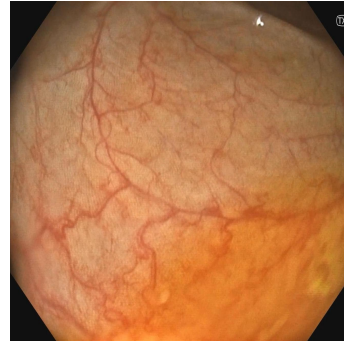

[11]



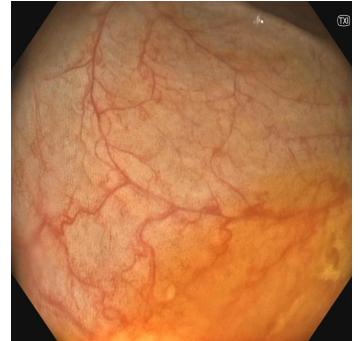

[12]



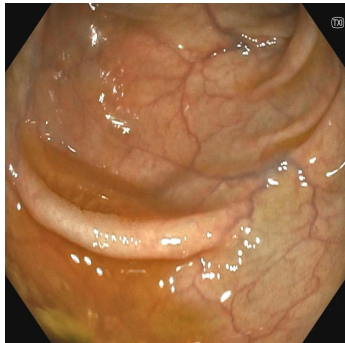

[13]



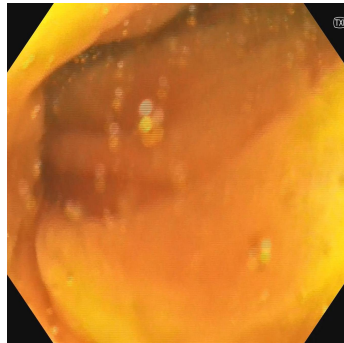

[14]



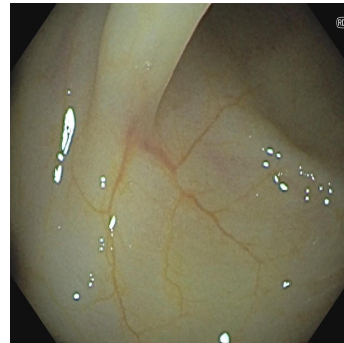

[15]



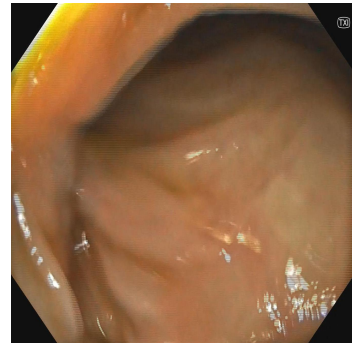

[16]

Signature_____ Prof.Christopher Thomson

Reported by EndoINDEX