



โรงพยาบาลสุ่งเนิน

280 ถนน มิตรสัมพันธ์ ตำบล สุ่งเนิน
อำเภอสุ่งเนิน นครราชสีมา 30170

HN : 000025577

Name : นายทอง พานทอง

Age : 01-01-1968 (57 ปี)

Operation Date : 02-04-2568 09:29:38

Treatment Coverage :

AN :

Gender: Male

Location :

โครงการคัดกรองมะเร็งลำไส้

(Colonoscopy Screening)

Screening Report (Colonoscopy)

ENDOSCOPIST

พว.อรรถพร ปฏิวงศ์ไพศาล

ASSISTANTS

N/A

ATTENDENT

PATIENT IN: 09:29:38

OPERATION TIME : 09:29:38 - 09:46:46 (17
Minutes)

WITHDRAWAL TIME : - 09:46:46 (586 Minutes)

INSERTION TIME : 09:29:38 - 00000000 (569
Minutes)

PLACE : Station 1

ENDOSCOPE USED :

BRIEF HISTORY :

INDICATION :

ANESTHESIA : N/A

MEDICATION : N/A

BOWEL PREPARATION : Good

TECHNIQUE : None

FINDINGS:

Anal canal:	Normal
Rectum:	Normal
Sigmoid Colon:	small sessile polyp 30 cm
Descending Colon:	Normal
Splenic flexure:	small sessile polyp 50 cm
Transverse Colon:	Normal
Hepatic flexure:	Normal
Ascending Colon:	Normal
Appendiceal Orifice:	Normal
Cecum:	Normal
Terminal ileum:	Normal

POST-DIAGNOSTIC

K635 Colonic polyp

PROCEDURE

4523 Colonoscopy

4542 Polypectomy

COMPLICATION : No Immediate Complication

ESTIMATED BLOOD LOSS : N/A

BLOOD TRANSFUSION : N/A

PLAN : N/A



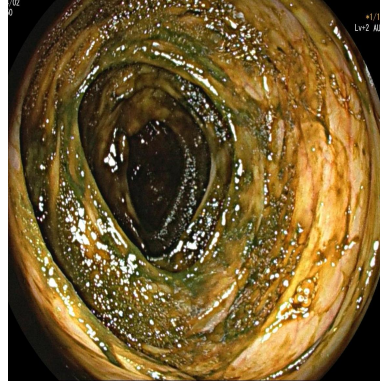

[1]Ascending Colon



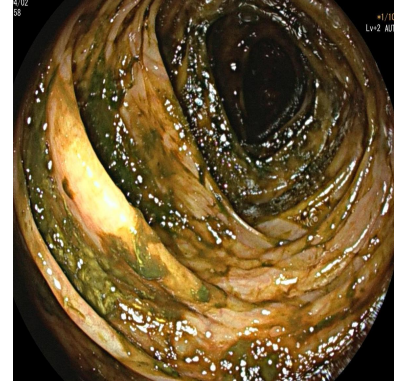

[2]Hepatic flexure



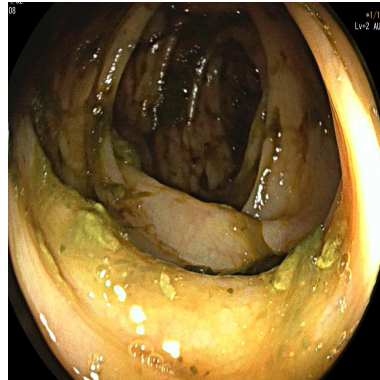

[3]Transverse Colon



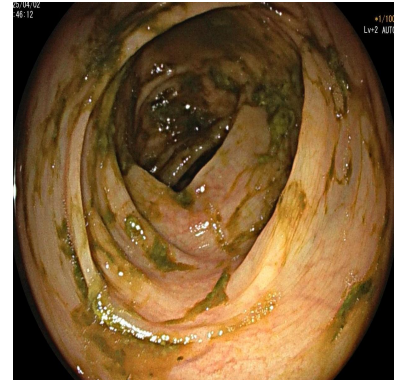

[4]Transverse Colon



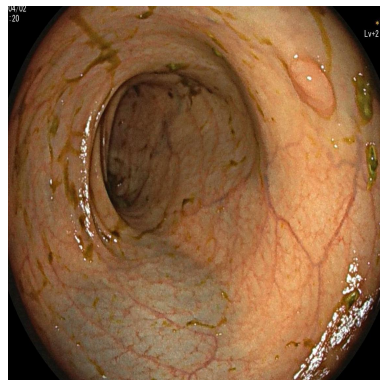

[5]Splenic flexure



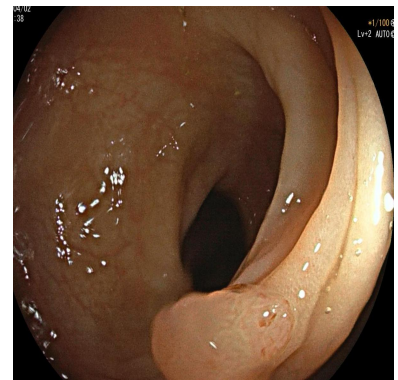

[6]Sigmoid Colon



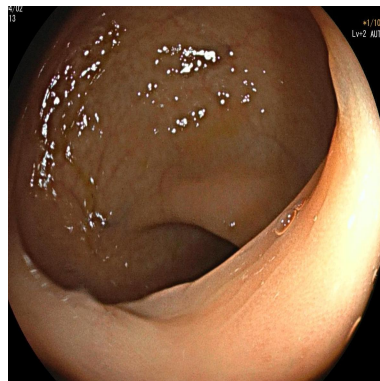

[7]Rectum

Signature

พว.อรรถพร ปฏิวงศ์ไพศาล

Reported by EndoCAPTURE