



โรงพยาบาลสูงเนิน

280 ถนน มิตรสัมพันธ์ ตำบล สูงเนิน
อำเภอสูงเนิน นครราชสีมา 30170

HN : 000035049

Name : นางบุญลัด ภายสิทธิ์

Age : 01-01-1972 (53 ปี)

Operation Date : 01-04-2568 14:02:47

Treatment Coverage :

AN :

Gender: Female

Location :

โครงการคัดกรองมะเร็งลำไส้

(Colonoscopy Screening)

Screening Report (Colonoscopy)

ENDOSCOPIST

พญ.สุราณี บุญธรรม

ASSISTANTS

N/A

ATTENDENT

PATIENT IN: 14:02:47

OPERATION TIME : 14:02:47 - 14:08:14 (5 Minutes)

WITHDRAWAL TIME : - 14:08:14 (848 Minutes)

INSERTION TIME : 14:02:47 - 00000000 (842 Minutes)

PLACE : Station02

ENDOSCOPE USED :

BRIEF HISTORY : fit+

INDICATION :

ANESTHESIA : N/A

MEDICATION : N/A

PRE-DIAGNOSTIC :

BOWEL PREPARATION : Good

TECHNIQUE : None

FINDINGS:

Anal canal: Normal

Rectum: Normal

Sigmoid Colon: Normal

Descending Colon: pedunculated polyp size 1 cm , 100 cm from AV

Splenic flexure: Normal

Transverse Colon: Normal

Hepatic flexure: Normal

Ascending Colon: Normal

Appendiceal Orifice: Normal

Cecum: Normal

Terminal ileum: Normal

POST-DIAGNOSTIC

K635 Colonic polyp

PROCEDURE

4542 Polypectomy

COMPLICATION : None Complication

ESTIMATED BLOOD LOSS : N/A

BLOOD TRANSFUSION : N/A

PLAN : N/A



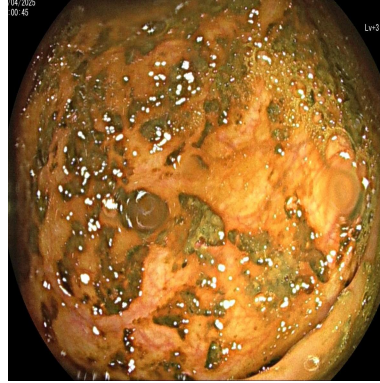

[1]Cecum



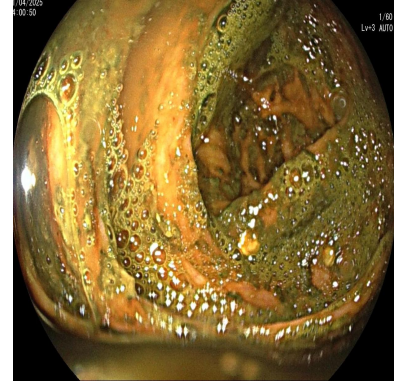

[2]Ascending Colon



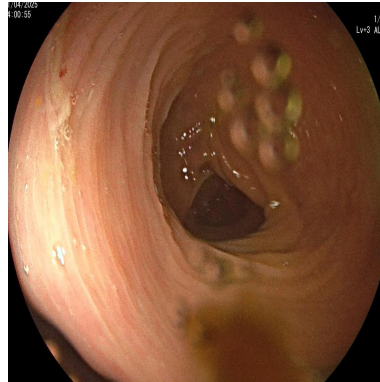

[3]Transverse Colon



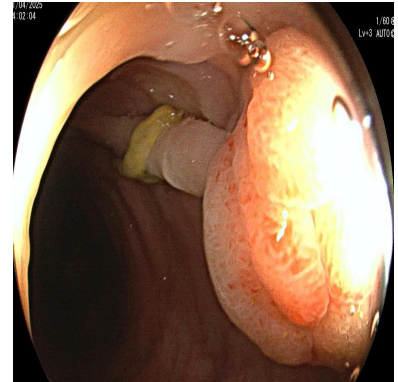

[4]Descending Colon



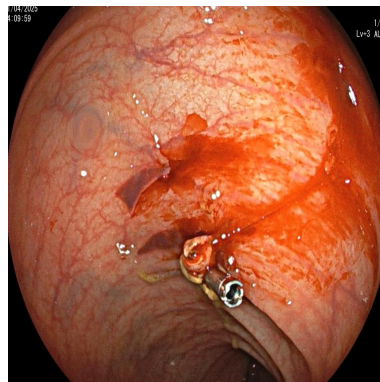

[5]Descending Colon



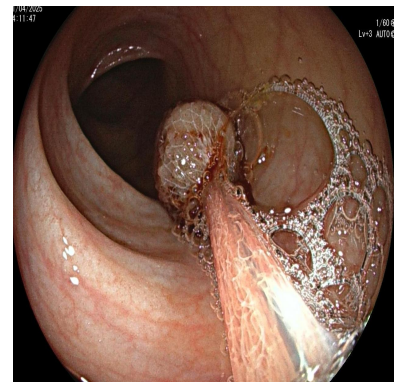

[6]Sigmoid Colon



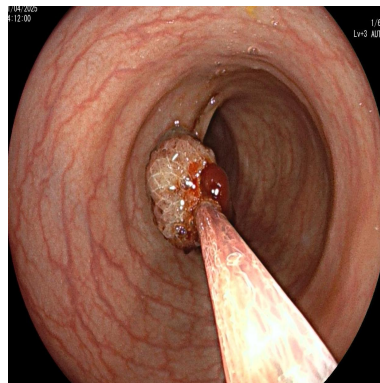

[7]Rectum



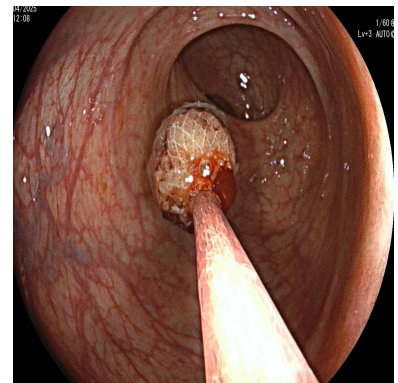

[8]Anal canal

Signature

พญ.สุราณี บุญธรรม

Reported by EndoCAPTURE