



โรงพยาบาลสูงเนิน

280 ถนน มิตรสัมพันธ์ ตำบล สูงเนิน
อำเภอสูงเนิน นครราชสีมา 30170

HN : 000035049

Name : นางบุษลัด ภายสิทธิ์
Age : 01-01-1972 (53 ปี)

AN :

Gender: Female
Location :

โครงการคัดกรองมะเร็งลำไส้
(Colonoscopy Screening)

Operation Date : 01-04-2568 14:02:47

Treatment Coverage :

Screening Report (Colonoscopy)

ENDOSCOPIST

พญ.สุรลีน บุษรรสม

ASSISTANTS

N/A

ATTENDENT

PATIENT IN: 14:02:47

OPERATION TIME : 14:02:47 - 14:08:14 (5 Minutes)

WITHDRAWAL TIME : - 14:08:14 (848 Minutes)

INSERTION TIME : 14:02:47 - 00000000 (842 Minutes)

PLACE : Station02

ENDOSCOPE USED :

BRIEF HISTORY : fit+

INDICATION :

ANESTHESIA : N/A

MEDICATION : N/A

PRE-DIAGNOSTIC :

BOWEL PREPARATION : Good

TECHNIQUE : None

FINDINGS:

Anal canal: Normal

Rectum: Normal

Sigmoid Colon: Normal

Descending Colon: pedunculated polyp size 1 cm , 100 cm from AV

Splenic flexure: Normal

Transverse Colon: Normal

Hepatic flexure: Normal

Ascending Colon: Normal

Appendiceal Orifice: Normal

Cecum: Normal

Terminal ileum: Normal

POST-DIAGNOSTIC

K635 Colonic polyp

PROCEDURE

4542 Polypectomy

COMPLICATION : None Complication

ESTIMATED BLOOD LOSS : N/A

BLOOD TRANSFUSION : N/A

PLAN : N/A

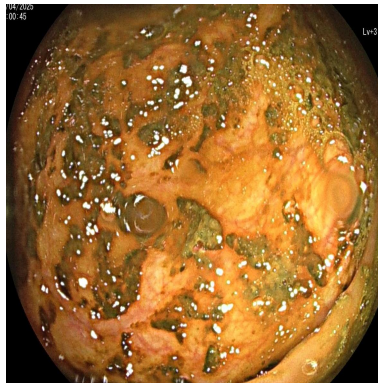

[1]Cecum

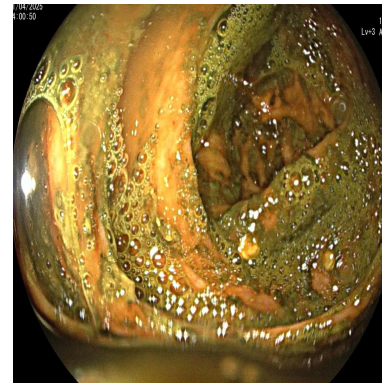

[2]Ascending Colon

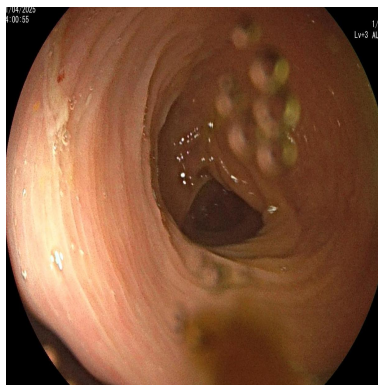

[3]Transverse Colon

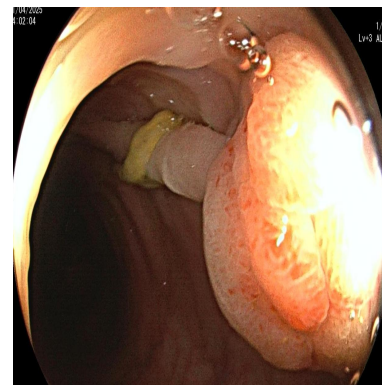

[4]Descending Colon

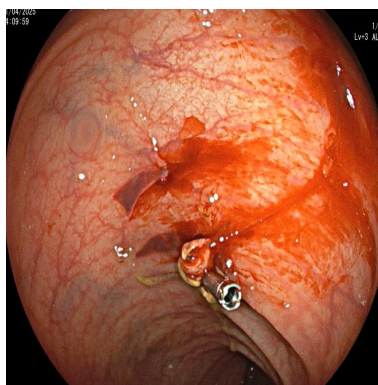

[5]Descending Colon

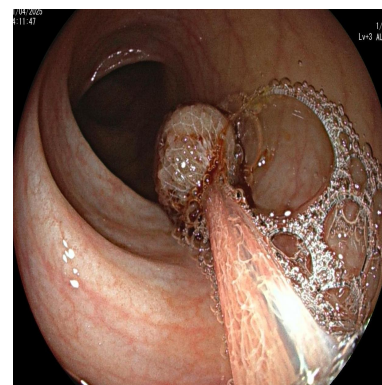

[6]Sigmoid Colon

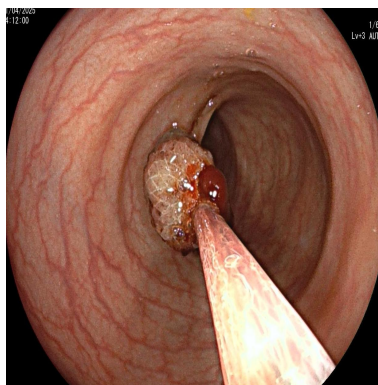

[7]Rectum

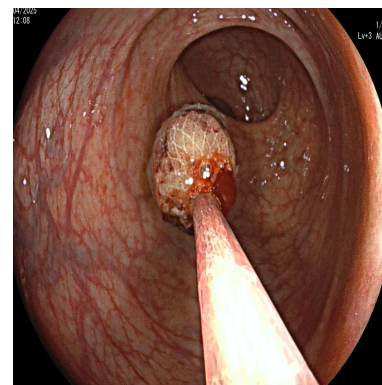

[8]Anal canal

Signature

พญ.สุรลีน บุษรรสม

Reported by EndoCAPTURE