



PATIENT NAME : นายทดสอบ test
GENDER : Male Age : 40 ปี
DATE OF PROCEDURE : 14-12-2023
ENDOSCOPIST : แพทย์ทดสอบ ระบบ
CONSULTANT : N/A
NURSE, ASSIST : N/A

HN : 00005 Ward :-
RIGHT TO TREATMENT :
ANESTHESIST : N/A

OPERATION TIME : 16:59:29 - 16:59:45 (00:00:16)

ENDOSCOPE USED :

PLACE : Scope 1

ANESTHESIA : N/A

MEDICATION : N/A

GASTRIC CONTENT : Clear

FINDINGS:

Oropharynx : Normal
Esophagus : Normal
EG Junction : Normal
Cardia : Normal
Fundus : Normal
Body : Normal
Incisura : Normal
Antrum : Normal
Pylorus : Normal
Duodenal Bulb : Normal
2nd part Duo. : Normal

POST-DIAGNOSTIC :

Normal

PROCEDURE (ICD-9) :

N/A

RAPID UREASE TEST : Not done

SPECIMEN : N/A

COMPLICATION : No immediate complication

Comment : N/A



[1]



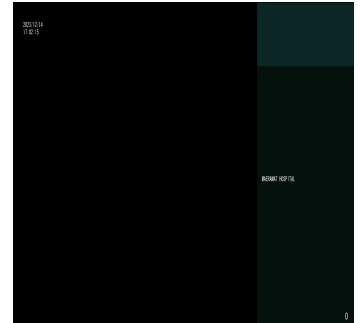

[2]



[3]



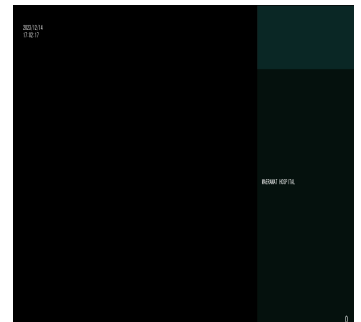

[4]



[5]



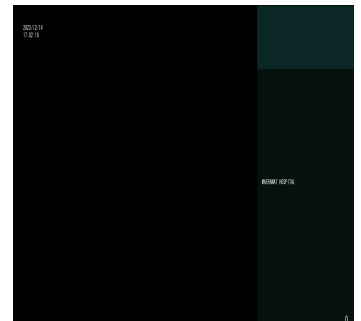

[6]



[7]



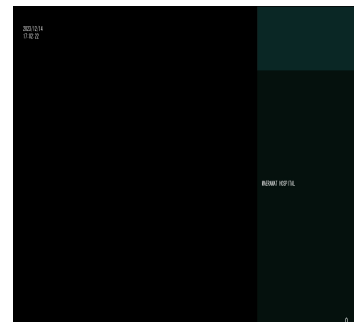

[8]



PATIENT NAME :นายทดสอบ test
GENDER : Male Age : 40 ปี
DATE OF PROCEDURE : 14-12-2023
ENDOSCOPIST : แพทย์ทดสอบ ระบบ
CONSULTANT : N/A
NURSE, ASSIST : N/A

HN : 00005 Ward :-
RIGHT TO TREATMENT :
ANESTHESIST : N/A



[9]



[10]



[11]



[12]



[13]



[14]



[15]



[16]



[17]