



โรงพยาบาลสูงเนิน

280 ถนน มิตรสัมพันธ์ ตำบล สูงเนิน
อำเภอสูงเนิน นครราชสีมา 30170

HN : 000050527

Name : นางสาวน เชิดสูงเนิน

Age : 01-01-1954 (71 ปี)

Operation Date : 02-04-2568 08:56:53

Treatment Coverage :

AN :

Gender: Female

Location :

โครงการคัดกรองมะเร็งลำไส้

(Colonoscopy Screening)

Screening Report (Colonoscopy)

ENDOSCOPIST

นพ.กฤษฎาญ์ วีระเสถียร

ASSISTANTS

N/A

ATTENDENT

PATIENT IN: 08:56:53

OPERATION TIME : 08:56:53 - 09:06:35 (9 Minutes)

WITHDRAWAL TIME : - 09:06:35 (546 Minutes)

INSERTION TIME : 08:56:53 - 00000000 (536 Minutes)

PLACE :

ENDOSCOPE USED :

BRIEF HISTORY : FOT+

INDICATION : CRC screening

ANESTHESIA : IV sedation

MEDICATION : N/A

PRE-DIAGNOSTIC :

BOWEL PREPARATION : Excellent

TECHNIQUE : None

FINDINGS:

Anal canal:	hemorrhoid
Rectum:	Normal
Sigmoid Colon:	Normal
Descending Colon:	Normal
Splenic flexure:	Normal
Transverse Colon:	Normal
Hepatic flexure:	Normal
Ascending Colon:	Normal
Appendiceal Orifice:	Normal
Cecum:	Normal
Terminal ileum:	Normal

POST-DIAGNOSTIC

1845 External hemorrhoids with complications

PROCEDURE

4523 Colonoscopy

COMPLICATION : None Complication

ESTIMATED BLOOD LOSS : N/A

BLOOD TRANSFUSION : N/A

PLAN : N/A



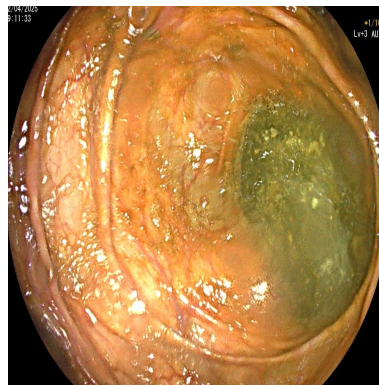

[1]



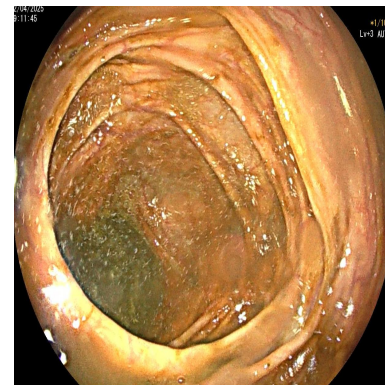

[2]



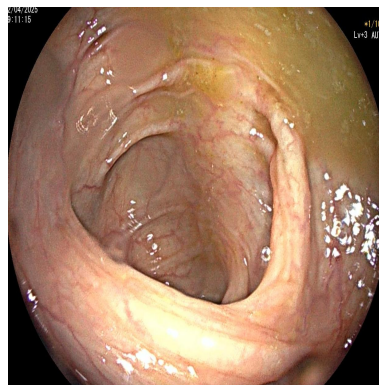

[3]



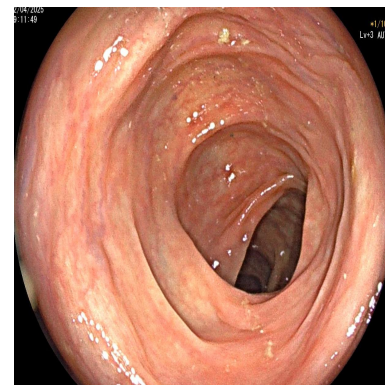

[4]



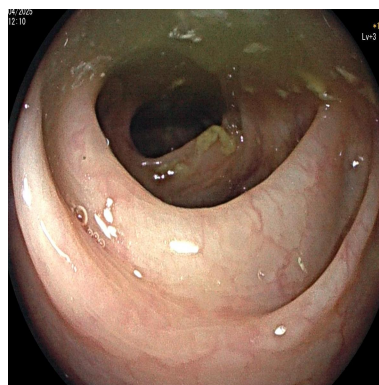

[5]



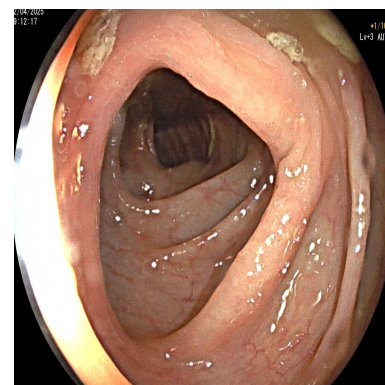

[6]



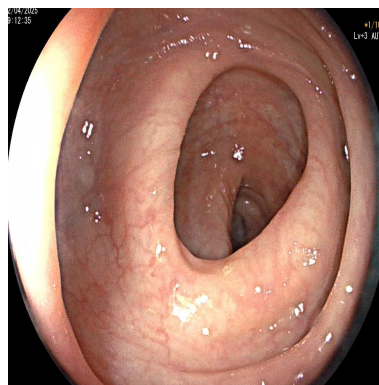

[7]

Signature

นพ.กฤษฎาญ์ วีระเสถียร

Reported by EndoCAPTURE