



โรงพยาบาลสุ่งเนิน

280 ถนน มิตรสัมพันธ์ ตำบล สูงเนิน  
อำเภอสูงเนิน นครราชสีมา 30170

HN : 000051402

Name : นายสนอง ม้วนสูงเนิน

Age : 01-01-1959 ( 66 ปี )

Operation Date : 01-04-2568 14:35:15

Treatment Coverage :

AN :

Gender: Male

Location :

โครงการคัดกรองมะเร็งลำไส้

(Colonoscopy Screening)

Screening Report (Colonoscopy)

ENDOSCOPIST

พญ.สุราณี บุญธรรม

ASSISTANTS

N/A

ATTENDENT

PATIENT IN: 14:35:15

OPERATION TIME : 14:35:15 - 14:51:01 ( 15 Minutes )

WITHDRAWAL TIME : - 14:51:01 (891 Minutes)

INSERTION TIME : 14:35:15 - 00000000 ( 875 Minutes )

PLACE : Station02

ENDOSCOPE USED :

BRIEF HISTORY : fit+

INDICATION :

ANESTHESIA : N/A

MEDICATION : N/A

PRE-DIAGNOSTIC :

BOWEL PREPARATION : Fair

TECHNIQUE : None

FINDINGS:

Anal canal: Normal

Rectum: Normal

Sigmoid Colon: 1 cm sigmoid polyp 15 cm from AV x 2 lesion S/P polypectomy

Descending Colon: Normal

Splenic flexure: Normal

Transverse Colon: Normal

Hepatic flexure: Normal

Ascending Colon: Normal

Appendiceal Orifice: Normal

Cecum: Normal

Terminal ileum: Normal

POST-DIAGNOSTIC

K635 Colonic polyp

PROCEDURE

4542 Polypectomy

COMPLICATION : None Complication

ESTIMATED BLOOD LOSS : N/A

BLOOD TRANSFUSION : N/A

PLAN : N/A



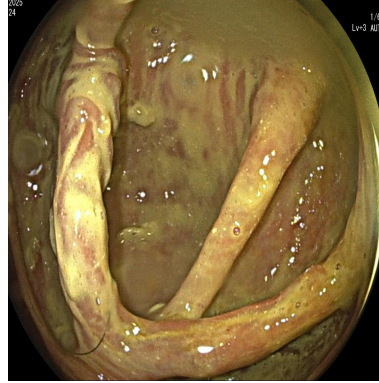

[1]Cecum



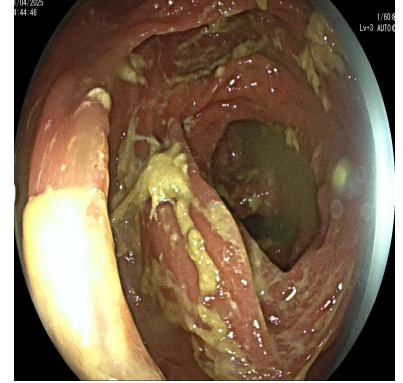

[2]Ascending Colon



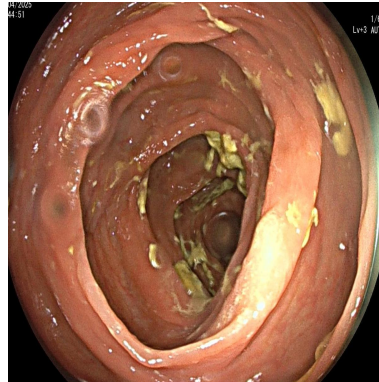

[3]Transverse Colon



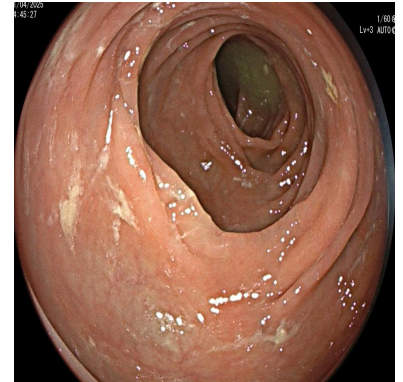

[4]Descending Colon



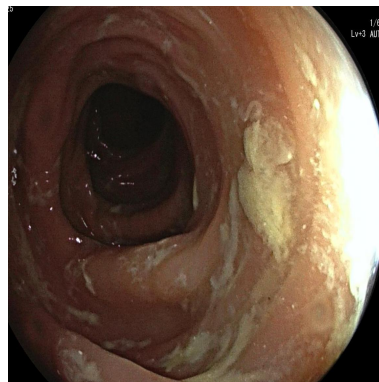

[5]Sigmoid Colon



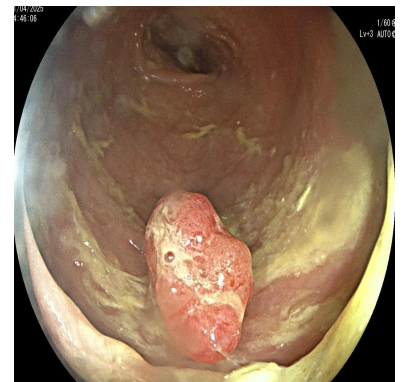

[6]Rectum



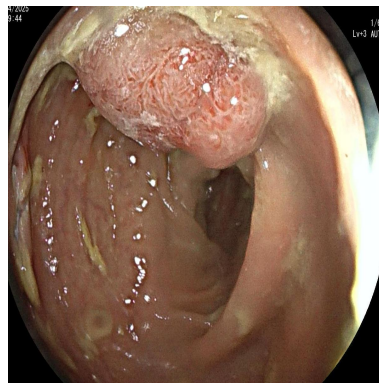

[7]Rectum



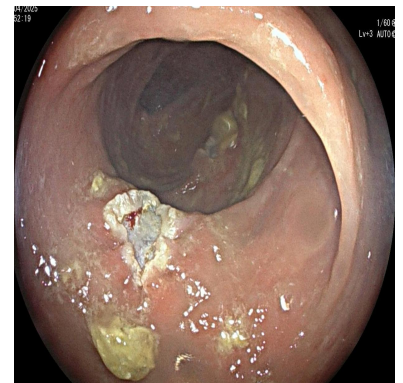

[8]Rectum

Signature \_\_\_\_\_ พญ.สุราณี บุญธรรม

Reported by EndoCAPTURE