



โรงพยาบาลสุ่งเนิน

280 ถนน มิตรสัมพันธ์ ตำบล สุ่งเนิน
อำเภอสุ่งเนิน นครราชสีมา 30170

HN : 000054904

Name : นายวีระ พรหมพันธุ์

Age : 01-01-1966 (59 ปี)

Operation Date : 02-04-2568 13:29:29

Treatment Coverage :

AN :

Gender: Male

Location :

โครงการคัดกรองมะเร็งลำไส้

(Colonoscopy Screening)

Screening Report (Colonoscopy)

ENDOSCOPIST

นพ.อรรถพร ปฏิวงศ์ไพศาล

ASSISTANTS

N/A

ATTENDENT

PATIENT IN: 13:29:29

OPERATION TIME : 13:29:29 - 13:48:46 (19
Minutes)

WITHDRAWAL TIME : - 13:48:46 (828 Minutes)

INSERTION TIME : 13:29:29 - 00000000 (809
Minutes)

PLACE : Station 1

ENDOSCOPE USED :

BRIEF HISTORY : FIT+

INDICATION : Fit Positive

ANESTHESIA : IV sedation

MEDICATION : N/A

PRE-DIAGNOSTIC :

BOWEL PREPARATION : Good

TECHNIQUE : None

FINDINGS:

Anal canal:

Normal

Rectum:

large pedunculated mass
at lower rectum

Sigmoid Colon:

Normal

Descending Colon:

Normal

Splenic flexure:

Normal

Transverse Colon:

Normal

Hepatic flexure:

Normal

Ascending Colon:

Normal

Appendiceal Orifice:

Normal

Cecum:

Normal

Terminal ileum:

Normal

POST-DIAGNOSTIC

K621 Rectal polyp

PROCEDURE

4523 Colonoscopy

4525 Biopsy

SPECIMEN : rectal mass 1 Bottle

COMPLICATION : No Immediate Complication

ESTIMATED BLOOD LOSS : N/A

BLOOD TRANSFUSION : N/A

PLAN : N/A



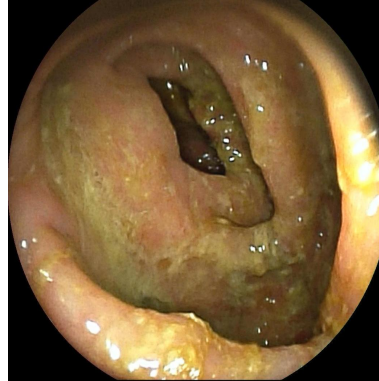

[1]Cecum



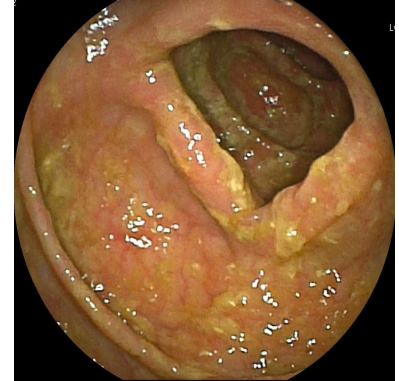

[2]Ascending Colon



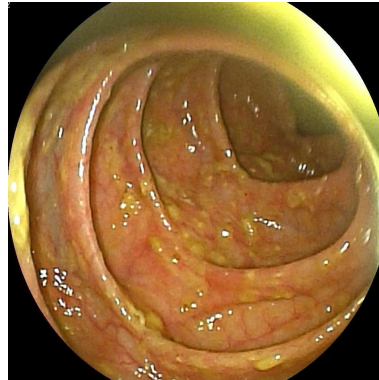

[3]Hepatic flexure



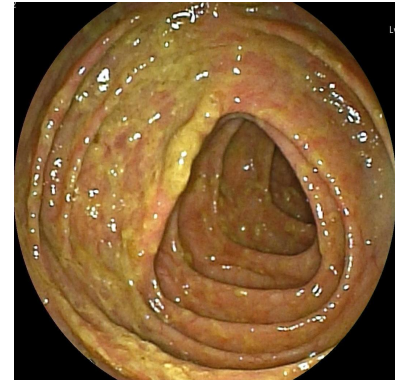

[4]Transverse Colon



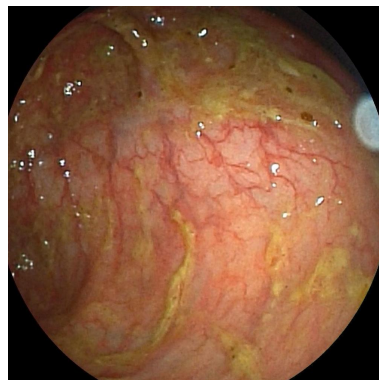

[5]Splenic flexure



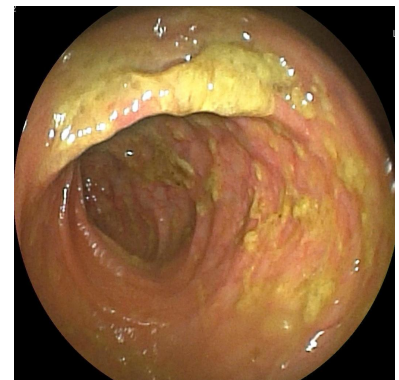

[6]Descending Colon



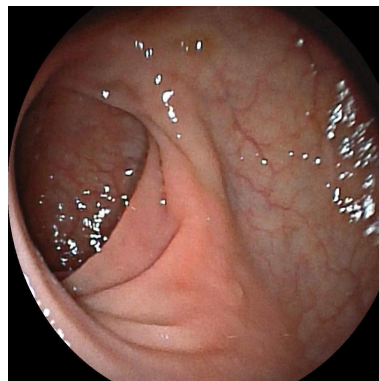

[7]Sigmoid Colon



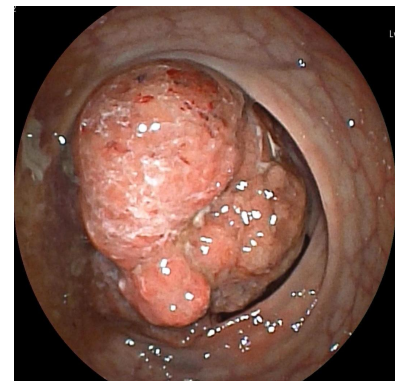

[8]Rectum

Signature

นพ.อรรถพร ปฏิวงศ์ไพศาล

Reported by EndoCAPTURE