



โรงพยาบาลสุ่งเนิน

280 ถนน มิตรสัมพันธ์ ตำบล สูงเนิน
อำเภอสูงเนิน นครราชสีมา 30170

HN : 000087948

Name : นายเสถียร ทาระนิ
Age : 01-01-1962 (63 ปี)

AN :

Gender: Male
Location :

โครงการคัดกรองมะเร็งลำไส้
(Colonoscopy Screening)

Operation Date : 02-04-2568 11:22:07
Treatment Coverage :

Screening Report (Colonoscopy)

ENDOSCOPIST

นพ.กฤษฎาญ์ วีระเสถียร

ASSISTANTS

N/A

ATTENDENT

PATIENT IN: 11:22:07

OPERATION TIME : 11:22:07 - 11:27:53 (5 Minutes)

WITHDRAWAL TIME : - 11:27:53 (687 Minutes)

INSERTION TIME : 11:22:07 - 00000000 (682 Minutes)

PLACE :

ENDOSCOPE USED :

BRIEF HISTORY : FOT +

INDICATION : Fit Positive

ANESTHESIA : N/A

MEDICATION : N/A

PRE-DIAGNOSTIC :

BOWEL PREPARATION : Excellent

TECHNIQUE : None

FINDINGS:

Anal canal:	Normal
Rectum:	Normal
Sigmoid Colon:	Normal
Descending Colon:	Normal
Splenic flexure:	Normal
Transverse Colon:	Normal
Hepatic flexure:	Normal
Ascending Colon:	Normal
Appendiceal Orifice:	Normal
Cecum:	Normal
Terminal ileum:	Normal

POST-DIAGNOSTIC

Normal Colonoscopy

PROCEDURE

4523 Colonoscopy

COMPLICATION : None Complication

ESTIMATED BLOOD LOSS : N/A

BLOOD TRANSFUSION : N/A

PLAN : N/A



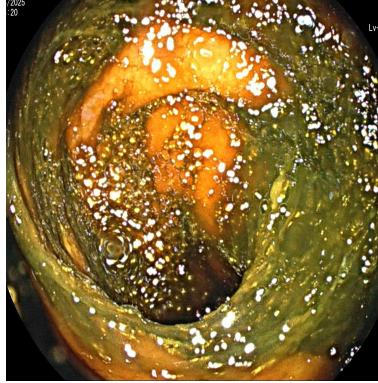

[1]



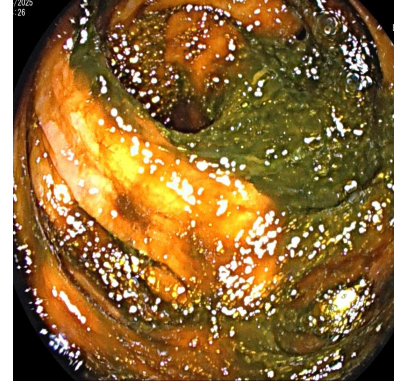

[2]



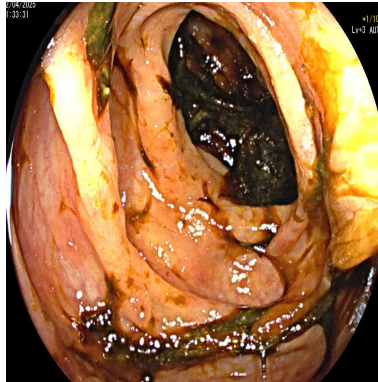

[3]



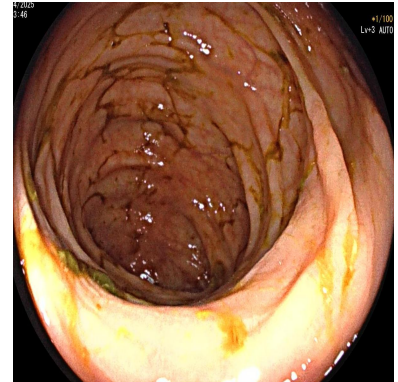

[4]



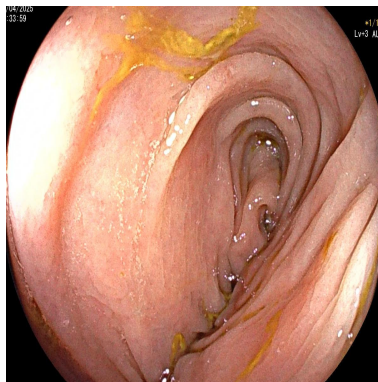

[5]



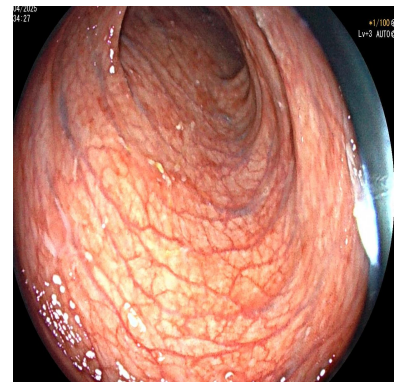

[6]



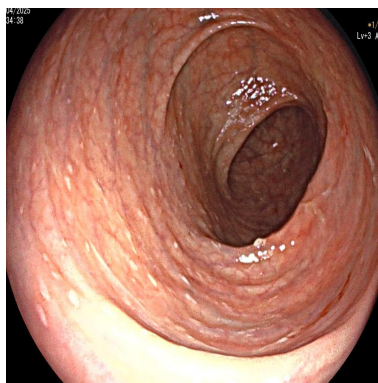

[7]



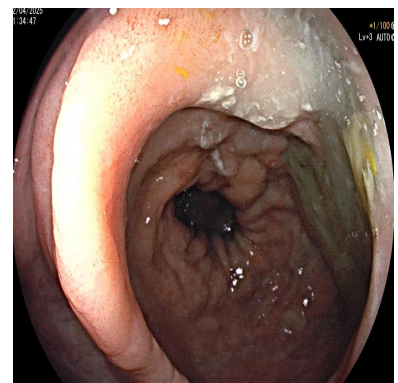

[8]

Signature

นพ.กฤษฎาญ์ วีระเสถียร

Reported by EndoCAPTURE