



โรงพยาบาลสุ่งเนิน

280 ถนน มิตรสัมพันธ์ ตำบล สูงเนิน
อำเภอสูงเนิน นครราชสีมา 30170

HN : 000095992

Name : นายไตรสิทธิ์ ลวดีศรีกุล

Age : 01-01-1973 (52 ปี)

Operation Date : 02-04-2568 11:08:38

Treatment Coverage :

AN :

Gender: Male

Location :

โครงการคัดกรองมะเร็งลำไส้

(Colonoscopy Screening)

Screening Report (Colonoscopy)

ENDOSCOPIST

พญ.สุราณี บุญธรรม

ASSISTANTS

N/A

ATTENDENT

PATIENT IN: 11:08:38

OPERATION TIME : 11:08:38 - 11:09:03 (0 Minutes)

WITHDRAWAL TIME : - 11:09:03 (669 Minutes)

INSERTION TIME : 11:08:38 - 00000000 (668 Minutes)

PLACE : Station02

ENDOSCOPE USED :

BRIEF HISTORY : fit+

INDICATION :

ANESTHESIA : N/A

MEDICATION : N/A

PRE-DIAGNOSTIC :

BOWEL PREPARATION : Good

TECHNIQUE : None

FINDINGS:

Anal canal: R/O mass at anal canal 20 % circumferential

Rectum: Normal

Sigmoid Colon: Normal

Descending Colon: Normal

Splenic flexure: Normal

Transverse Colon: Normal

Hepatic flexure: Normal

Ascending Colon: Normal

Appendiceal Orifice: Normal

Cecum: Normal

Terminal ileum: Normal

POST-DIAGNOSTIC

R/O CA anal canal

PROCEDURE

4525 Biopsy

COMPLICATION : None Complication

ESTIMATED BLOOD LOSS : N/A

BLOOD TRANSFUSION : N/A

PLAN : N/A



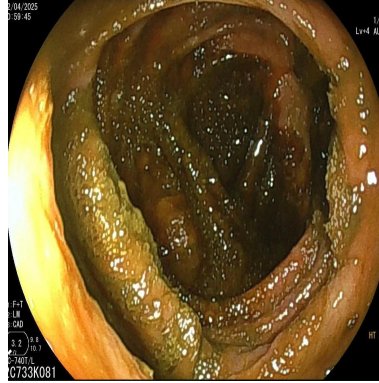

[1]Cecum



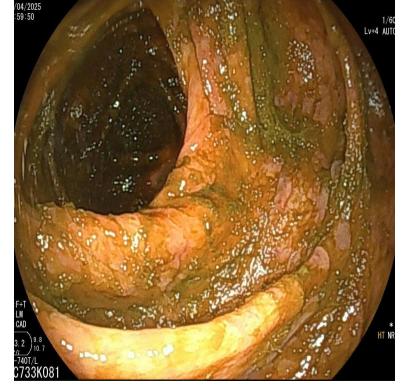

[2]Ascending Colon



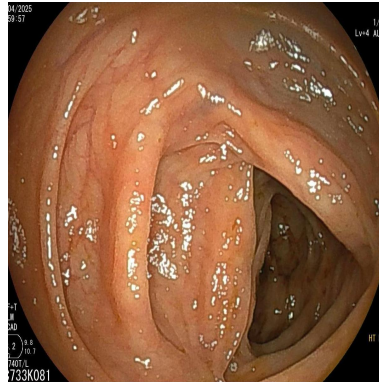

[3]Transverse Colon



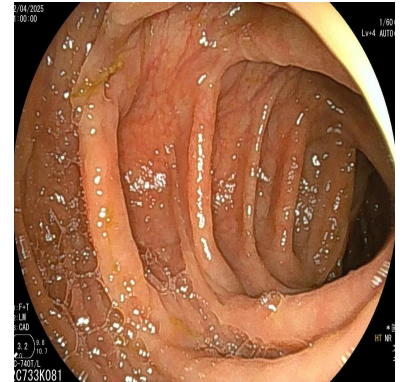

[4]Descending Colon



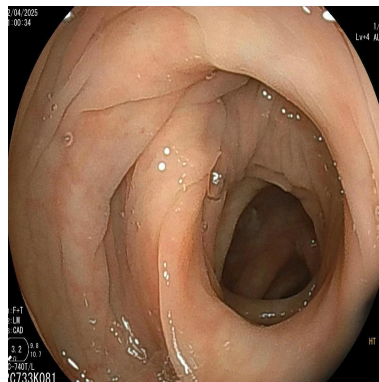

[5]Sigmoid Colon



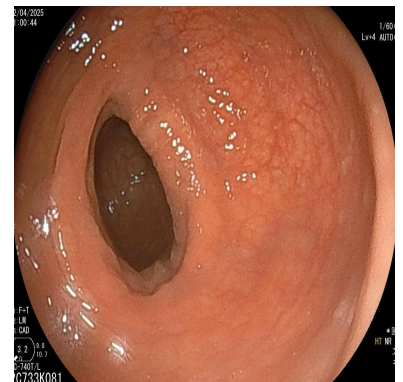

[6]Rectum



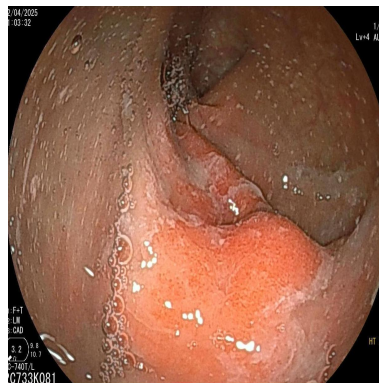

[7]Anal canal



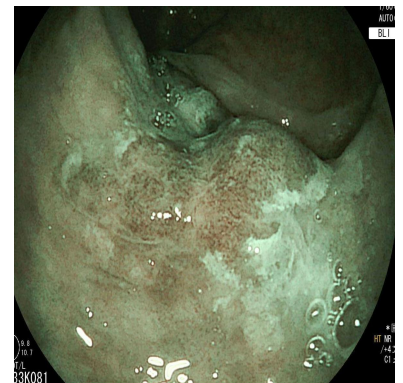

[8]Anal canal

Signature

พญ.สุราณี บุญธรรม

Reported by EndoCAPTURE