



โรงพยาบาลสุ่งเนิน

280 ถนน มิตรสัมพันธ์ ตำบล สุ่งเนิน
อำเภอสุ่งเนิน นครราชสีมา 30170

HN : 000113275

Name : นายสมพงษ์ ชมภู

Age : 01-01-1961 (64 ปี)

Operation Date : 01-04-2568 11:14:19

Treatment Coverage :

AN :

Gender: Male

Location :

โครงการคัดกรองมะเร็งลำไส้

(Colonoscopy Screening)

Screening Report (Colonoscopy)

ENDOSCOPIST

พญ.สุราณี บุญธรรม

ASSISTANTS

N/A

ATTENDENT

PATIENT IN: 11:14:19

OPERATION TIME : 11:14:19 - 11:26:46 (12 Minutes)

WITHDRAWAL TIME : - 11:26:46 (686 Minutes)

INSERTION TIME : 11:14:19 - 00000000 (674 Minutes)

PLACE : Station02

ENDOSCOPE USED :

BRIEF HISTORY : fit+

INDICATION :

ANESTHESIA : N/A

MEDICATION : N/A

PRE-DIAGNOSTIC :

BOWEL PREPARATION : Good

TECHNIQUE : None

FINDINGS:

Anal canal: 3 mm sessile polyp 5 cm from AV

Rectum: Normal

Sigmoid Colon: Normal

Descending Colon: Normal

Splenic flexure: Normal

Transverse Colon: Normal

Hepatic flexure: Normal

Ascending Colon: Normal

Appendiceal Orifice: Normal

Cecum: Normal

Terminal ileum: Normal

POST-DIAGNOSTIC

K635 Colonic polyp

PROCEDURE

4542 Polypectomy

COMPLICATION : None Complication

ESTIMATED BLOOD LOSS : N/A

BLOOD TRANSFUSION : N/A

PLAN : N/A



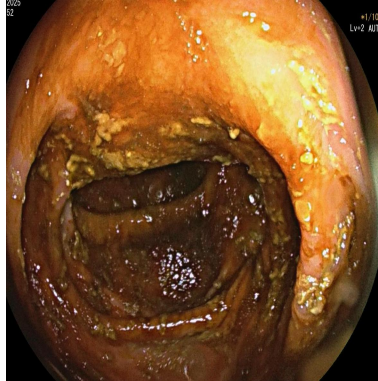

[1]Cecum



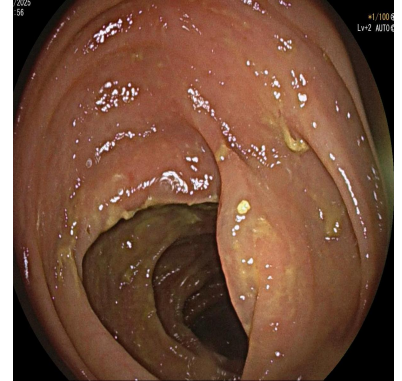

[2]Ascending Colon



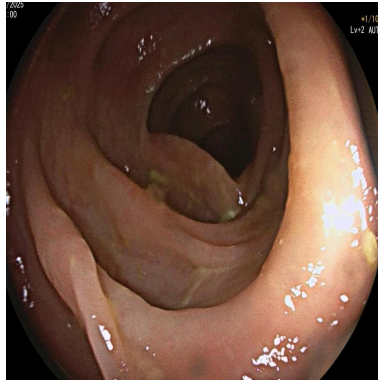

[3]Descending Colon



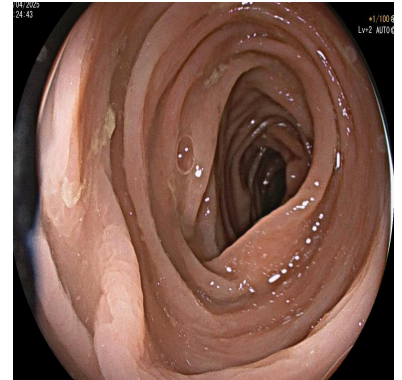

[4]Sigmoid Colon



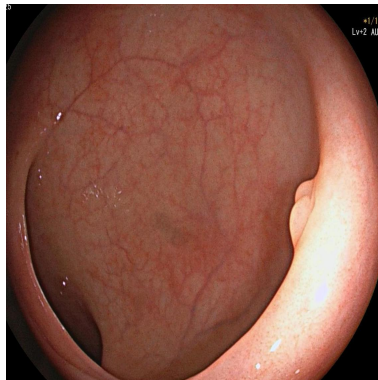

[5]Anal canal



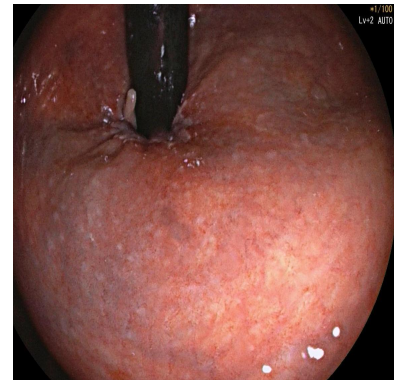

[6]Anal canal

Signature

พญ.สุราณี บุญธรรม

Reported by EndoCAPTURE