



โรงพยาบาลสูงเนิน

280 ถนน มิตรสัมพันธ์ ตำบล สูงเนิน  
อำเภอสูงเนิน นครราชสีมา 30170

HN : 000120071

Name : นางนิต บำรุงพา  
Age : 01-01-1959 ( 66 ปี )

AN :

Gender: Female  
Location :

โครงการคัดกรองมะเร็งลำไส้

(Colonoscopy Screening)

Operation Date : 01-04-2568 10:31:50

Treatment Coverage :

Screening Report (Colonoscopy)

#### ENDOSCOPIST

นพ.กฤษฎาญ์ วีระเสถียร

#### ASSISTANTS

N/A

#### ATTENDENT

PATIENT IN: 10:31:50

OPERATION TIME : 10:31:50 - 10:38:37 ( 6 Minutes )

WITHDRAWAL TIME : - 10:38:37 (638 Minutes)

INSERTION TIME : 10:31:50 - 00000000 ( 631 Minutes )

PLACE :

ENDOSCOPE USED :

BRIEF HISTORY : FOT+

INDICATION : CRC screening

ANESTHESIA : IV sedation

MEDICATION : N/A

PRE-DIAGNOSTIC :

BOWEL PREPARATION : Excellent

TECHNIQUE : None

#### FINDINGS:

|                      |        |
|----------------------|--------|
| Anal canal:          | Normal |
| Rectum:              | Normal |
| Sigmoid Colon:       | Normal |
| Descending Colon:    | Normal |
| Splenic flexure:     | Normal |
| Transverse Colon:    | Normal |
| Hepatic flexure:     | Normal |
| Ascending Colon:     | Normal |
| Appendiceal Orifice: | Normal |
| Cecum:               | Normal |
| Terminal ileum:      | Normal |

#### POST-DIAGNOSTIC

Normal Colonoscopy

#### PROCEDURE

4523 Colonoscopy

COMPLICATION : None Complication

ESTIMATED BLOOD LOSS : N/A

BLOOD TRANSFUSION : N/A

PLAN : N/A



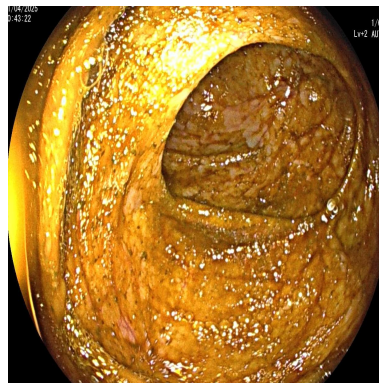

[1]



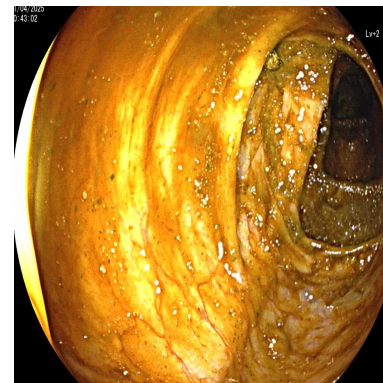

[2]



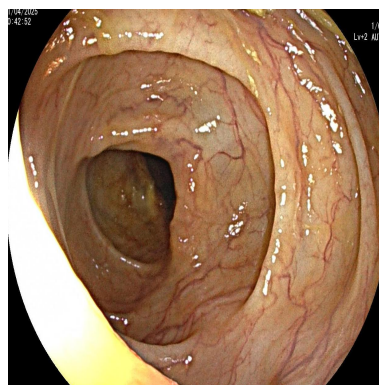

[3]



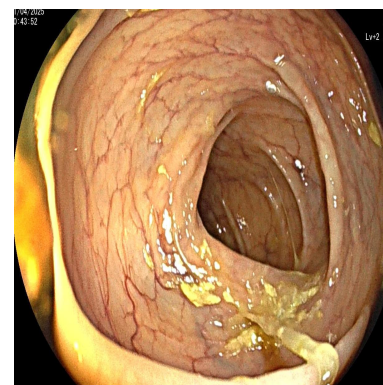

[4]



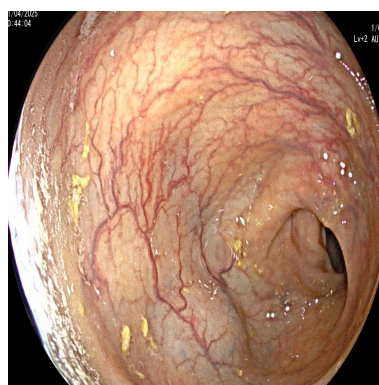

[5]



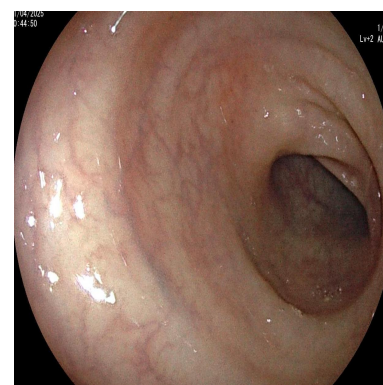

[6]



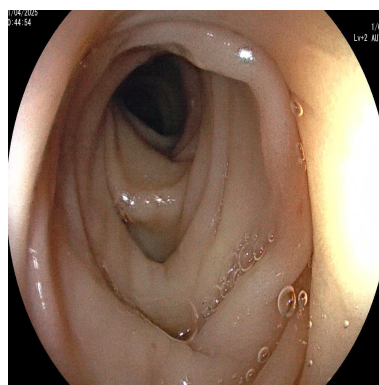

[7]



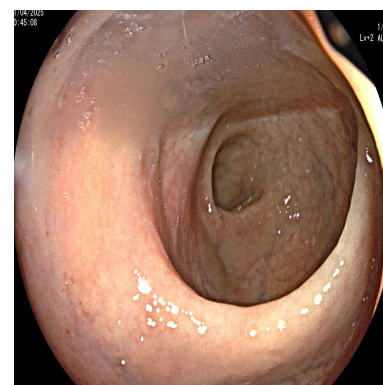

[8]

Signature \_\_\_\_\_ นพ.กฤษฎาญ์ วีระเสถียร

Reported by EndoCAPTURE