



โรงพยาบาลสุ่งเนิน

280 ถนน มิตรสัมพันธ์ ตำบล สูงเนิน  
อำเภอสูงเนิน นครราชสีมา 30170

HN : 000169429

Name : นายสุเทพ กระจำเนตร

Age : 01-01-1960 ( 65 ปี )

Operation Date : 01-04-2568 14:04:11

Treatment Coverage :

AN :

Gender: Male

Location :

โครงการคัดกรองมะเร็งลำไส้

(Colonoscopy Screening)

Screening Report (Colonoscopy)

#### ENDOSCOPIST

นพ.กฤษฎาญ์ วีระเสถียร

#### ASSISTANTS

N/A

#### ATTENDENT

PATIENT IN: 14:04:11

OPERATION TIME : 14:04:11 - 14:12:28 ( 8 Minutes )

WITHDRAWAL TIME : - 14:12:28 (852 Minutes)

INSERTION TIME : 14:04:11 - 00000000 ( 844 Minutes )

PLACE :

ENDOSCOPE USED :

BRIEF HISTORY : FOT+

INDICATION : CRC screening

ANESTHESIA : IV sedation

MEDICATION : N/A

PRE-DIAGNOSTIC :

BOWEL PREPARATION : Good

TECHNIQUE : None

FINDINGS:

|                      |        |
|----------------------|--------|
| Anal canal:          | Normal |
| Rectum:              | Normal |
| Sigmoid Colon:       | Normal |
| Descending Colon:    | Normal |
| Splenic flexure:     | Normal |
| Transverse Colon:    | Normal |
| Hepatic flexure:     | Normal |
| Ascending Colon:     | Normal |
| Appendiceal Orifice: | Normal |
| Cecum:               | Normal |
| Terminal ileum:      | Normal |

POST-DIAGNOSTIC

Normal Colonoscopy

PROCEDURE

4523 Colonoscopy

COMPLICATION : None Complication

ESTIMATED BLOOD LOSS : N/A

BLOOD TRANSFUSION : N/A

PLAN : N/A



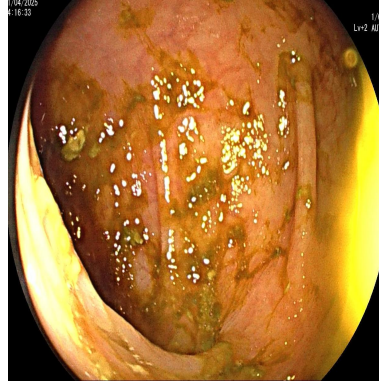

[1]



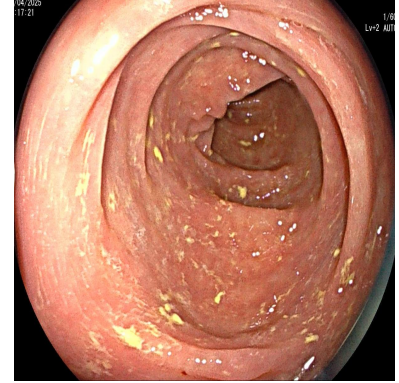

[2]



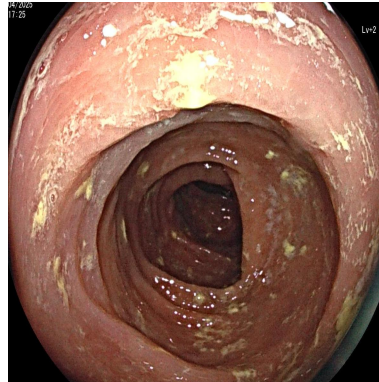

[3]



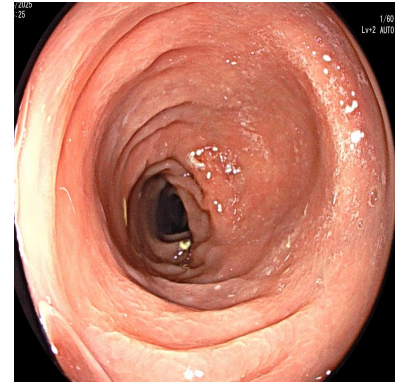

[4]



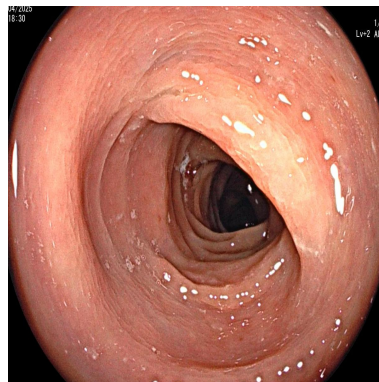

[5]



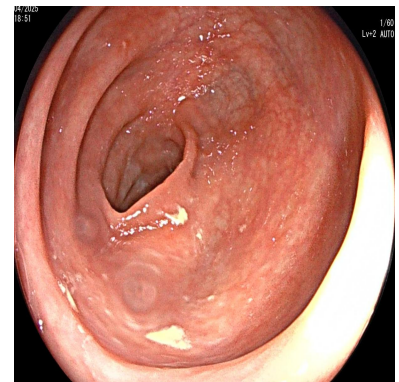

[6]



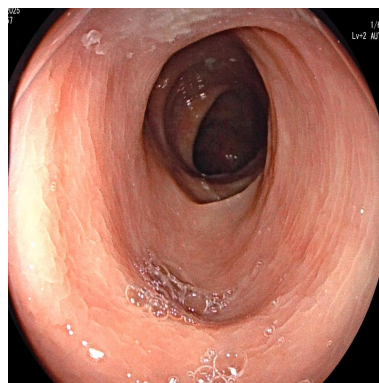

[7]



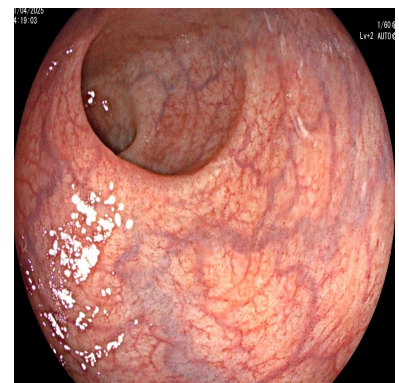

[8]

Signature \_\_\_\_\_ นพ.กฤษฎาญ์ วีระเสถียร

Reported by EndoCAPTURE