



โรงพยาบาลสูงเนิน

280 ถนน มิตรสัมพันธ์ ตำบล สูงเนิน
อำเภอสูงเนิน นครราชสีมา 30170

HN : 000180806

Name : น.ส.ลุน นิลคำอ่อน

Age : 01-01-1971 (54 ปี)

Operation Date : 02-04-2568 11:07:52

Treatment Coverage :

AN :

Gender: Female

Location :

โครงการคัดกรองมะเร็งลำไส้

(Colonoscopy Screening)

Screening Report (Colonoscopy)

ENDOSCOPIST

นพ.อรรถพร ปฏิจวงศไพศาล

ASSISTANTS

N/A

ATTENDENT

PATIENT IN: 11:07:52

OPERATION TIME : 11:07:52 - 11:22:02 (14 Minutes)

WITHDRAWAL TIME : - 11:22:02 (682 Minutes)

INSERTION TIME : 11:07:52 - 00000000 (667 Minutes)

PLACE : Station 1

ENDOSCOPE USED :

BRIEF HISTORY : FIT+

INDICATION : Fit Positive

ANESTHESIA : IV sedation

MEDICATION : N/A

PRE-DIAGNOSTIC :

BOWEL PREPARATION : Excellent

TECHNIQUE : None

FINDINGS:

Anal canal: Normal

Rectum: Normal

Sigmoid Colon: small sessile polyp at 30 cm

Descending Colon: N/A

Splenic flexure: N/A

Transverse Colon: N/A

Hepatic flexure: N/A

Ascending Colon: N/A

Appendiceal Orifice: N/A

Cecum: N/A

Terminal ileum: N/A

incomplete due to redundant sigmoid form old scar

POST-DIAGNOSTIC

K635 Colonic polyp

PROCEDURE

4523 Colonoscopy

4542 Polypectomy

SPECIMEN : colonic polyp 1 Bottle

COMPLICATION : No Immediate Complication

ESTIMATED BLOOD LOSS : N/A

BLOOD TRANSFUSION : N/A

PLAN : N/A



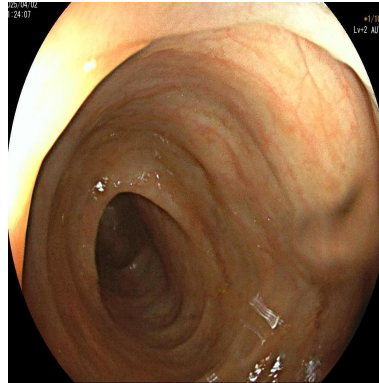

[1]Sigmoid Colon



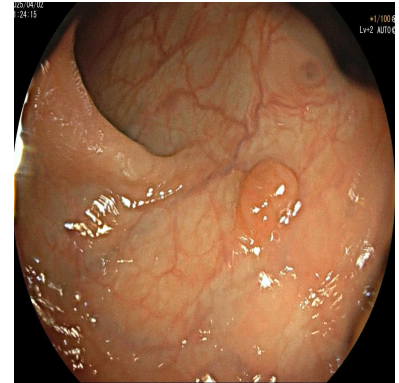

[2]Sigmoid Colon



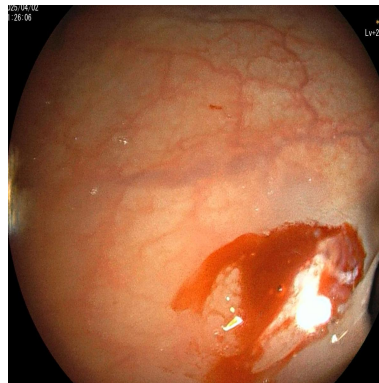

[3]Sigmoid Colon



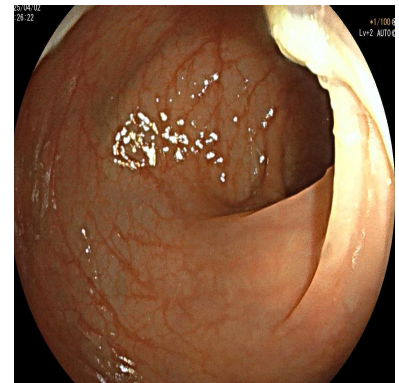

[4]Sigmoid Colon



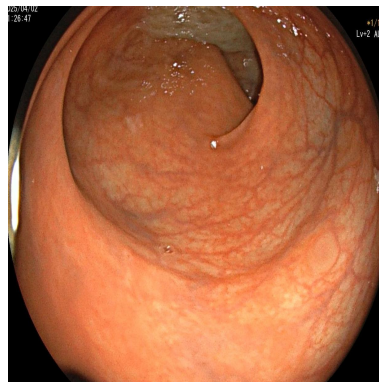

[5]Rectum

Signature _____ นพ.อรรถพร ปฏิจวงศไพศาล

Reported by EndoCAPTURE