



โรงพยาบาลสูงเนิน

280 ถนน มิตรสัมพันธ์ ตำบล สูงเนิน  
อำเภอสูงเนิน นครราชสีมา 30170

HN : 000238802

Name : นางดอกไม้ เหมี่ยมสูงเนิน

Age : 01-01-1958 ( 67 ปี )

Operation Date : 02-04-2568 11:54:11

Treatment Coverage :

AN :

Gender: Female

Location :

โครงการคัดกรองมะเร็งลำไส้

(Colonoscopy Screening)

Screening Report (Colonoscopy)

#### ENDOSCOPIST

นพ.อรรถพร ปฏิวงศ์ไพศาล

#### ASSISTANTS

N/A

#### ATTENDENT

PATIENT IN: 11:54:11

OPERATION TIME : 11:54:11 - 12:10:09 ( 15 Minutes )

WITHDRAWAL TIME : - 12:10:09 (730 Minutes)

INSERTION TIME : 11:54:11 - 00000000 ( 714 Minutes )

PLACE : Station 1

ENDOSCOPE USED :

BRIEF HISTORY : FIT+

INDICATION : Fit Positive

ANESTHESIA : IV sedation

MEDICATION : N/A

PRE-DIAGNOSTIC :

BOWEL PREPARATION : Excellent

TECHNIQUE : None

#### FINDINGS:

Anal canal:

Normal

Rectum:

Normal

Sigmoid Colon:

small sessile polyp at 30 cm

Descending Colon:

Normal

Splenic flexure:

Normal

Transverse Colon:

Normal

Hepatic flexure:

Normal

Ascending Colon:

Normal

Appendiceal Orifice:

Normal

Cecum:

Normal

Terminal ileum:

Normal

#### POST-DIAGNOSTIC

K635 Colonic polyp

#### PROCEDURE

4523 Colonoscopy

4542 Polypectomy

SPECIMEN : polyp 1 Bottle

COMPLICATION : No Immediate Complication

ESTIMATED BLOOD LOSS : N/A

BLOOD TRANSFUSION : N/A

PLAN : N/A



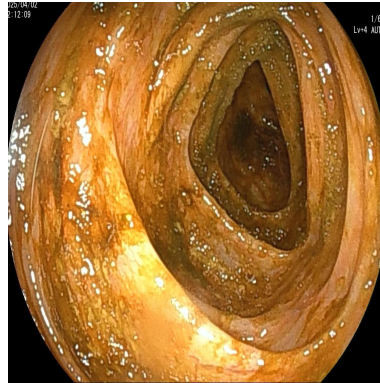

[1]Cecum



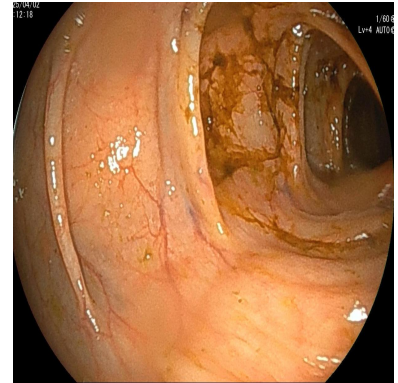

[2]Ascending Colon



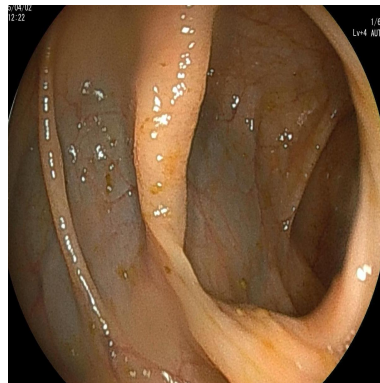

[3]Hepatic flexure



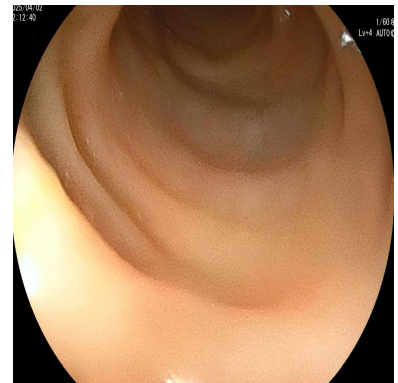

[4]Transverse Colon



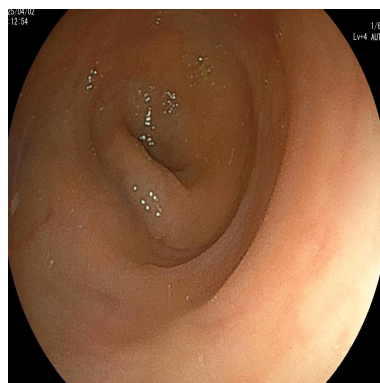

[5]Descending Colon



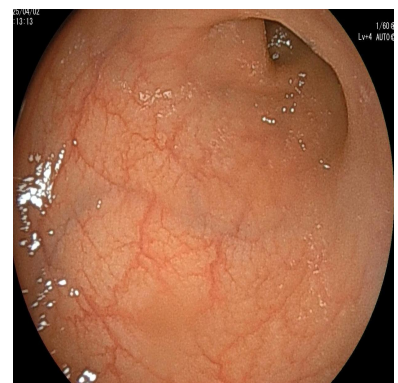

[6]Sigmoid Colon



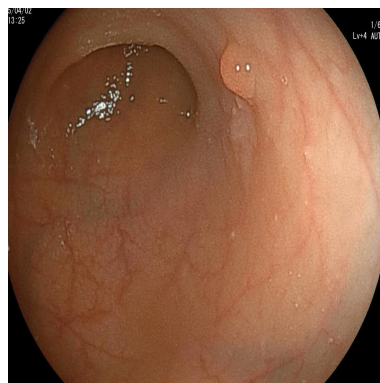

[7]Sigmoid Colon



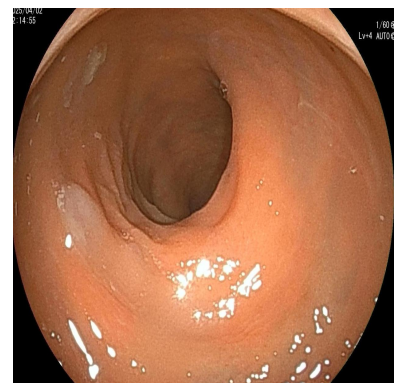

[8]Rectum

Signature

นพ.อรรถพร ปฏิวงศ์ไพศาล

Reported by EndoCAPTURE