



โรงพยาบาลเมดิคาเฮลท์แคร์

989/17 ถนนนวลจันทร์ แขวงนวลจันทร์ เขตบึงกุ่ม กรุงเทพมหานคร 10230

HN : 08-TEST

Name : นางแปด ส่องกล้อง

Gender : หญิง

Age : 55 ปี

Operation Date : 24-06-2568 (08:05:00)

โครงการคัดกรองมะเร็งลำไส้ (Colonoscopy Screening)

Screening Report (Colonoscopy)

ENDOSCOPIST

ASSISTANTS

ATTENDENT

PROF.MEDICA HEALTHCARE N/A

PATIENT IN: 08:00:00

OPERATION TIME : 08:05:00 - 08:30:00 (25 Minutes)

WITHDRAWAL TIME : 08:20:00 - 08:30:00 (10 Minutes)

INSERTION TIME : 08:05:00 - 08:20:00 (15 Minutes)

PLACE :

ENDOSCOPE USED : medica SN 00000 [medica]

BRIEF HISTORY : Abdominal pain

INDICATION : Abdominal pain

ANESTHESIA : IV sedation

MEDICATION : Dormicum 25 mg.
Propofol

PRE-DIAGNOSTIC : Diverticulum

Boston Bowel Prep Score : B (SUCCESS)

BOWEL PREPARATION : None

TECHNIQUE : None

FINDINGS:

Anal canal:	Normal
Rectum:	Normal
Sigmoid Colon:	Normal
Descending Colon:	Normal
Splenic flexure:	Normal
Transverse Colon:	Normal
Hepatic flexure:	Normal
Ascending Colon:	Normal
Appendiceal Orifice:	Normal
Cecum:	Normal
Terminal ileum:	Normal

POST-DIAGNOSTIC

K573 Diverticulitis/Diverticulosis/Diverticulum

PROCEDURE

4525 Biopsy

4542 Polypectomy

COMPLICATION : None Complication

ESTIMATED BLOOD LOSS : N/A

BLOOD TRANSFUSION : N/A

PLAN : N/A



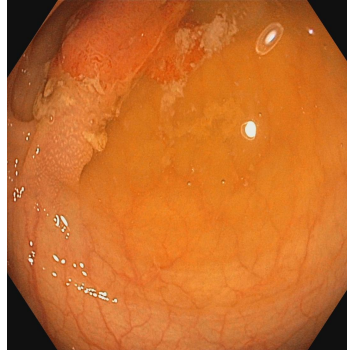

[1]01-TEST



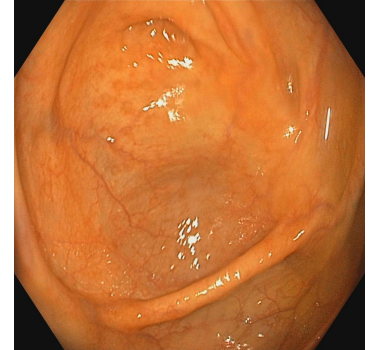

[2]Cecum



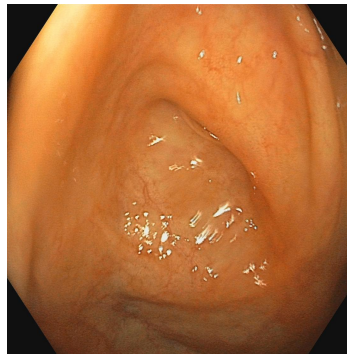

[3]02-TEST



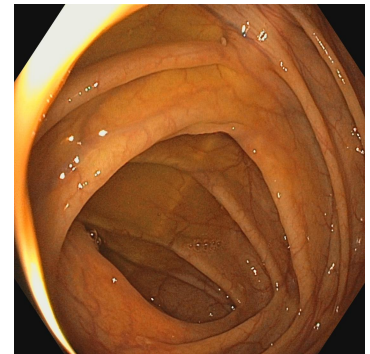

[4]Ascending Colon



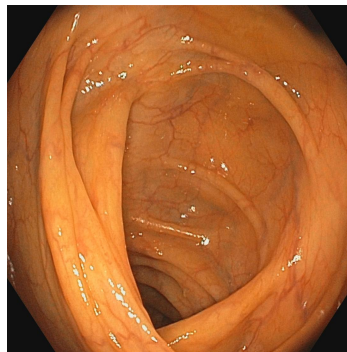

[5]Transverse Colon



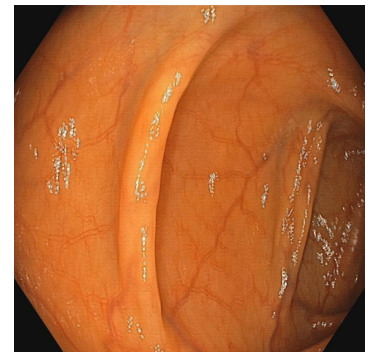

[6]Cecum



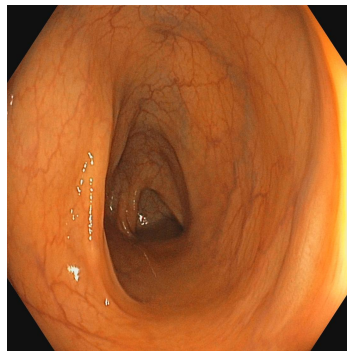

[7]Transverse Colon



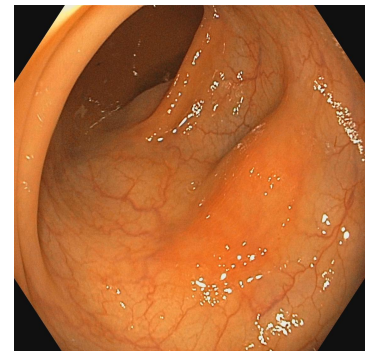

[8]Descending Colon

Signature

PROF.MEDICA HEALTHCARE

Reported by EndoCAPTURE



โรงพยาบาลเมดิคาเฮลท์แคร์

989/17 ถนนนวลจันทร์ แขวงนวลจันทร์ เขตบึงกุ่ม กรุงเทพมหานคร 10230

HN : 08-TEST

Name : นางแปด ส่องกล้อง

Gender : หญิง

Age : 55 ปี

Operation Date : 24-06-2568 (08:05:00)

โครงการคัดกรองมะเร็งลำไส้ (Colonoscopy Screening)

Screening Report (Colonoscopy)



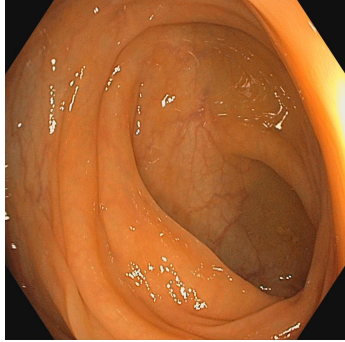

[9] Descending Colon



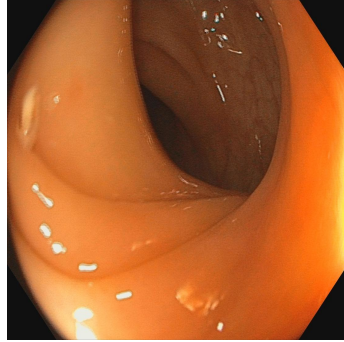

[10] Rectum



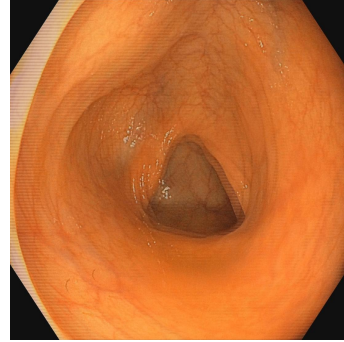

[11]

Signature

PROF.MEDICA HEALTHCARE

Reported by EndoCAPTURE