



Medica Healthcare

989/17 ถนนวชิรธร แขวงวชิรธร
เขตบึงกุ่ม กทม. 10230

HN :001-TEST

Name : นายหนึ่ง ส่องกล้อง
Age : 01-01-1973 (52 ปี)

Operation Date : 20-02-2568 08:46:09

Treatment Coverage :

AN :

Gender: Male

Location :

Equipment : GIF-EZ1500

หน่วยส่องกล้องทางเดินอาหาร
(Digestive Endoscopy Department)
Digestive Endoscopy Report (EGD)

ENDOSCOPIST

แพทย์นัดหมาย -

ASSISTANTS

N/A

ATTENDENT

PATIENT IN: 08:46:09

OPERATION TIME : 08:46:09 - 09:00:09 (14
Minutes)

PLACE : -

ENDOSCOPE USED : GIF-EZ1500-GI13 SN 2102222
[GIF-EZ1500]

BRIEF HISTORY :

ANESTHESIA : N/A

MEDICATION : N/A

GASTRIC CONTENT : Clear

FINDINGS:

Oropharynx: Normal

Larynx: Normal

Esophagus: Normal

EG Junction: Normal

Cardia: Normal

Fundus: Normal

Body: Clear content. Diffuse
erythematous with
subhemorrhagic spots
mucosa.

Incisura: Clear content. Diffuse
erythematous with
subhemorrhagic spots
mucosa.

Antrum: Clear content. Diffuse
erythematous and edematous
mucosa

Pylorus: Normal

Duodenal Bulb: seen two clean base ulcer ,
each 2 cm and 1 cm s/p Bx at
edge

2nd part Duo.: some whitish villi compatible
with lymphangiectasis

Duodenum: Normal

Ampulla: Normal

POST-DIAGNOSTIC

K263 Acute DU no bleed

K295 Chronic gastritis

PROCEDURE

4516 Biopsy

consult staff HP test plan waiting for pathology

RAPID UREASE TEST : Not done

COMPLICATION : No Immediate Complication



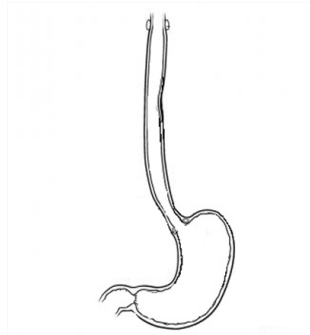

Signature _____ แพทย์นัดหมาย -

Reported by EndoINDEX