



Medica Healthcare

989/17 ถนนวชิรธร แขวงวชิรธร
เขตบึงกุ่ม กทม. 10230

HN :001-TEST

Name : นายหนึ่ง ส่องกล้อง

Age : 01-01-1973 (52 ปี)

Operation Date : 20-02-2568 09:00:15

Treatment Coverage :

AN :

Gender: Male

Location :

Equipment : PCF-HQ190L

หน่วยส่องกล้องทางเดินอาหาร

(Digestive Endoscopy Department)

Digestive Endoscopy Report (Colonoscopy)

ENDOSCOPIST

แพทย์นัดหมาย -

ASSISTANTS

N/A

ATTENDENT

PATIENT IN: 08:46:09

OPERATION TIME : 09:00:15 - 09:40:42 (40
Minutes)

WITHDRAWAL TIME : -

PLACE : Scope 1

ENDOSCOPE USED : PCF-HQ190L-GI18 SN
2103592 [PCF-HQ190L]

BRIEF HISTORY :

INDICATION : Constipation

ANESTHESIA : N/A

MEDICATION : N/A

BOWEL PREPARATION : None

TECHNIQUE : None

FINDINGS:

Terminal ileum: scope pass through TI 10
cm , no lesion

Cecum: Normal

Appendiceal Orifice: Normal

Ascending Colon: Normal

Hepatic flexure: Normal

Transverse Colon: Normal

Splenic flexure: Normal

Descending Colon: Normal

Sigmoid Colon: Normal

Rectum: seen hyperplastic polyp 2
mm s/p fosept Bx

Anal canal: Normal

POST-DIAGNOSTIC

K621 Rectal polyp

PROCEDURE

4525 Biopsy

4542 Polypectomy

COMPLICATION : No Immediate Complication

ESTIMATED BLOOD LOSS : N/A

BLOOD TRANSFUSION : N/A



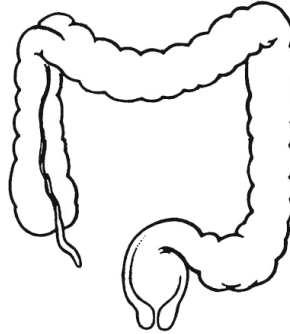

Signature _____ แพทย์นัดหมาย -

Reported by EndoINDEX