



Medica Healthcare

HN :002-TEST

AN :

989/17 ถนนวชิรธร แขวงวชิรธร  
เขตบึงกุ่ม กทม. 10230

Name : นางสอง ส่องกล้อง  
Age : 01-01-1973 ( 52 ปี )

Gender: Female

Location :

Operation Date : 20-02-2568 08:15:09

Equipment : GIF-EZ1500

หน่วยส่องกล้องทางเดินอาหาร

(Digestive Endoscopy Department)

Treatment Coverage :

Digestive Endoscopy Report (EGD)

ENDOSCOPIST

ASSISTANTS

ATTENDENT

PROF.MEDICA HCTH

N/A

PATIENT IN: 08:15:09

OPERATION TIME : 08:15:09 - 08:22:08 ( 6 Minutes )

PLACE : Scope 2

ENDOSCOPE USED : GIF-EZ1500-GI61 SN 2304593  
[GIF-EZ1500]

BRIEF HISTORY :

ANESTHESIA : Topical  
IV sedation

MEDICATION : Dormicum 2 mg.  
Pethidine 20 mg.

GASTRIC CONTENT : Clear

FINDINGS:

|                |                    |
|----------------|--------------------|
| Oropharynx:    | Unremarkable       |
| Larynx:        | Unremarkable       |
| Esophagus:     | Unremarkable       |
| EG Junction:   | Unremarkable       |
| Cardia:        | Unremarkable       |
| Fundus:        | Scar at fundus     |
| Body:          | Unremarkable       |
| Incisura:      | Unremarkable       |
| Antrum:        | Erosions at antrum |
| Pylorus:       | Unremarkable       |
| Duodenal Bulb: | Unremarkable       |
| 2nd part Duo.: | Unremarkable       |
| Duodenum:      | N/A                |
| Ampulla:       | N/A                |



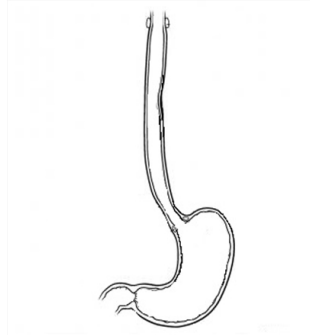

POST-DIAGNOSTIC

K295 Chronic gastritis

PROCEDURE

4516 Biopsy

RAPID UREASE TEST : Negative (-)

SPECIMEN : Stomach, random 1 Bottle

COMPLICATION : None Complication

Signature\_\_\_\_\_ PROF.MEDICA HCTH

Reported by EndoINDEX