



Medica Healthcare

989/17 ถนนพหลโยธิน แขวงพญาไท
เขตปทุมวัน กทม. 10230

HN :003-TEST

Name : นายสาม ส่องกล้อง

Age : 01-01-1973 (52 ปี)

Operation Date : 20-02-2568 10:06:03

Treatment Coverage :

AN :

Gender: Male

Location :

Equipment : PCF-HQ190L

หน่วยส่องกล้องทางเดินอาหาร

(Digestive Endoscopy Department)

Digestive Endoscopy Report (**Colonoscopy**)

ENDOSCOPIST

PROF.MEDICA HCTH

ASSISTANTS

N/A

ATTENDENT

PATIENT IN: 10:06:03

OPERATION TIME : 10:06:03 - 10:36:46 (30 Minutes)

WITHDRAWAL TIME : -

PLACE : Scope 1

ENDOSCOPE USED : PCF-HQ190L-GI20 SN 2103579 [PCF-HQ190L]

BRIEF HISTORY : CA sigmoid S/P Sigmoidectomy
Hx of Colonic polyp

INDICATION : CRC screening

ANESTHESIA : IV sedation

MEDICATION : Dormicum 3 mg.
Pethidine 30 mg.

PRE-DIAGNOSTIC :

BOWEL PREPARATION : Good

TECHNIQUE : None

FINDINGS:

Terminal ileum: Unremarkable
Cecum: sessile polyp 3 mm NICE 1
S/P cold bx

Appendiceal Orifice: Unremarkable

Ascending Colon: Unremarkable

Hepatic flexure: sessile polyp 3 mm NICE 2
S/P cold bx

Transverse Colon: Unremarkable

Splenic flexure: Unremarkable

Descending Colon: Unremarkable

Sigmoid Colon: Unremarkable

Rectum: Unremarkable

Anal canal: Unremarkable

POST-DIAGNOSTIC

K635 Colonic polyp

PROCEDURE

4525 Biopsy

SPECIMEN : polyp at cecum 1 Bottle
polyp at hepatic flexor 1 Bottle

COMPLICATION : None Complication

ESTIMATED BLOOD LOSS : N/A

BLOOD TRANSFUSION : N/A



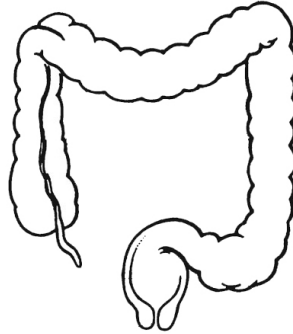

[1]



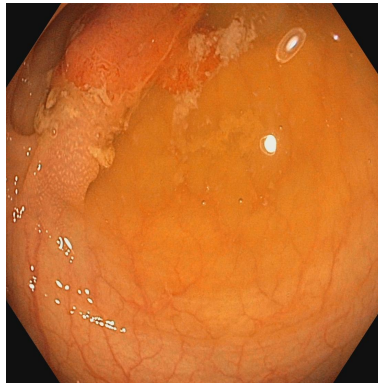

[2]



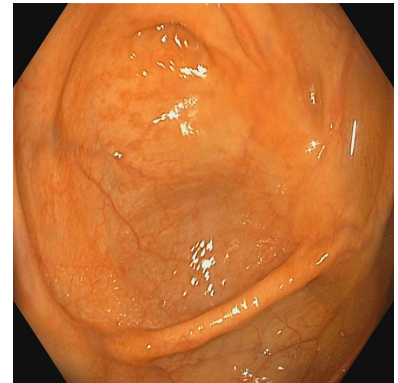

[3]



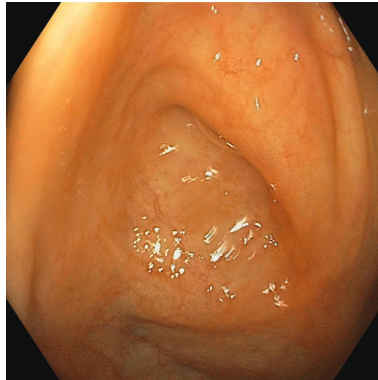

[4]



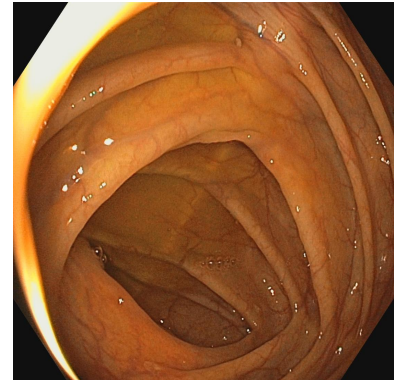

[5]



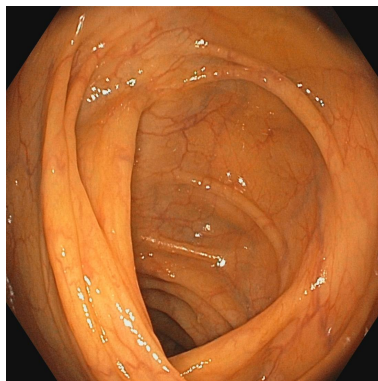

[6]



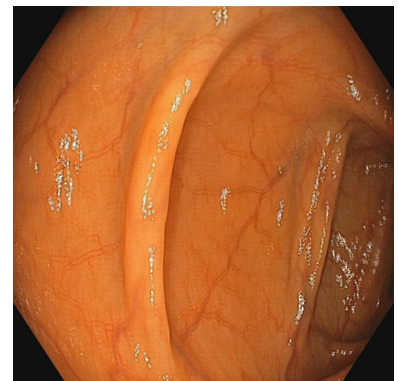

[7]

Signature _____ PROF.MEDICA HCTH

Reported by EndoINDEX



Medica Healthcare

989/17 ถนนวชิรธร แขวงวชิรธร
เขตบึงกุ่ม กทม. 10230

HN :003-TEST

Name : นายสาม ส่องกล้อง

Age : 01-01-1973 (52 ปี)

Operation Date : 20-02-2568 10:06:03

Treatment Coverage :

AN :

Gender: Male

Location :

Equipment : PCF-HQ190L

หน่วยส่องกล้องทางเดินอาหาร

(Digestive Endoscopy Department)

Digestive Endoscopy Report (Colonoscopy)



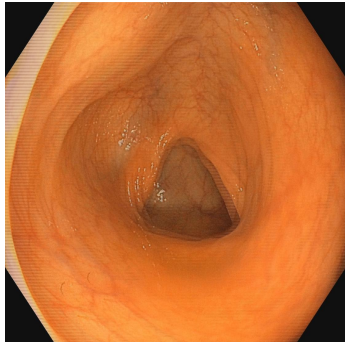

[8]



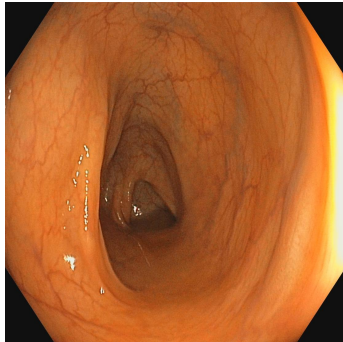

[9]



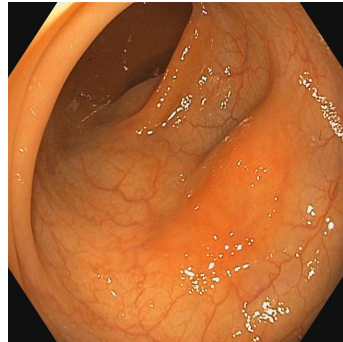

[10]



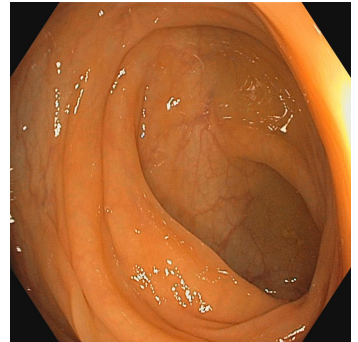

[11]



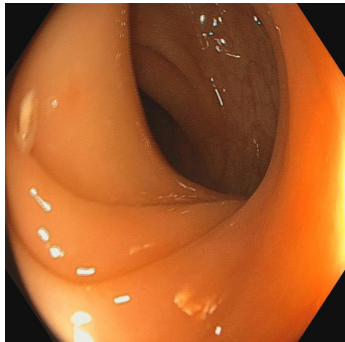

[12]



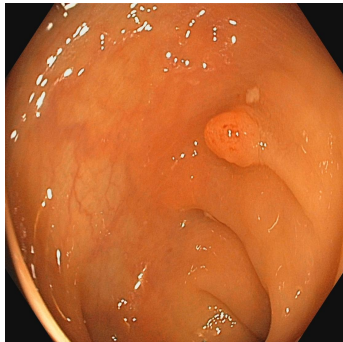

[13]



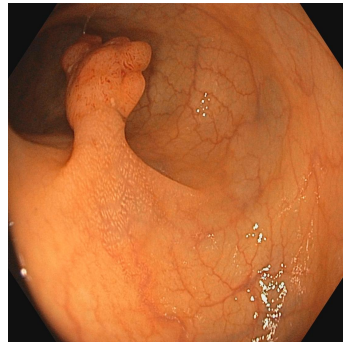

[14]



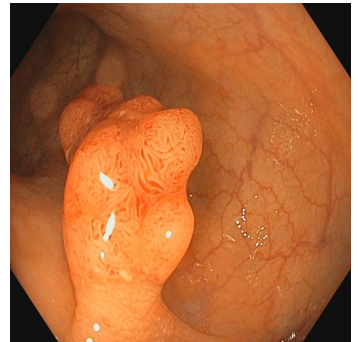

[15]



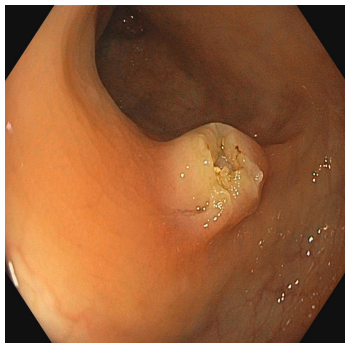

[16]



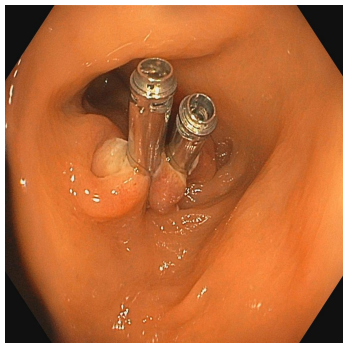

[17]



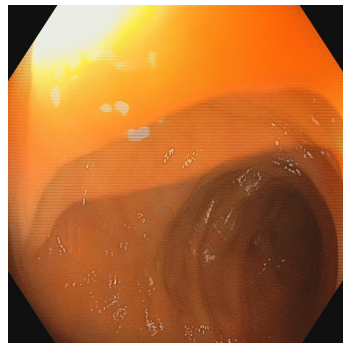

[18]

Signature_____ PROF.MEDICA HCTH

Reported by EndoINDEX