



Medica Healthcare

989/17 ถนนวชิรธร แขวงวชิรธร
เขตบึงกุ่ม กทม. 10230

HN :004-TEST

Name : นางสี ส่องกล้อง
Age : 01-01-1973 (52 ปี)

AN :

Gender: Female

Location :

Equipment : PCF-HQ190L

หน่วยส่องกล้องทางเดินอาหาร

(Digestive Endoscopy Department)

Operation Date : 20-02-2568 08:32:07

Treatment Coverage :

Digestive Endoscopy Report (Colonoscopy)

ENDOSCOPIST

PROF.MEDICA HCTH

ASSISTANTS

N/A

ATTENDENT

PATIENT IN: 08:32:07

OPERATION TIME : 08:32:07 - 08:45:21 (13
Minutes)

WITHDRAWAL TIME : -

PLACE : -

ENDOSCOPE USED : PCF-HQ190L-GI19 SN
2103073 [PCF-HQ190L]

BRIEF HISTORY :

INDICATION : CRC screening

ANESTHESIA : N/A

MEDICATION : Dormicum 3 mg.
Pethidine 30 mg.

BOWEL PREPARATION : None

TECHNIQUE : None

FINDINGS:

Terminal ileum: Unremarkable
Cecum: Unremarkable
Appendiceal Orifice: Unremarkable
Ascending Colon: Unremarkable
Hepatic flexure: A 3 mm NICE 1 polyp at
hepatic flexure
Transverse Colon: Unremarkable
Splenic flexure: Unremarkable
Descending Colon: A 3 mm NICE 1 polyp at
descending
Sigmoid Colon: N/A
Rectum: Unremarkable
Anal canal: Unremarkable

POST-DIAGNOSTIC

K635 Colonic polyp

PROCEDURE

4525 Biopsy

SPECIMEN : Polyp at hepatic flex 1 Bottle
Polyp at descending 1 Bottle

COMPLICATION : None Complication

ESTIMATED BLOOD LOSS : N/A

BLOOD TRANSFUSION : N/A



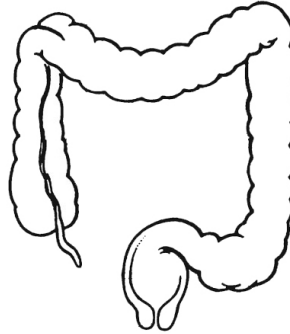

Signature _____ PROF.MEDICA HCTH

Reported by EndoINDEX