โรงพยาบาลจักราช

30 ตำบล จักราช อำเภอ จักราช นครราชสีมา 30230

HN : 0006583

Name : นายกึง ทินกระโทก

Gender : ชาย

Age : 52 ปี

Operation Date : 11-06-2568 (10:08:16)

โครงการคัดกรองมะเร็งลำไส้ (Colonoscopy Screening)

Screening Report (Colonoscopy)

ENDOSCOPIST
นพ.อรรถพร ปฏิวงศ์ไพศาล

ASSISTANTS
N/A

ATTENDENT

PATIENT IN: 10:08:16
OPERATION TIME : 10:08:16 - 10:22:31 (14 Minutes)
WITHDRAWAL TIME :
INSERTION TIME :
PLACE :
ENDOSCOPE USED : medica SN 00000 [medica]
BRIEF HISTORY : FIT+
INDICATION : Fit Positive
ANESTHESIA : IV sedation
MEDICATION : N/A
PRE-DIAGNOSTIC : FIT+
BOWEL PREPARATION : Excellent
TECHNIQUE : None
FINDINGS:

Anal canal:	Normal
Rectum:	Normal
Sigmoid Colon:	Normal
Descending Colon:	Normal
Splenic flexure:	Normal
Transverse Colon:	large pedunculated polyp at proximal transverse
Hepatic flexure:	Normal
Ascending Colon:	Normal
Appendiceal Orifice:	Normal
Cecum:	Normal
Terminal ileum:	Normal

POST-DIAGNOSTIC
K635 Colonic polyp
PROCEDURE
4523 Colonoscopy
4542 Polypectomy
SPECIMEN : polyp Bottle
COMPLICATION : No Immediate Complication
ESTIMATED BLOOD LOSS : N/A
BLOOD TRANSFUSION : N/A
PLAN : N/A

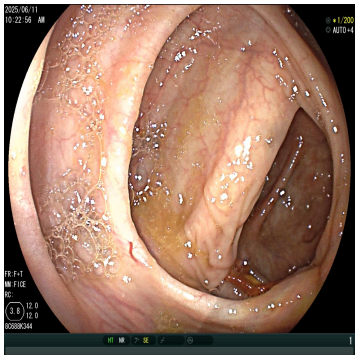
[1]Cecum

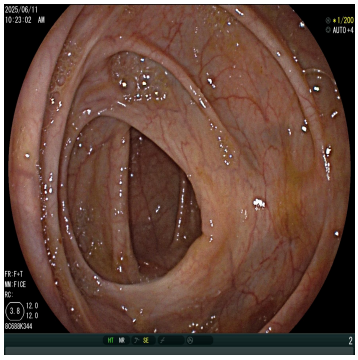
[2]Ascending Colon

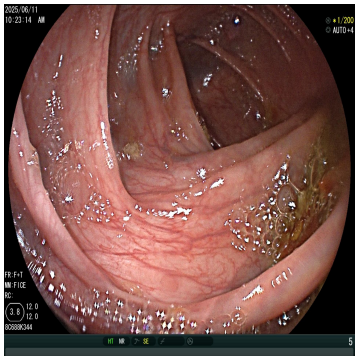
[3]Hepatic flexure

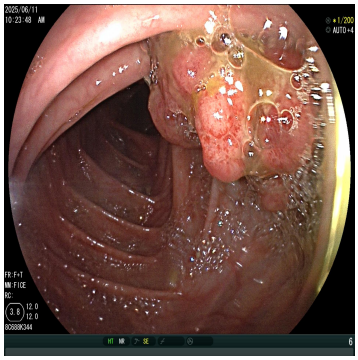
[4]Transverse Colon

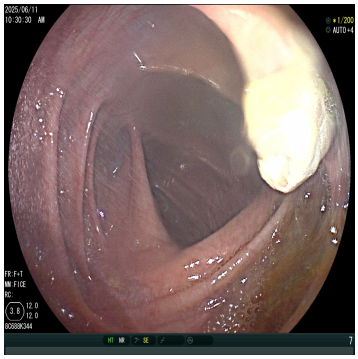
[5]polypectomy

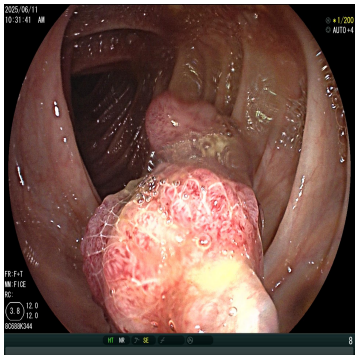
[6]Splenic flexure

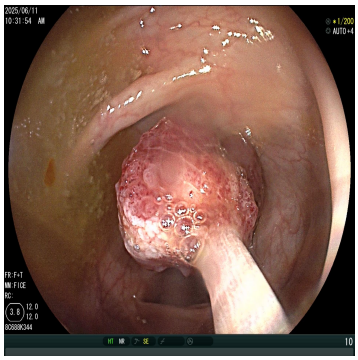
[7]Descending Colon

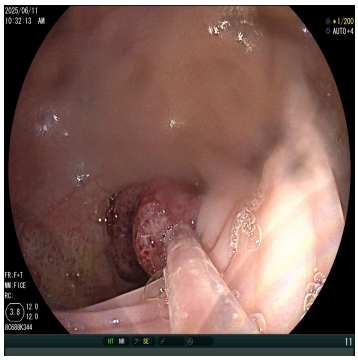
[8]Sigmoid Colon

Signature นพ.อรรถพร ปฏิวงศ์ไพศาล Reported by EndoCAPTURE

โครงการคัดกรองมะเร็งลำไส้ (Colonoscopy Screening)
Screening Report (Colonoscopy)

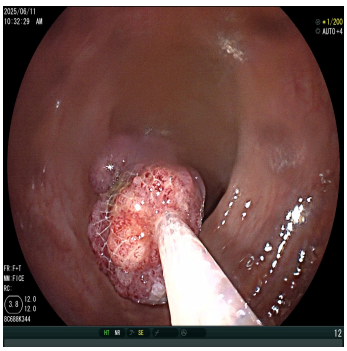

[9] Rectum