



โรงพยาบาลจักราช

30 ตำบล จักราช อำเภอ จักราช นครราชสีมา 30230

HN : 0013581

Name : นายบุญเทียน ม้วนสูงเนิน

Gender : ชาย

Age : 64 ปี

Operation Date : 12-06-2568 (11:15:52)

## โครงการคัดกรองมะเร็งลำไส้ (Colonoscopy Screening)

### Screening Report (Colonoscopy)

#### ENDOSCOPIST

พ.ญ.วิษุตา กลมอ่อน

#### ASSISTANTS

N/A

#### ATTENDENT

PATIENT IN: 11:15:52

OPERATION TIME : 11:15:52 - 11:44:31 ( 28 Minutes )

WITHDRAWAL TIME :

INSERTION TIME :

PLACE :

ENDOSCOPE USED : medica SN 00000 [medica]

BRIEF HISTORY : FIT Test positive

INDICATION : Fit Positive

ANESTHESIA : IV sedation

MEDICATION : Dormicum  
Pethidine

PRE-DIAGNOSTIC : LGIB

BOWEL PREPARATION : Excellent

TECHNIQUE : None

#### FINDINGS:

|                      |                                                                |
|----------------------|----------------------------------------------------------------|
| Anal canal:          | Normal                                                         |
| Rectum:              | Normal                                                         |
| Sigmoid Colon:       | Small sessile polyp --><br>cold snare polypectomy+<br>hemoclip |
| Descending Colon:    | Normal                                                         |
| Splenic flexure:     | Normal                                                         |
| Transverse Colon:    | Normal                                                         |
| Hepatic flexure:     | Normal                                                         |
| Ascending Colon:     | Normal                                                         |
| Appendiceal Orifice: | Normal                                                         |
| Cecum:               | Normal                                                         |
| Terminal ileum:      | Normal                                                         |

#### POST-DIAGNOSTIC

K635 Colonic polyp

#### PROCEDURE

4523 Colonoscopy

4542 Polypectomy

Hemoclip 1 pcs.

SPECIMEN : polyp at 20 cm from AV Bottle

COMPLICATION : No Immediate Complication

ESTIMATED BLOOD LOSS : N/A

BLOOD TRANSFUSION : N/A

PLAN : N/A



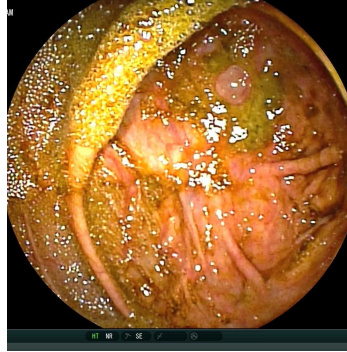

[1]Cecum



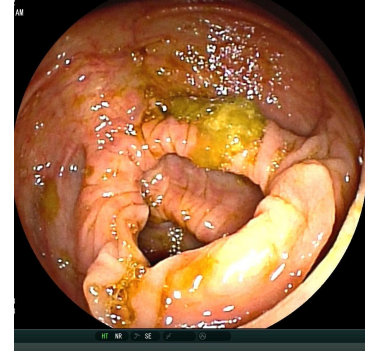

[2]Ascending Colon



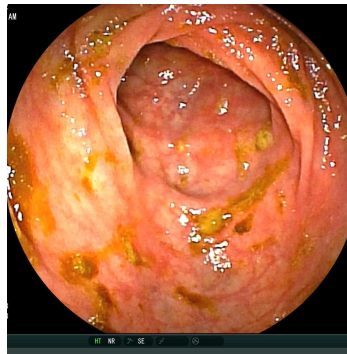

[3]Transverse Colon



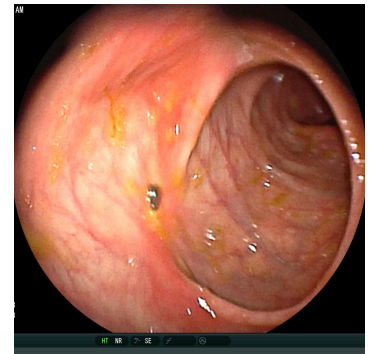

[4]Descending Colon



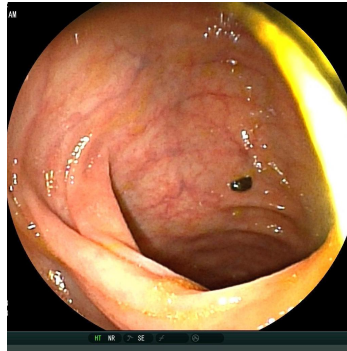

[5]Sigmoid Colon



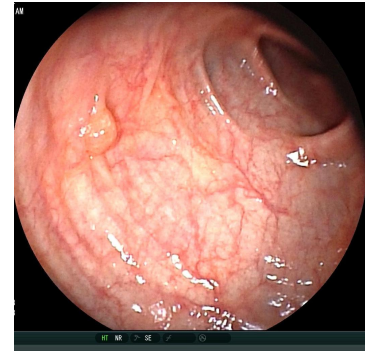

[6]Sigmoid Colon



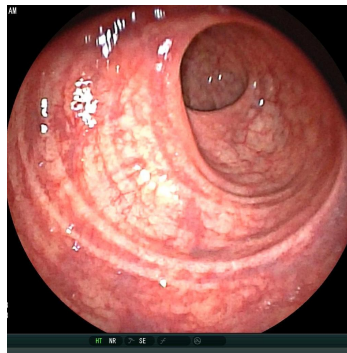

[7]Rectum



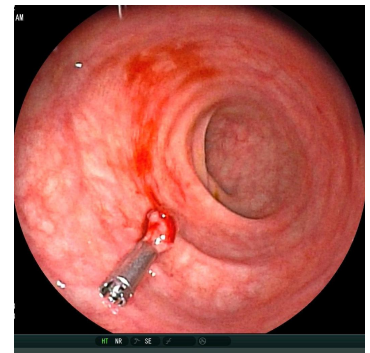

[8]Sigmoid Colon

Signature \_\_\_\_\_ พ.ญ.วิษุตา กลมอ่อน

Reported by EndoCAPTURE