



โรงพยาบาลจักราช

30 ตำบล จักราช อำเภอ จักราช นครราชสีมา 30230

HN : 0026054

Name : นายสุพรรณ ทิพจันทร์

Gender : ชาย

Age : 69 ปี

Operation Date : 12-06-2568 (09:43:17)

โครงการคัดกรองมะเร็งลำไส้ (Colonoscopy Screening)

Screening Report (Colonoscopy)

ENDOSCOPIST

พ.ญ.วิษชุดา กลมอ่อน

ASSISTANTS

N/A

ATTENDENT

PATIENT IN: 09:43:17

OPERATION TIME : 09:43:17 - 09:57:41 (14 Minutes)

WITHDRAWAL TIME :

INSERTION TIME :

PLACE :

ENDOSCOPE USED : medica SN 00000 [medica]

BRIEF HISTORY : FIT test positive

INDICATION : CRC screening

Fit Positive

ANESTHESIA : IV sedation

MEDICATION : Pethidine
Diazepam

PRE-DIAGNOSTIC : LGIB

BOWEL PREPARATION : Good

TECHNIQUE : None

FINDINGS:

Anal canal: ulcerative mass at 10-15 cm from AV --> biopsy

Rectum: Normal

Sigmoid Colon: Diverticulosis

Descending Colon: Diverticulosis

Splenic flexure: Diverticulosis

Transverse Colon: Diverticulosis

Hepatic flexure: Normal

Ascending Colon: Diverticulosis

Appendiceal Orifice: Normal

Cecum: Normal

Terminal ileum: Normal

POST-DIAGNOSTIC

C20 CA Rectum

PROCEDURE

4523 Colonoscopy

4525 Biopsy

SPECIMEN : Rectal mass Bottle

COMPLICATION : No Immediate Complication

ESTIMATED BLOOD LOSS : N/A

BLOOD TRANSFUSION : N/A

PLAN : N/A



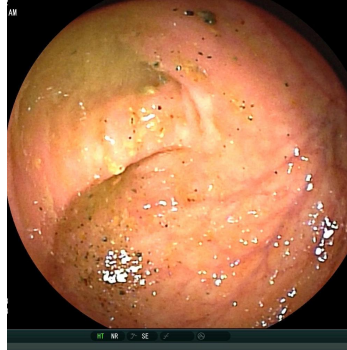

[1]Cecum



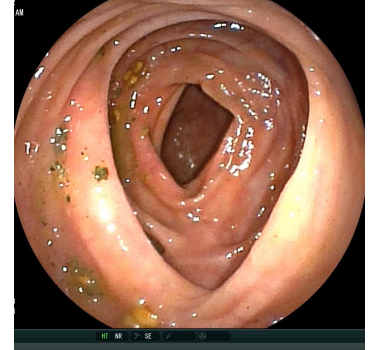

[2]Ascending Colon



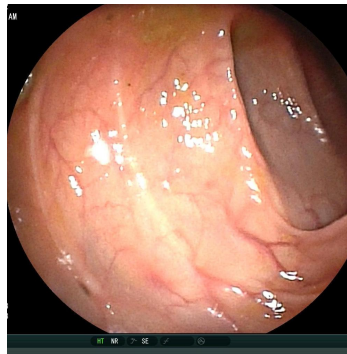

[3]Hepatic flexure



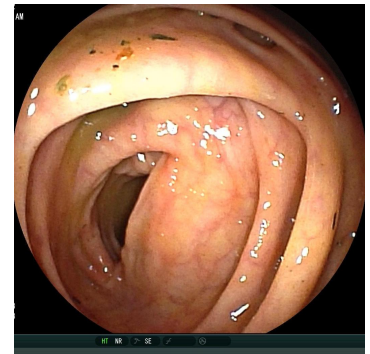

[4]Transverse Colon



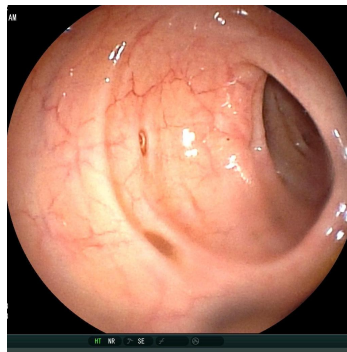

[5]Descending Colon



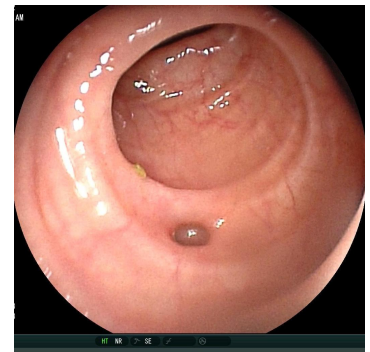

[6]Sigmoid Colon



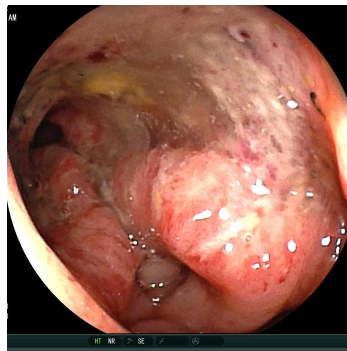

[7]Rectum



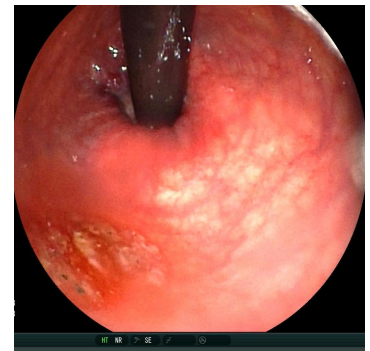

[8]Anal canal

Signature

พ.ญ.วิษชุดา กลมอ่อน

Reported by EndoCAPTURE