



โรงพยาบาลจักราช

30 ตำบล จักราช อำเภอ จักราช นครราชสีมา 30230

HN : 0082655

Name : นายดวง เลือมาพะเนา

Gender : ชาย

Age : 61 ปี

Operation Date : 11-06-2568 (09:53:32)

โครงการคัดกรองมะเร็งลำไส้ (Colonoscopy Screening)

Screening Report (Colonoscopy)

ENDOSCOPIST

รศต คงเมือง

ASSISTANTS

N/A

ATTENDENT

รศต คงเมือง

PATIENT IN: 09:53:32

OPERATION TIME : 09:53:32 - 10:02:56 (9 Minutes)

WITHDRAWAL TIME :

INSERTION TIME :

PLACE : Station 1

ENDOSCOPE USED : medica SN 00000 [medica]

BRIEF HISTORY : Screen colonoscopy

INDICATION :

ANESTHESIA : N/A

MEDICATION : N/A

PRE-DIAGNOSTIC :

BOWEL PREPARATION : Good

TECHNIQUE : None

FINDINGS:

Anal canal: Normal

Rectum: Normal

Sigmoid Colon: Normal

Descending Colon: Normal

Splenic flexure: Normal

Transverse Colon: Normal

Hepatic flexure: Normal

Ascending Colon: Normal

Appendiceal Orifice: Normal

Cecum: Colonic polyp 2mm at cecum

Terminal ileum: N/A

POST-DIAGNOSTIC

K635 Colonic polyp

PROCEDURE

4523 Colonoscopy

Polypectomy (Cold snare)

COMPLICATION : None Complication

ESTIMATED BLOOD LOSS : N/A

BLOOD TRANSFUSION : N/A

PLAN : N/A



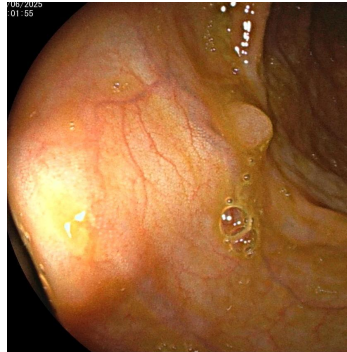

[1]



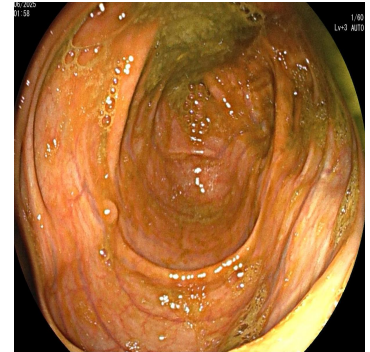

[2]



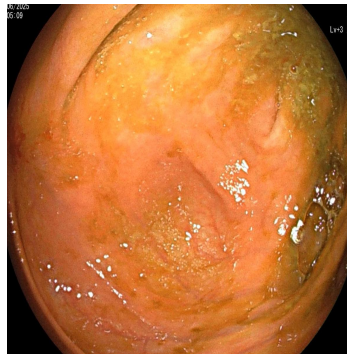

[3]



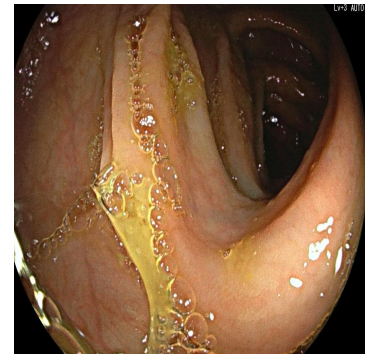

[4]



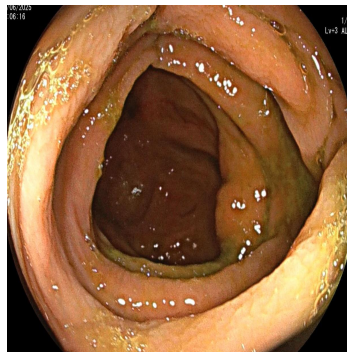

[5]



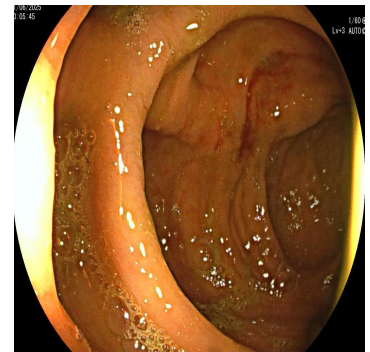

[6]



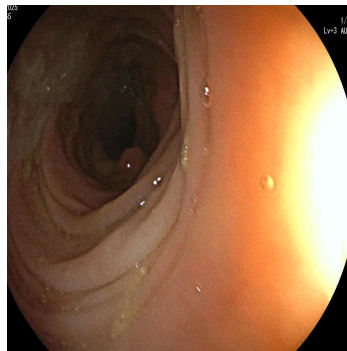

[7]



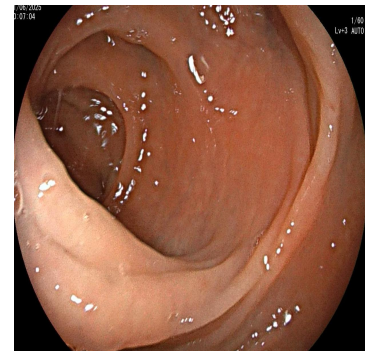

[8]

Signature _____ รศต คงเมือง

Reported by EndoCAPTURE