



โรงพยาบาลจักราช

30 ตำบล จักราช อำเภอ จักราช นครราชสีมา 30230

HN : 0084332

Name : นางบรรจง กลิ่นทองกลาง

Gender : หญิง

Age : 54 ปี

Operation Date : 12-06-2568 (10:58:09)

## โครงการคัดกรองมะเร็งลำไส้ (Colonoscopy Screening)

### Screening Report (Colonoscopy)

#### ENDOSCOPIST

พ.ญ.วิษุตา กลมอ่อน

#### ASSISTANTS

N/A

#### ATTENDENT

PATIENT IN: 10:58:09

OPERATION TIME : 10:58:09 - 11:13:31 ( 15 Minutes )

WITHDRAWAL TIME :

INSERTION TIME :

PLACE :

ENDOSCOPE USED : medica SN 00000 [medica]

BRIEF HISTORY : FIT test positive

INDICATION : Fit Positive

ANESTHESIA : IV sedation

MEDICATION : Diazepam

Pethidine

Dormicum

PRE-DIAGNOSTIC : LGIB

BOWEL PREPARATION : Excellent

TECHNIQUE : None

#### FINDINGS:

|                      |                     |
|----------------------|---------------------|
| Anal canal:          | External hemorrhoid |
| Rectum:              | Normal              |
| Sigmoid Colon:       | Normal              |
| Descending Colon:    | Normal              |
| Splenic flexure:     | Normal              |
| Transverse Colon:    | Normal              |
| Hepatic flexure:     | Normal              |
| Ascending Colon:     | Normal              |
| Appendiceal Orifice: | Normal              |
| Cecum:               | Normal              |
| Terminal ileum:      | Normal              |

#### POST-DIAGNOSTIC

I841 External hemorrhoids without complication

#### PROCEDURE

4523 Colonoscopy

COMPLICATION : No Immediate Complication

ESTIMATED BLOOD LOSS : N/A

BLOOD TRANSFUSION : N/A

PLAN : N/A



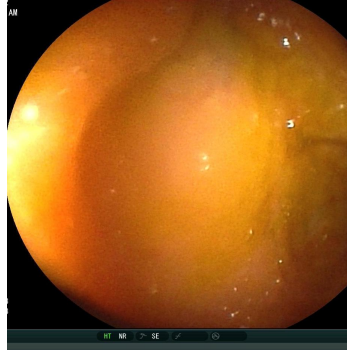

[1]Terminal ileum



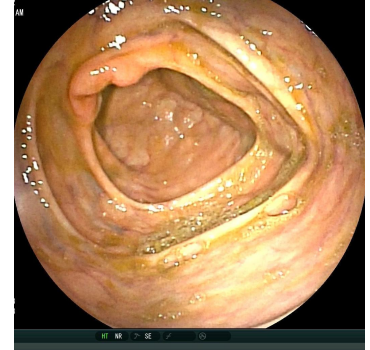

[2]Cecum



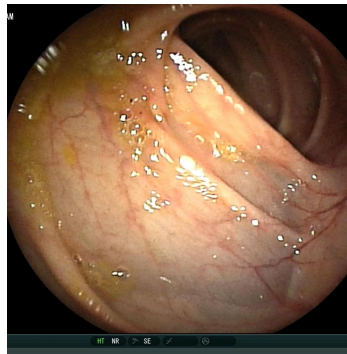

[3]Hepatic flexure



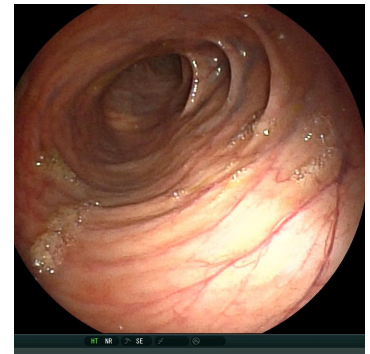

[4]Transverse Colon



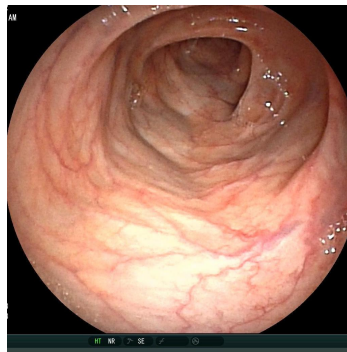

[5]Descending Colon



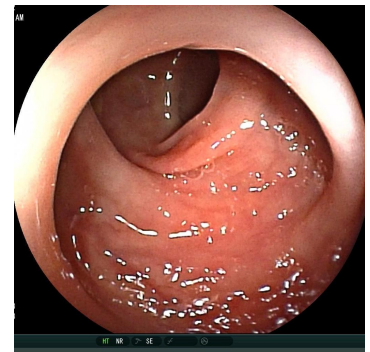

[6]Sigmoid Colon



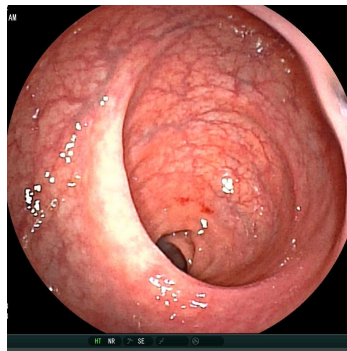

[7]Rectum



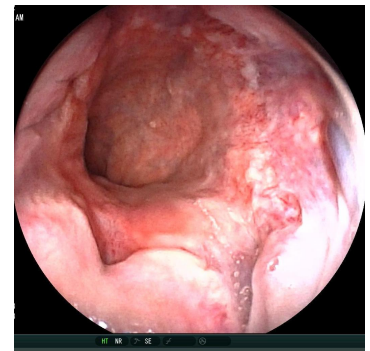

[8]Anal canal

Signature \_\_\_\_\_ พ.ญ.วิษุตา กลมอ่อน

Reported by EndoCAPTURE