



โรงพยาบาลจักราช

30 ตำบล จักราช อำเภอ จักราช นครราชสีมา 30230

HN : 0084332

Name : นางบรรจง กลิ่นทองกลาง

Gender : หญิง

Age : 54 ปี

Operation Date : 12-06-2568 (10:58:09)

โครงการคัดกรองมะเร็งลำไส้ (Colonoscopy Screening)

Screening Report (Colonoscopy)

ENDOSCOPIST

พ.ญ.วิษชุดา กลมอ่อน

ASSISTANTS

N/A

ATTENDENT

PATIENT IN: 10:58:09

OPERATION TIME : 10:58:09 - 11:13:31 (15 Minutes)

WITHDRAWAL TIME :

INSERTION TIME :

PLACE :

ENDOSCOPE USED : medica SN 00000 [medica]

BRIEF HISTORY : FIT test positive

INDICATION : Fit Positive

ANESTHESIA : IV sedation

MEDICATION : Diazepam

Pethidine
Dormicum

PRE-DIAGNOSTIC : LGIB

BOWEL PREPARATION : Excellent

TECHNIQUE : None

FINDINGS:

Anal canal:	External hemorrhoid
Rectum:	Normal
Sigmoid Colon:	Normal
Descending Colon:	Normal
Splenic flexure:	Normal
Transverse Colon:	Normal
Hepatic flexure:	Normal
Ascending Colon:	Normal
Appendiceal Orifice:	Normal
Cecum:	Normal
Terminal ileum:	Normal

POST-DIAGNOSTIC

I841 External hemorrhoids without complication

PROCEDURE

4523 Colonoscopy

COMPLICATION : No Immediate Complication

ESTIMATED BLOOD LOSS : N/A

BLOOD TRANSFUSION : N/A

PLAN : N/A



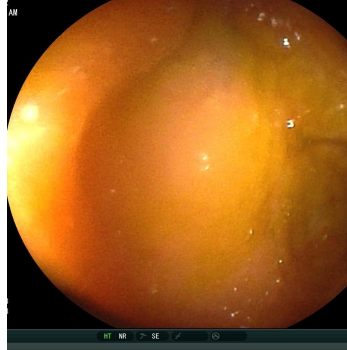

[1]Terminal ileum



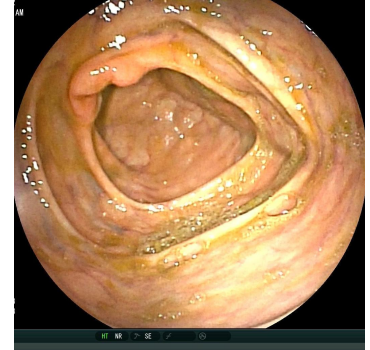

[2]Cecum



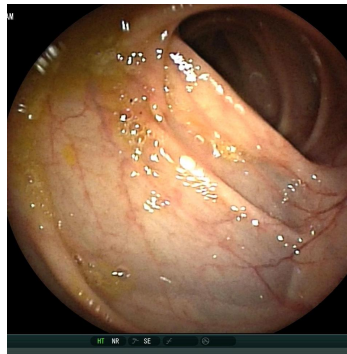

[3]Hepatic flexure



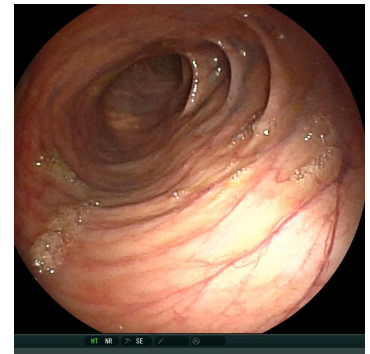

[4]Transverse Colon



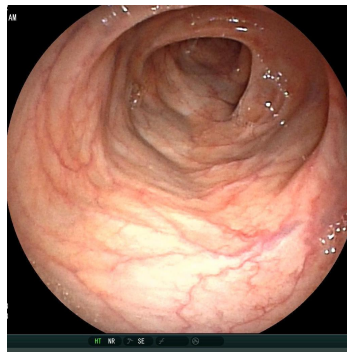

[5]Descending Colon



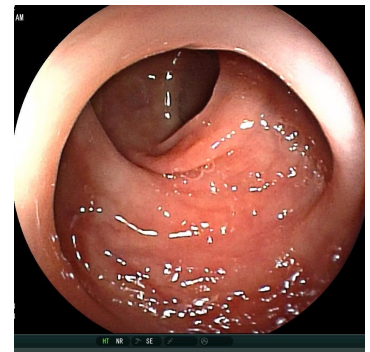

[6]Sigmoid Colon



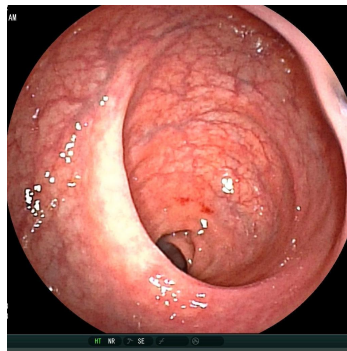

[7]Rectum



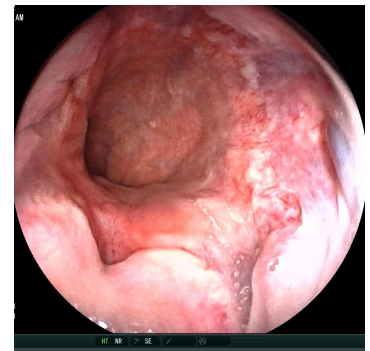

[8]Anal canal

Signature

พ.ญ.วิษชุดา กลมอ่อน

Reported by EndoCAPTURE