



โรงพยาบาลจักราช

30 ตำบล จักราช อำเภอ จักราช นครราชสีมา 30230

HN : 0114336

Name : น.ส.ลิลล เกื่อนกลาง

Gender : หญิง

Age : 68 ปี

Operation Date : 11-06-2568 (11:26:51)

โครงการคัดกรองมะเร็งลำไส้ (Colonoscopy Screening) Screening Report (Colonoscopy)

ENDOSCOPIST

นพ.อรรถพร ปฏิจวงศไพศาล

ASSISTANTS

N/A

ATTENDENT

PATIENT IN: 11:26:51

OPERATION TIME : 11:26:51 - 11:33:22 (6 Minutes)

WITHDRAWAL TIME :

INSERTION TIME :

PLACE :

ENDOSCOPE USED : medica SN 00000 [medica]

BRIEF HISTORY : FIT+

INDICATION : Fit Positive

ANESTHESIA : IV sedation

MEDICATION : N/A

PRE-DIAGNOSTIC : FIT+

BOWEL PREPARATION : Fair

TECHNIQUE : None

FINDINGS:

Anal canal:

normal

Rectum:

normal

Sigmoid Colon:

circumferential mass at
rectosigmoid (20cm) ,
caused luminal stenosis

Descending Colon:

N/A

Splenic flexure:

N/A

Transverse Colon:

N/A

Hepatic flexure:

N/A

Ascending Colon:

N/A

Appendiceal Orifice:

N/A

Cecum:

N/A

Terminal ileum:

N/A

POST-DIAGNOSTIC

C189 CA colon

PROCEDURE

4523 Colonoscopy

4525 Biopsy

SPECIMEN : mass at rectosigmoid Bottle

COMPLICATION : No Immediate Complication

ESTIMATED BLOOD LOSS : N/A

BLOOD TRANSFUSION : N/A

PLAN : N/A



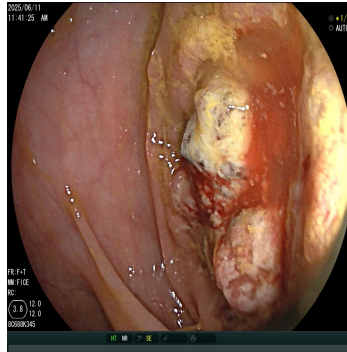

[1]Sigmoid Colon



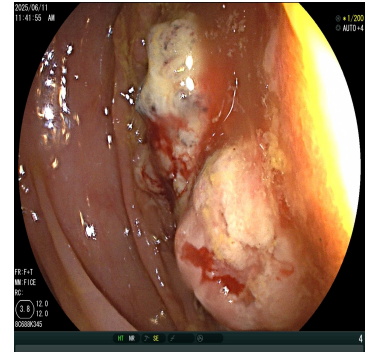

[2]Sigmoid Colon



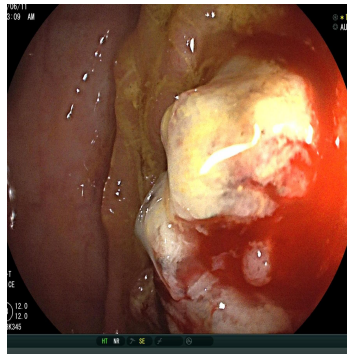

[3]Sigmoid Colon



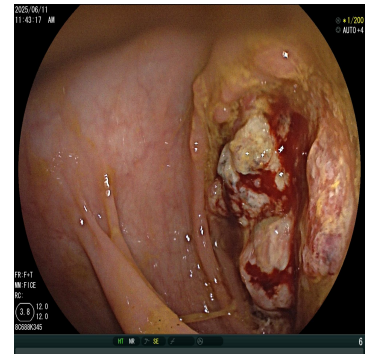

[4]Sigmoid Colon

Signature

นพ.อรรถพร ปฏิจวงศไพศาล

Reported by EndoCAPTURE