



โรงพยาบาลจักราช

30 ตำบล จักราช อำเภอ จักราช นครราชสีมา 30230

HN : 0123492

Name : น.ส.จรรยา อรรถพัฒน์

Gender : หญิง

Age : 69 ปี

Operation Date : 12-06-2568 (09:21:00)

โครงการคัดกรองมะเร็งลำไส้ (Colonoscopy Screening)

Screening Report (Colonoscopy)

ENDOSCOPIST

พ.ญ.วิษชุดา กลมอ่อน

ASSISTANTS

N/A

ATTENDENT

PATIENT IN: 09:21:00

OPERATION TIME : 09:21:00 - 09:39:01 (18 Minutes)

WITHDRAWAL TIME :

INSERTION TIME :

PLACE :

ENDOSCOPE USED : medica SN 00000 [medica]

BRIEF HISTORY : FIT test positive

INDICATION : CRC screening

Fit Positive

ANESTHESIA : IV sedation

MEDICATION : Pethidine
Diazepam

PRE-DIAGNOSTIC : LGIB

BOWEL PREPARATION : None

TECHNIQUE : None

FINDINGS:

Anal canal:

External hemorrhoid

Rectum:

Hyperplastic polyp x1

Sigmoid Colon:

Diverticulosis

Descending Colon:

Diverticulosis

Splenic flexure:

Diverticulosis

Transverse Colon:

Diverticulosis

Hepatic flexure:

Diverticulosis

Ascending Colon:

Diverticulosis

Appendiceal Orifice:

Normal

Cecum:

Normal

Terminal ileum:

Normal

POST-DIAGNOSTIC

Diverticulosis

I841 External hemorrhoids without complication

PROCEDURE

4523 Colonoscopy

COMPLICATION : No Immediate Complication

ESTIMATED BLOOD LOSS : N/A

BLOOD TRANSFUSION : N/A

PLAN : N/A



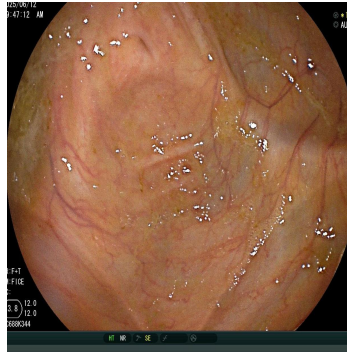

[1]Cecum



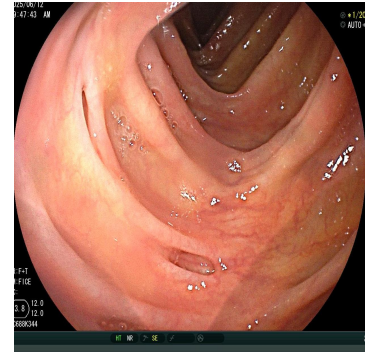

[2]Ascending Colon



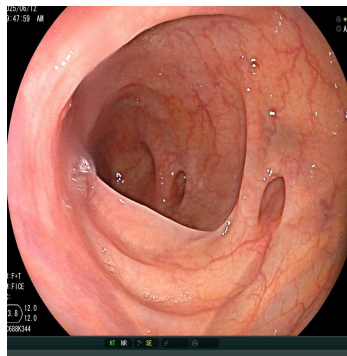

[3]Transverse Colon



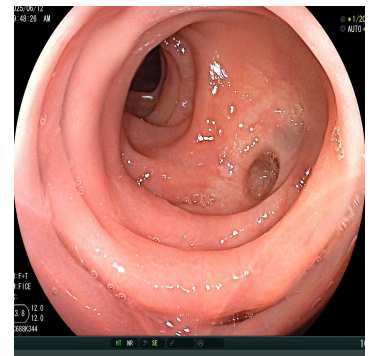

[4]Descending Colon



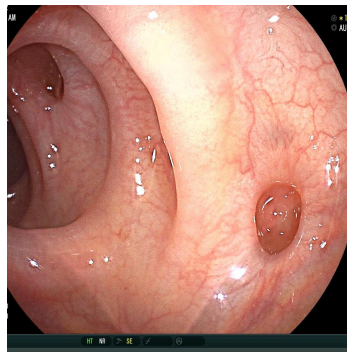

[5]Sigmoid Colon



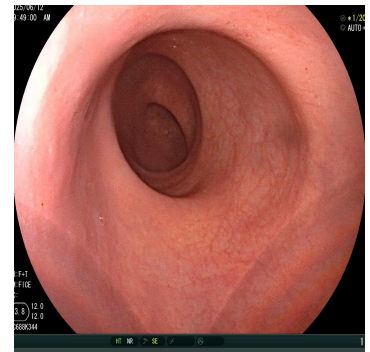

[6]Rectum



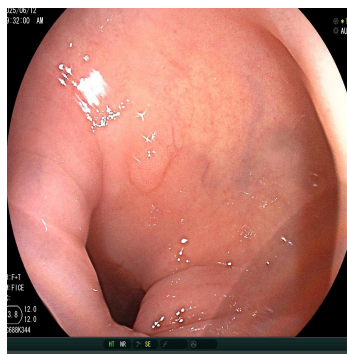

[7]Rectum



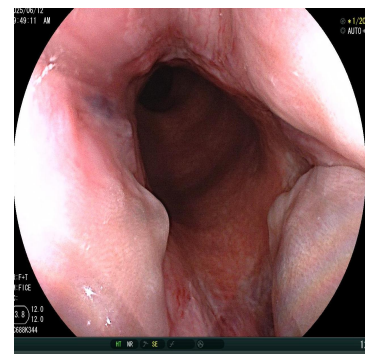

[8]Anal canal

Signature _____ พ.ญ.วิษชุดา กลมอ่อน

Reported by EndoCAPTURE