



โรงพยาบาลจักราช

30 ตำบล จักราช อำเภอ จักราช นครราชสีมา 30230

HN : 0125537

Name : นางกัญญ์ณิการ์ หล้านามน

Gender : หญิง

Age : 51 ปี

Operation Date : 12-06-2568 (12:00:24)

## โครงการคัดกรองมะเร็งลำไส้ (Colonoscopy Screening)

### Screening Report (Colonoscopy)

#### ENDOSCOPIST

พ.ญ.วิษชุดา กลมอ่อน

#### ASSISTANTS

N/A

#### ATTENDENT

PATIENT IN: 12:00:24

OPERATION TIME : 12:00:24 - 12:11:02 ( 10 Minutes )

WITHDRAWAL TIME :

INSERTION TIME :

PLACE :

ENDOSCOPE USED : medica SN 00000 [medica]

BRIEF HISTORY : FIT test positive

INDICATION : Fit Positive

ANESTHESIA : IV sedation

MEDICATION : Dormicum  
Pethidine

PRE-DIAGNOSTIC : LGIB

BOWEL PREPARATION : Excellent

TECHNIQUE : None

#### FINDINGS:

Anal canal: Normal

Rectum: Normal

Sigmoid Colon: Normal

Descending Colon: Normal

Splenic flexure: Normal

Transverse Colon: Small sessile polyp at 80 cm from AV --> biopsy

Hepatic flexure: Normal

Ascending Colon: Normal

Appendiceal Orifice: Normal

Cecum: Normal

Terminal ileum: Normal

#### POST-DIAGNOSTIC

K635 Colonic polyp

#### PROCEDURE

4523 Colonoscopy

4525 Biopsy

SPECIMEN : 1 polyp Bottle

COMPLICATION : No Immediate Complication

ESTIMATED BLOOD LOSS : N/A

BLOOD TRANSFUSION : N/A

PLAN : N/A



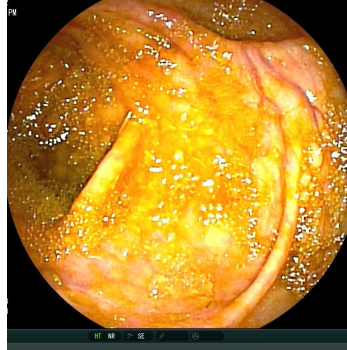

[1]Cecum



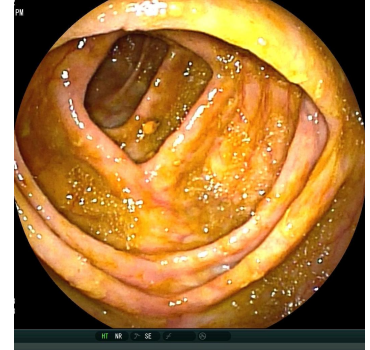

[2]Ascending Colon



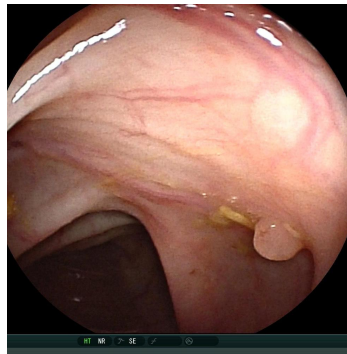

[3]Transverse Colon



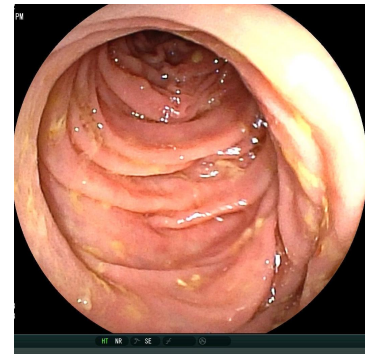

[4]Descending Colon



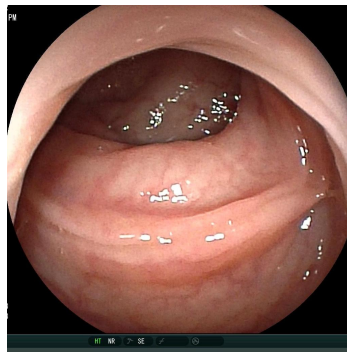

[5]Sigmoid Colon



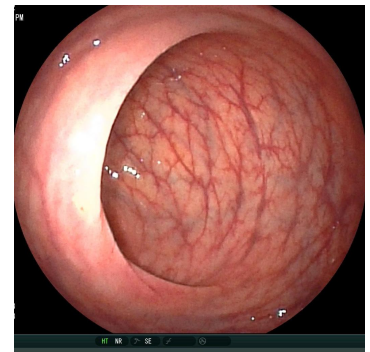

[6]Rectum



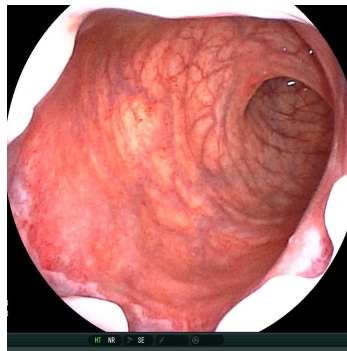

[7]Anal canal

Signature \_\_\_\_\_ พ.ญ.วิษชุดา กลมอ่อน

Reported by EndoCAPTURE